SCAPULA: vue antérieur



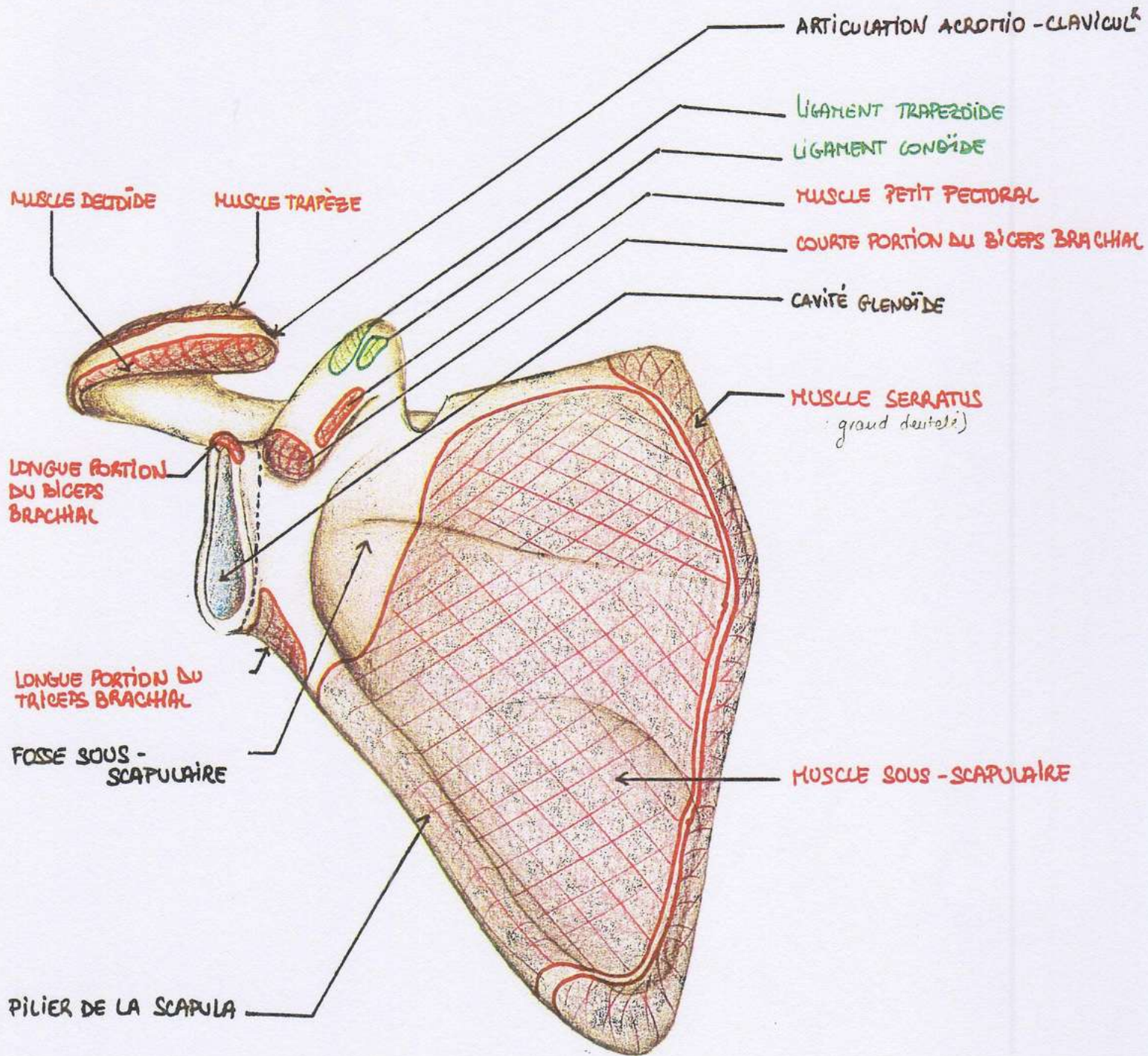

SCAPULA : vue postérieure

MUSCLE DELTOÏDE

MUSCLE TRAPÈZE.

MUSCLE ELEVATEUR DE
LA SCAPULA

FOSSÉ SUS-ÉPINEUSE

MUSCLE SUS-ÉPINEUX

MUSCLE PETIT ROMBOÏDE

ÉPINE DE LA SCAPULA

MUSCLE SOUS-ÉPINEUX

MUSCLE GRAND ROMBOÏDE

FOSSÉ SOUS-ÉPINEUSE

LONGUE PORTION
DU BICEPS

MUSCLE TRICEPS
(longue portion)

MUSCLE PETIT ROND

MUSCLE GRAND ROND

MUSCLE GRAND DORSAL



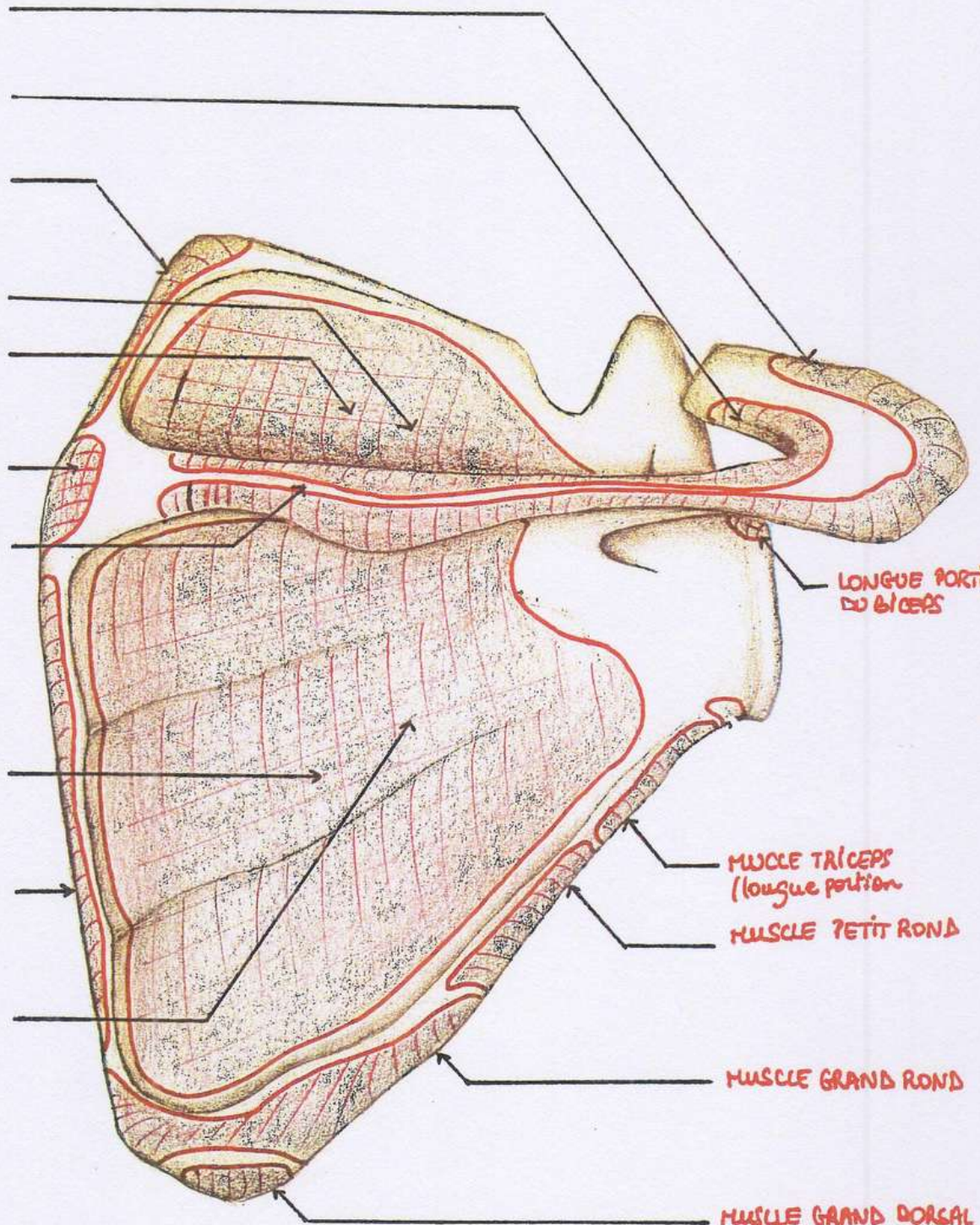

SCAPULA : vue laterale

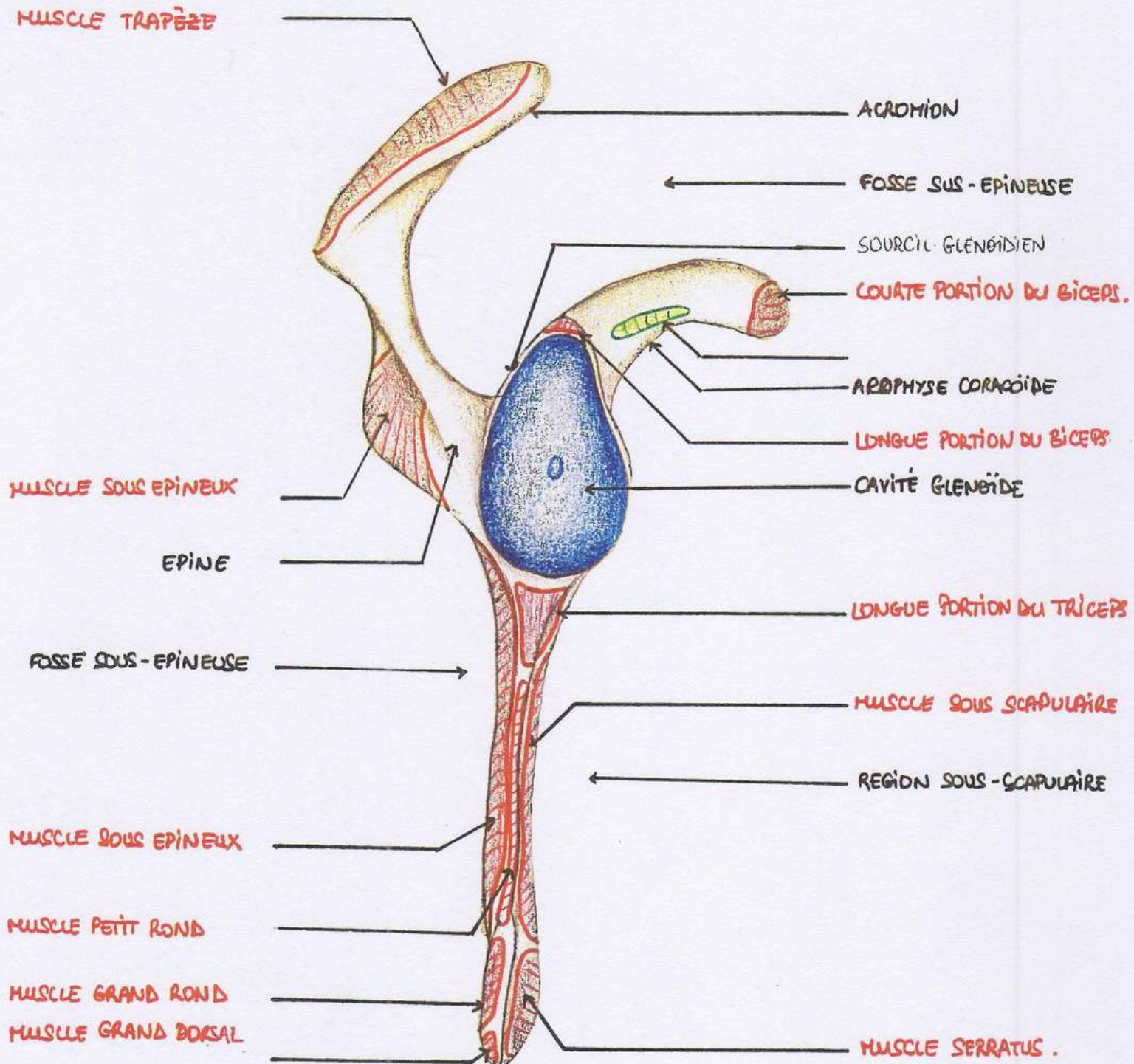

• Face inférieure

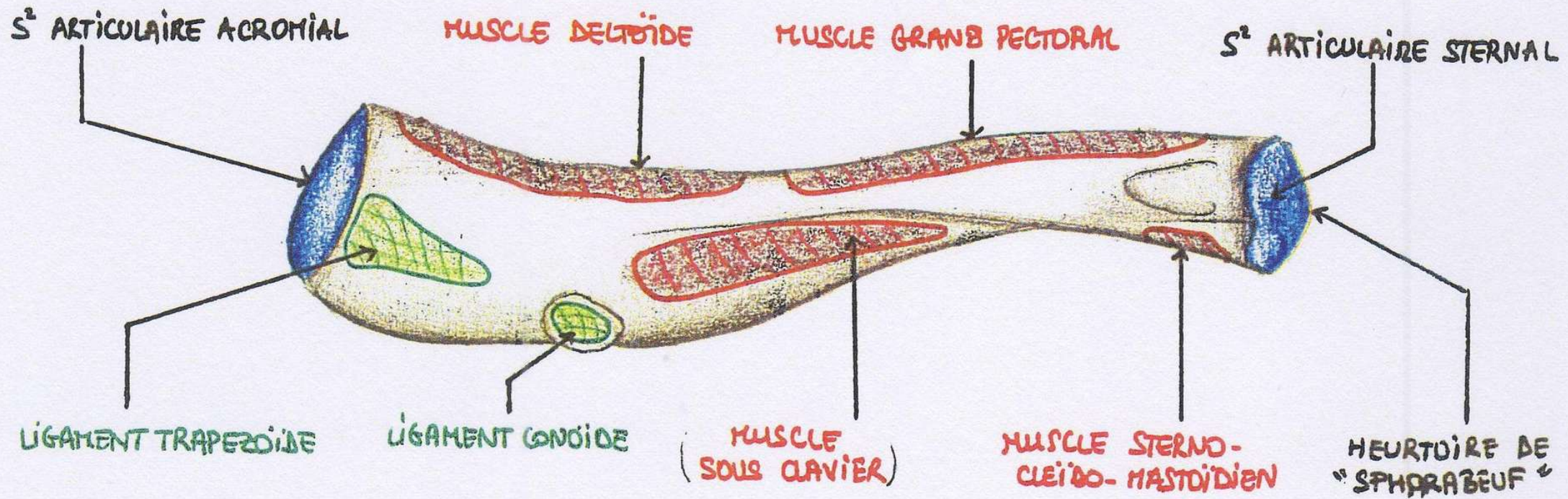

• Face Supérieure





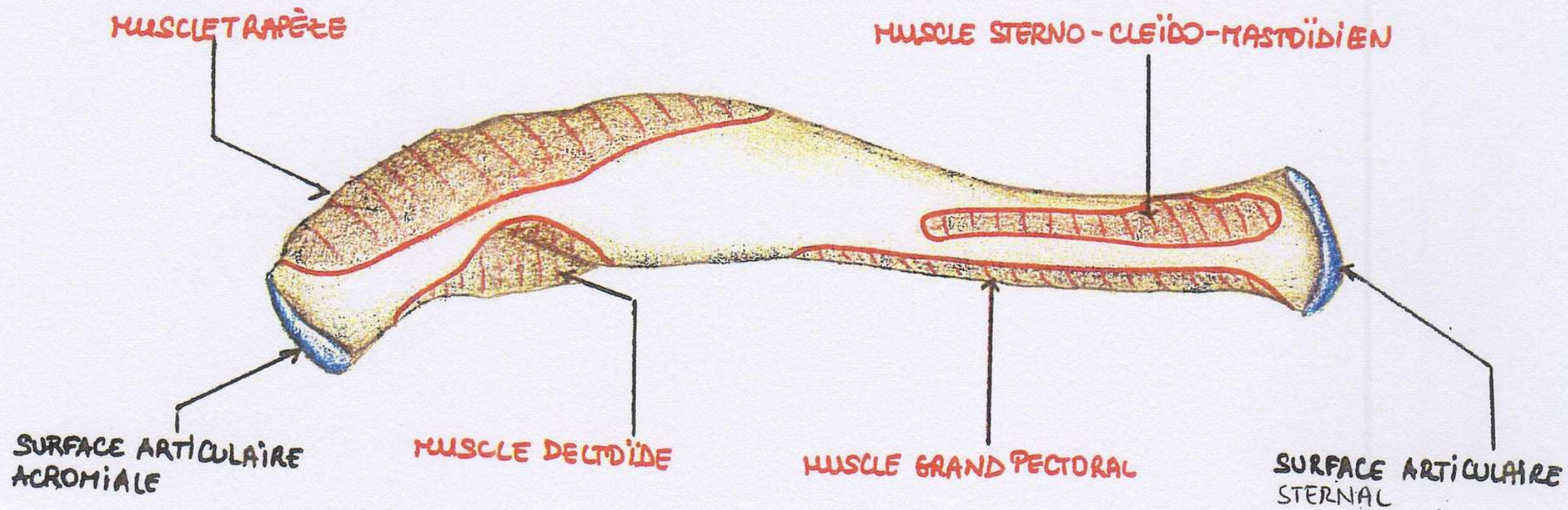

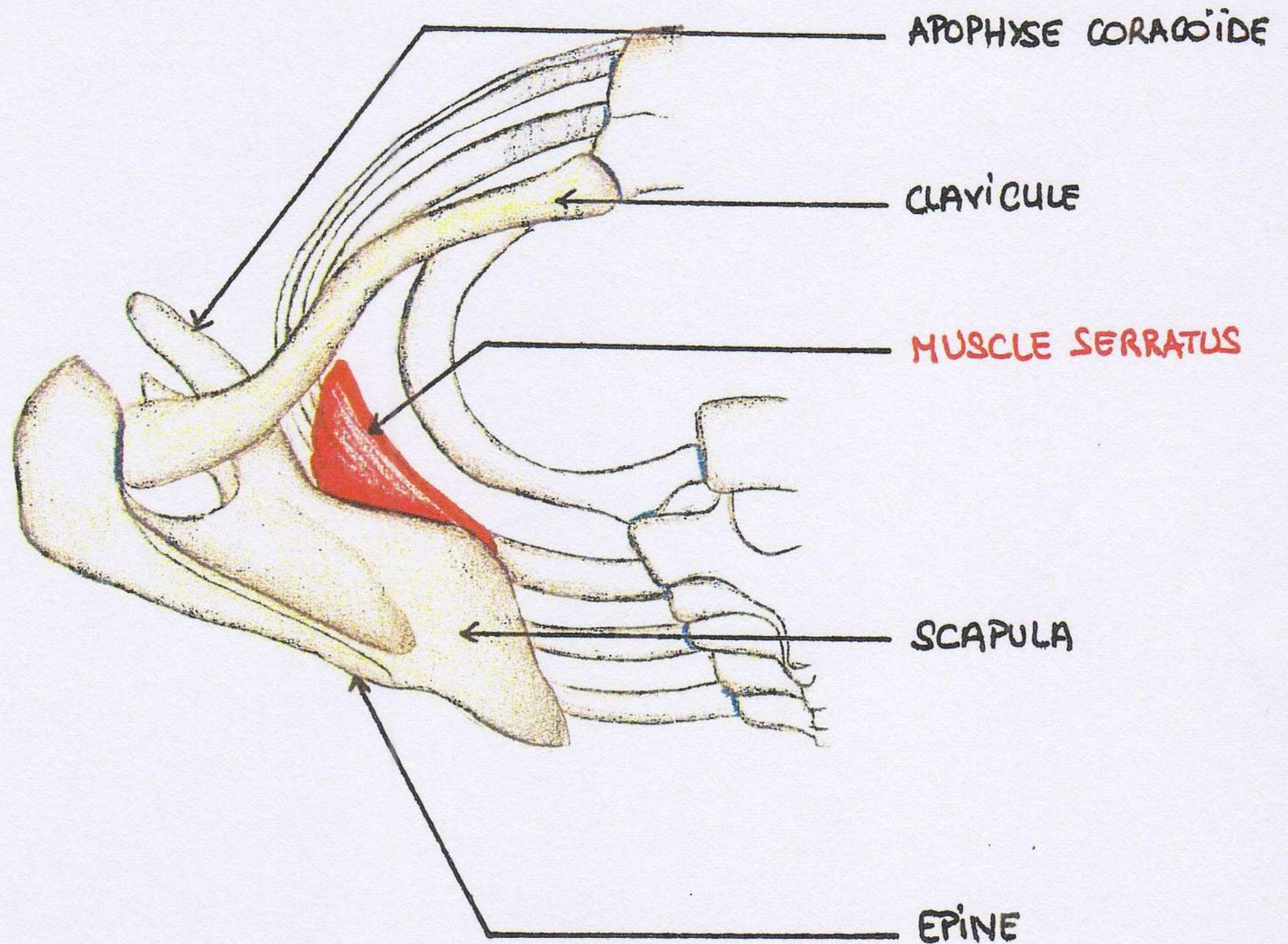

LES ARTICULATIONS DE L'ÉPAULE



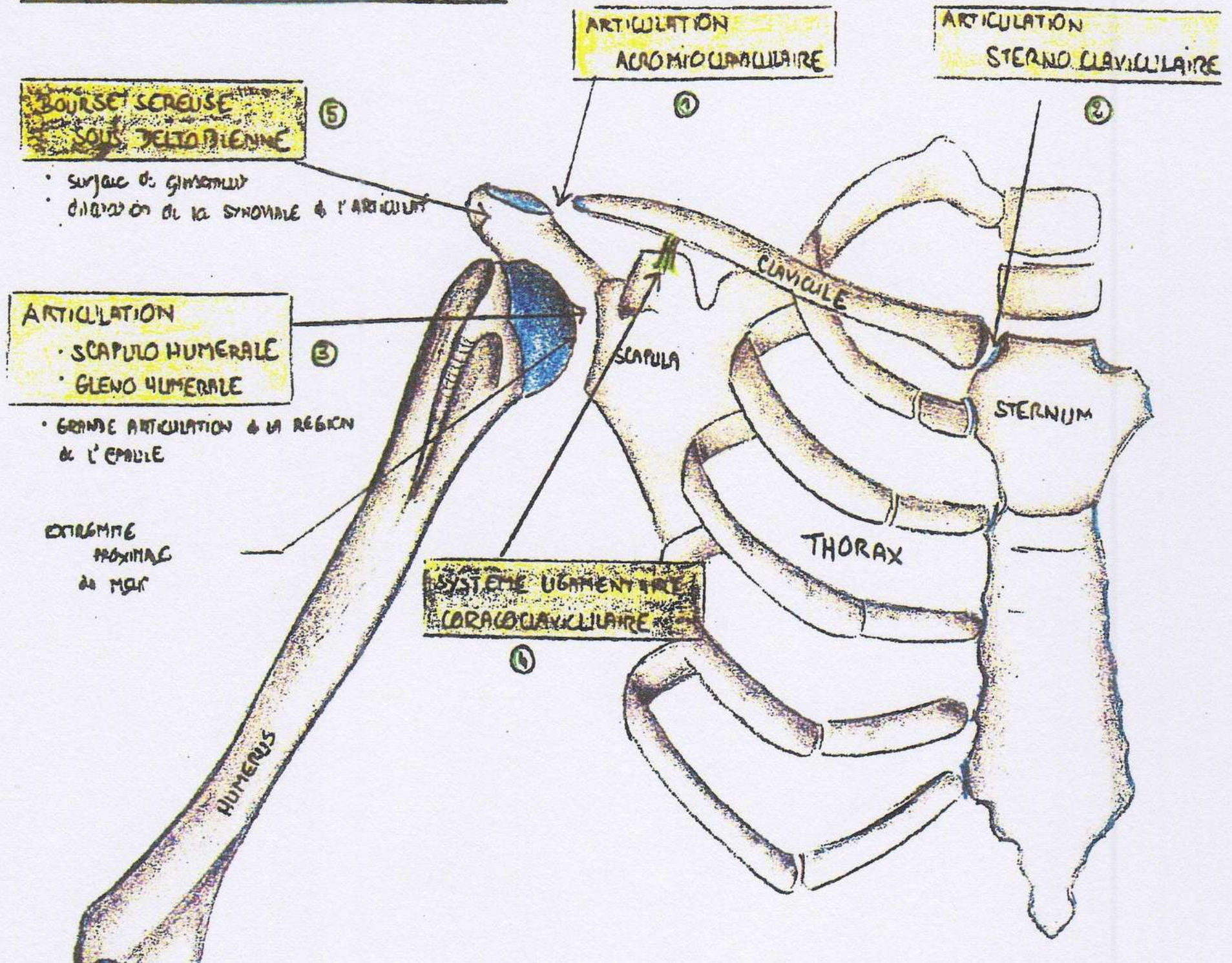

ARTICULATION
SCAPULO THORACIQUE

• FAIT INTERVENIR LE SCORATUS

⑥

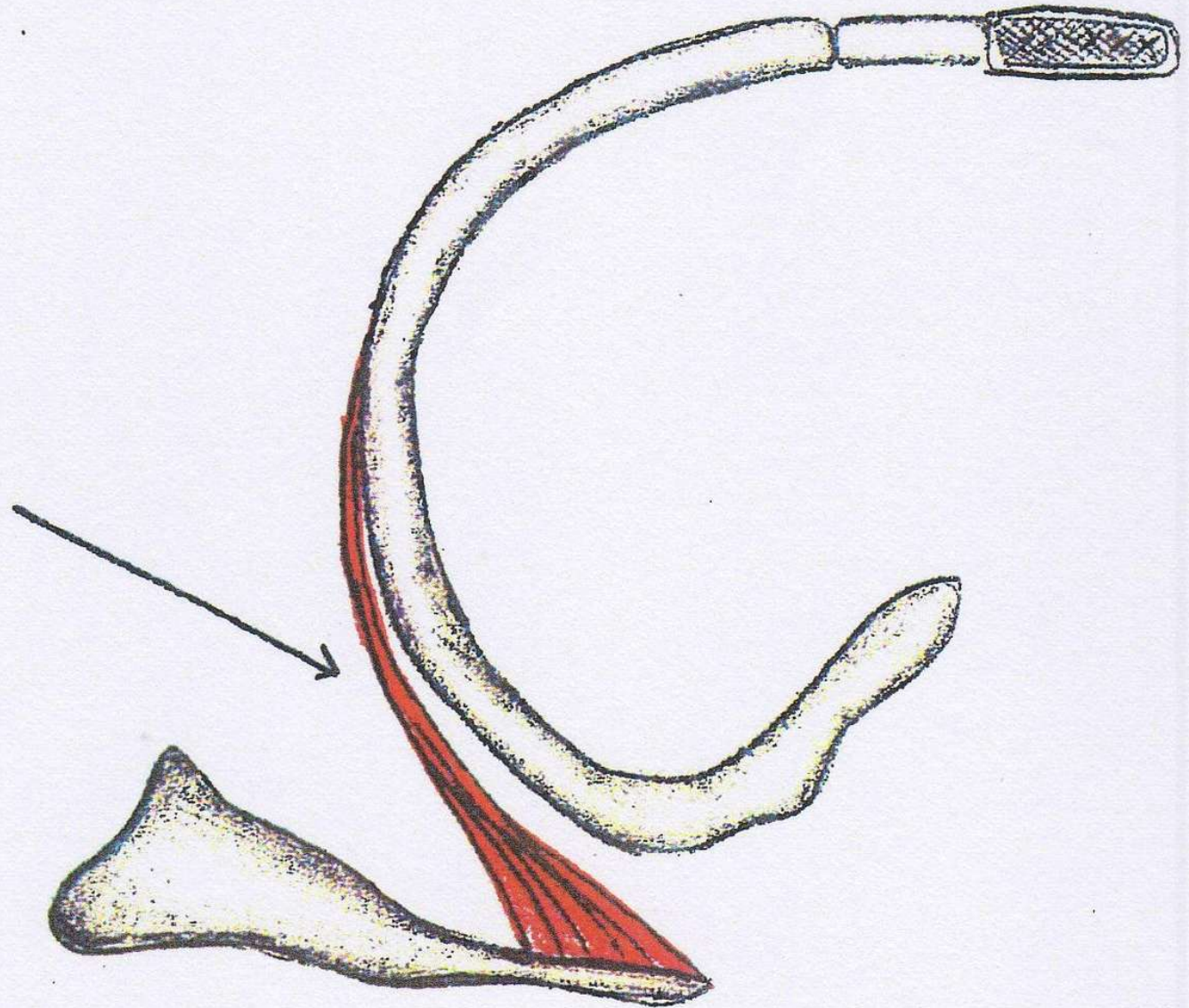

LES ARTICULATIONS DE L'ÉPAULE



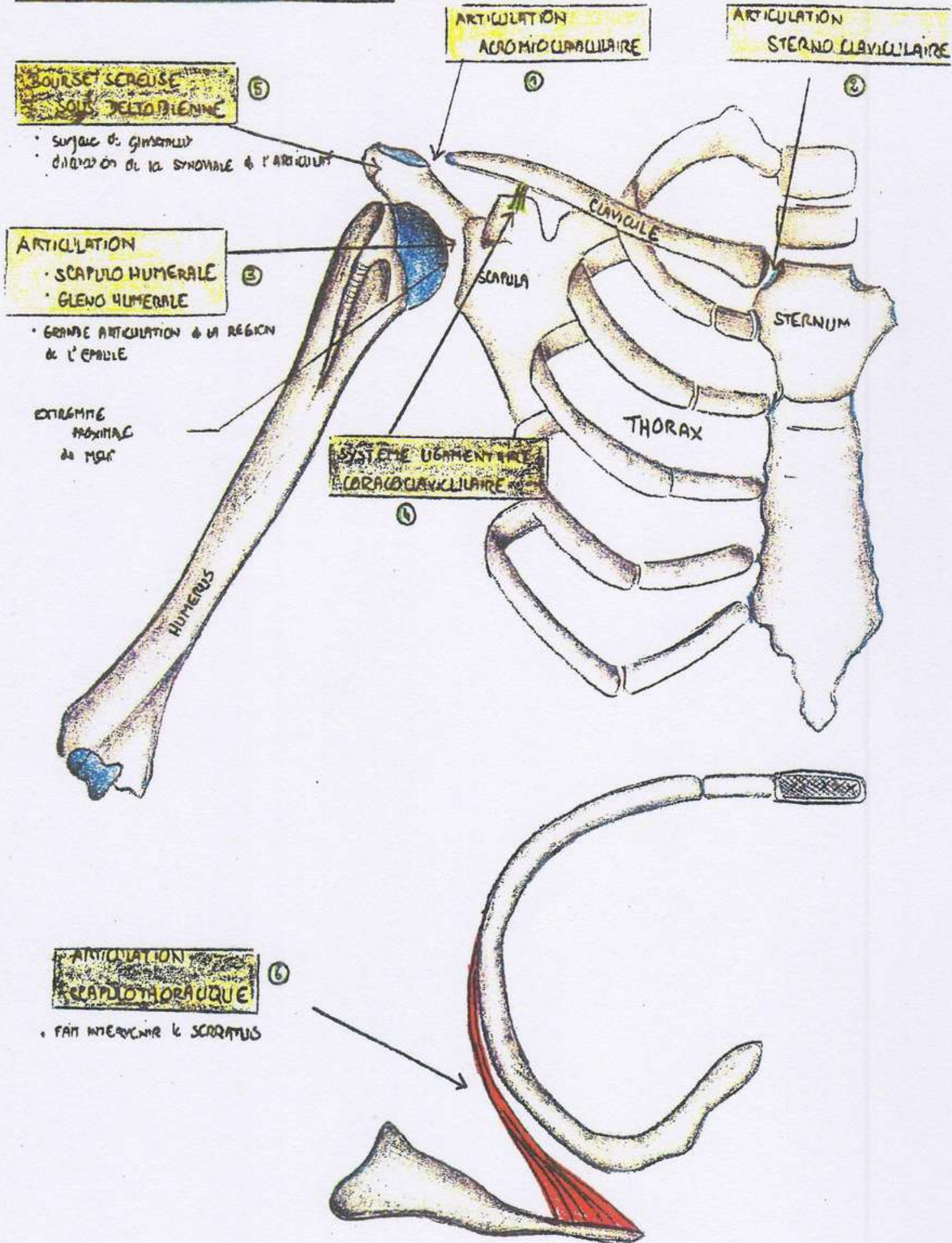

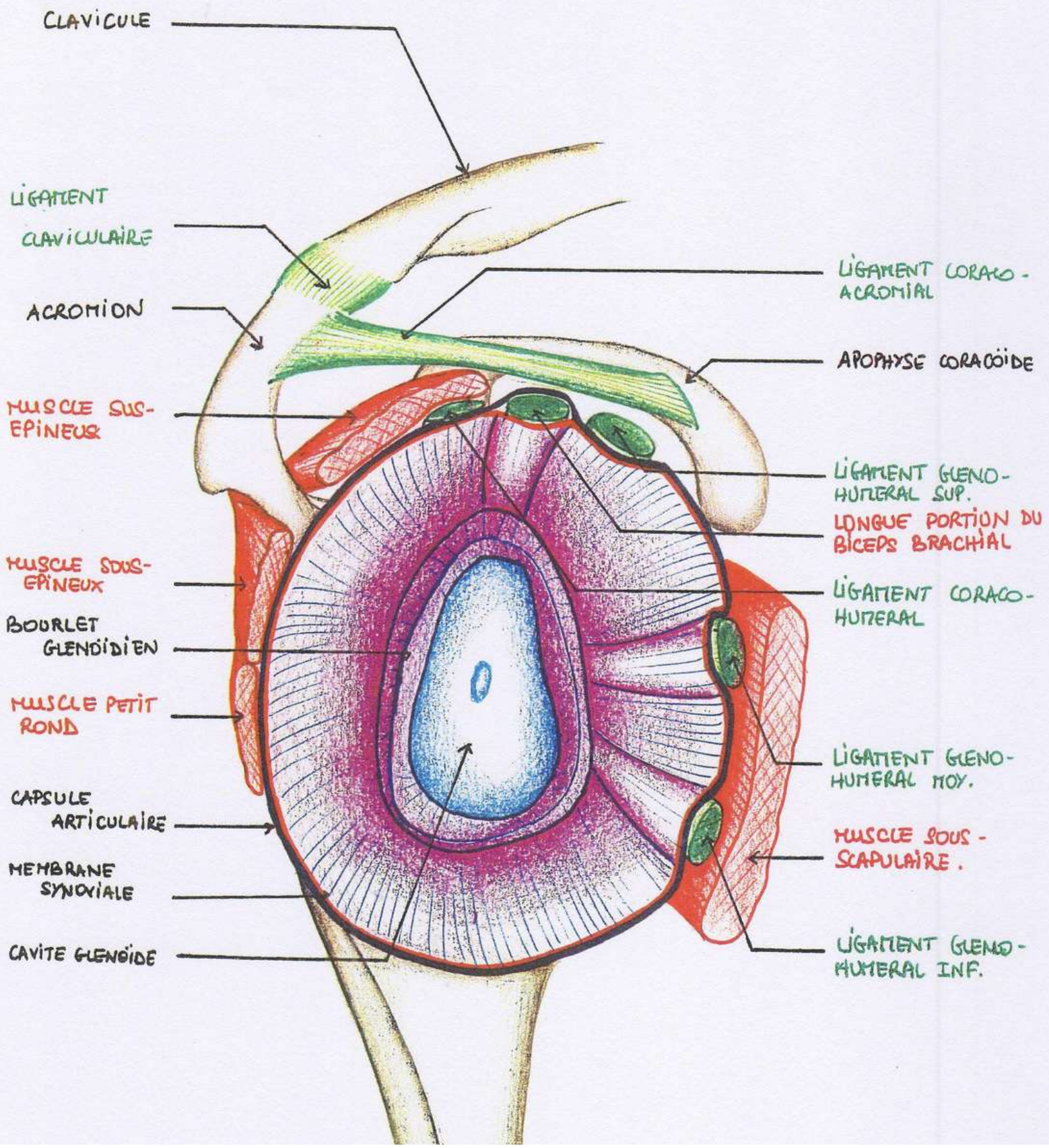

ABDUCTION



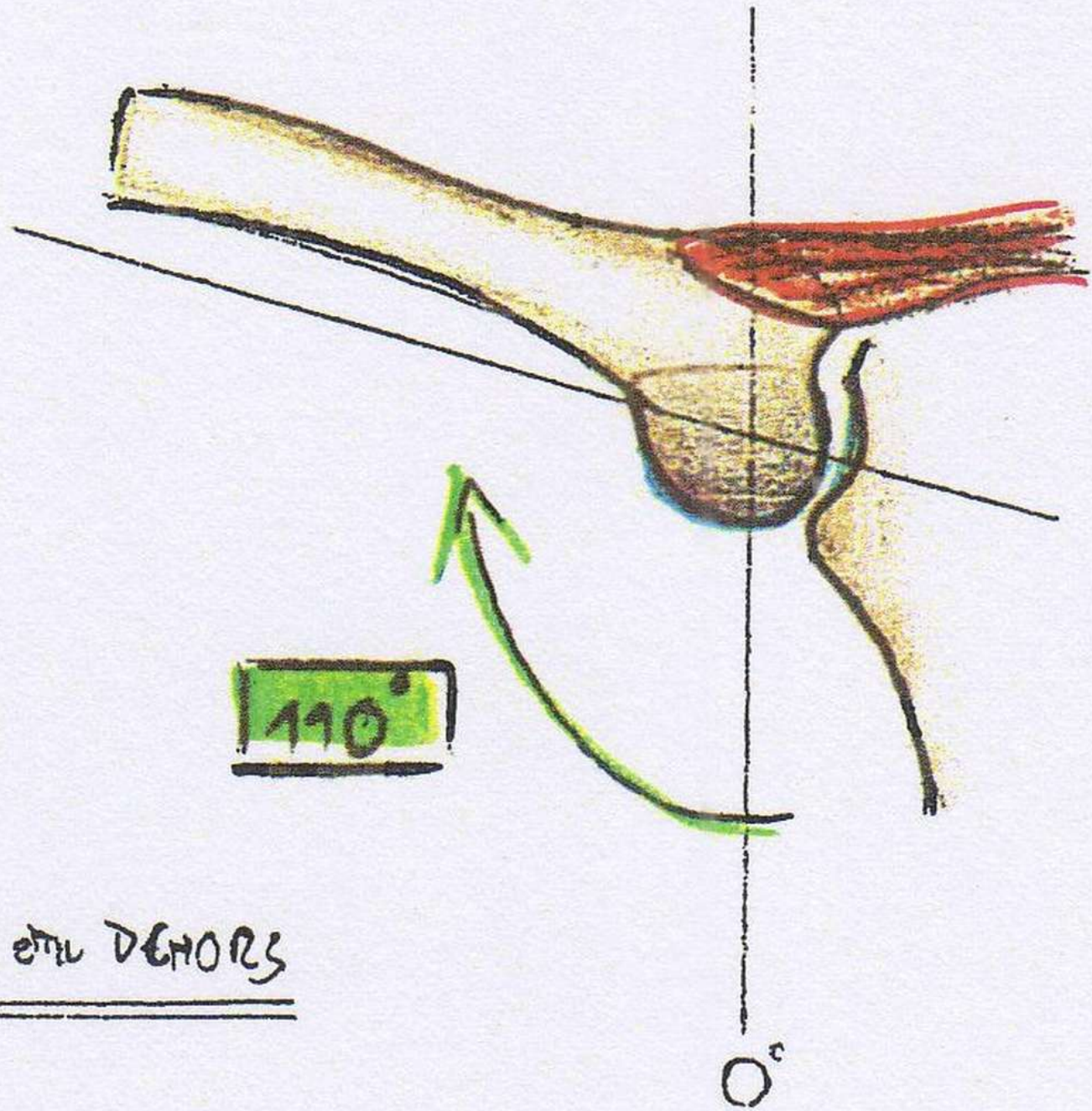

. 16 POUX 111 111 111

ADDUCTION



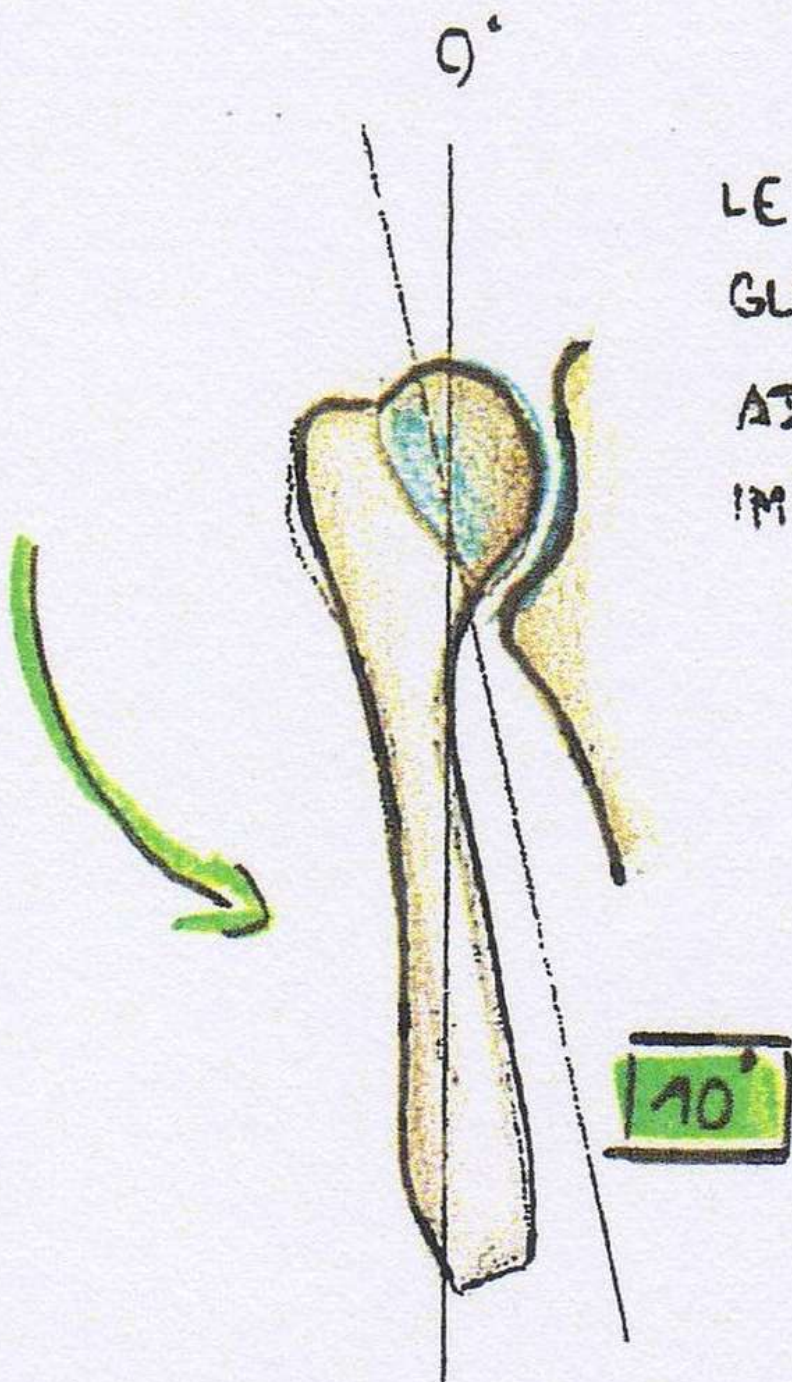

LE TUBERCULE SOUS
GLENOÏDIEN empêche un
ADDUCTION plus
IMPORTANTE

RETROPULSION

20°

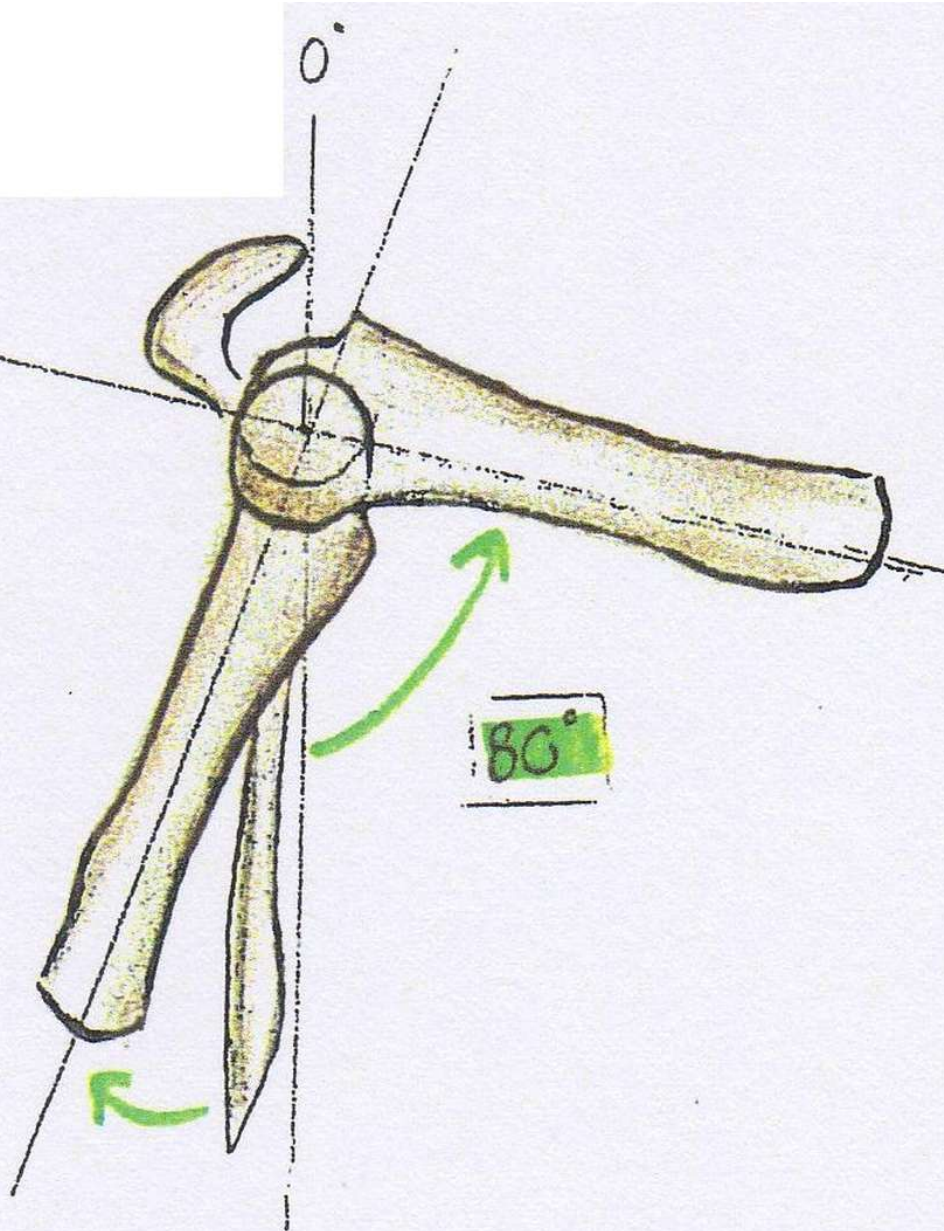

ANTEPULSIONS

ROTATION

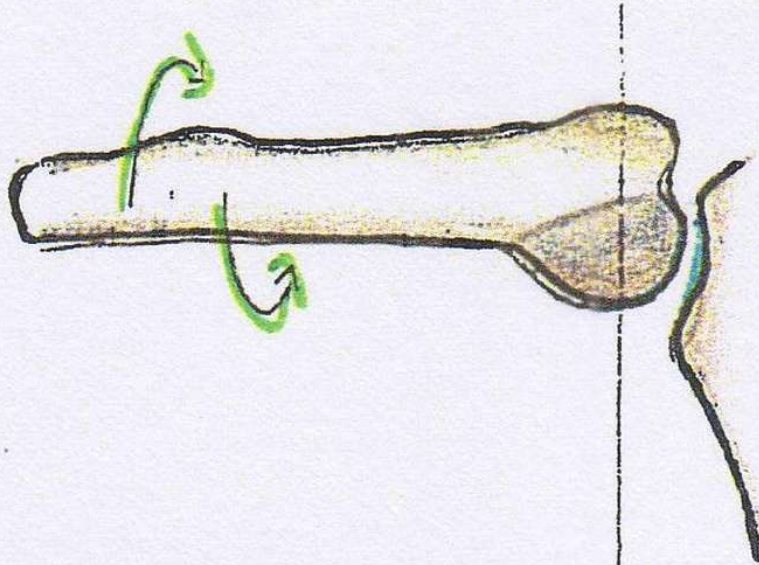

ROTAT° EXTERNE .



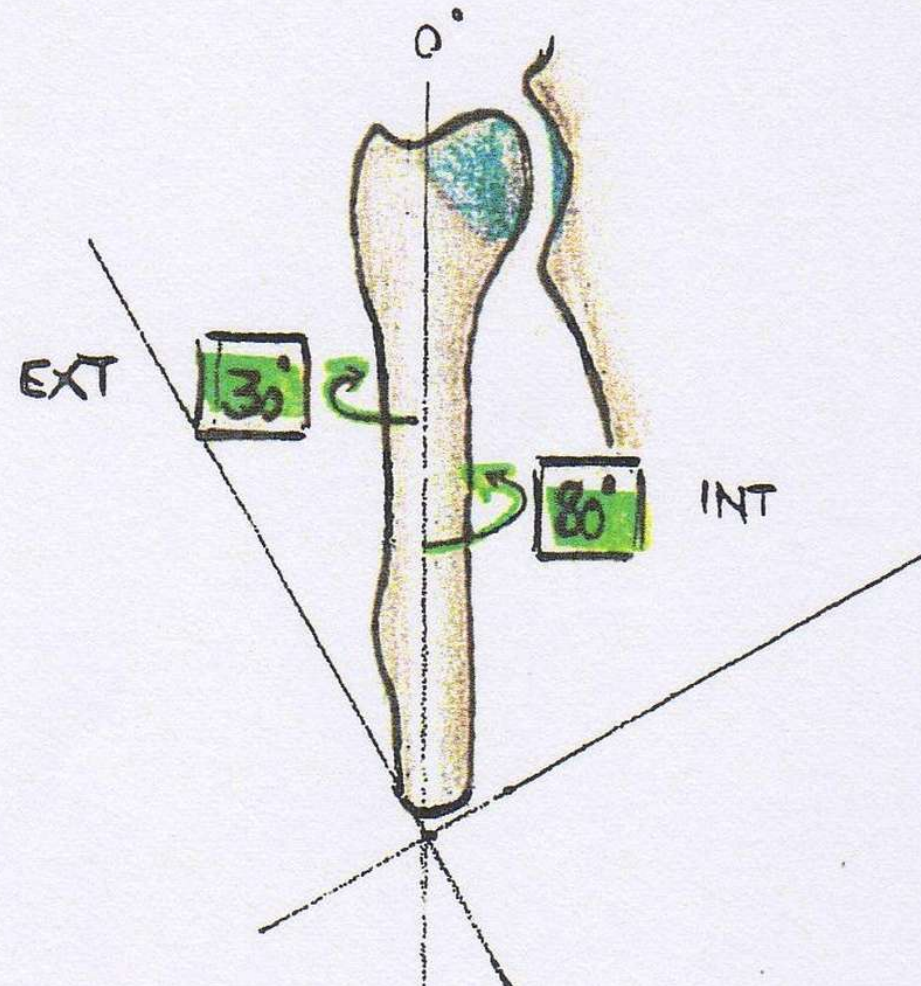

RAPPROUHEMENT

(adduct°)



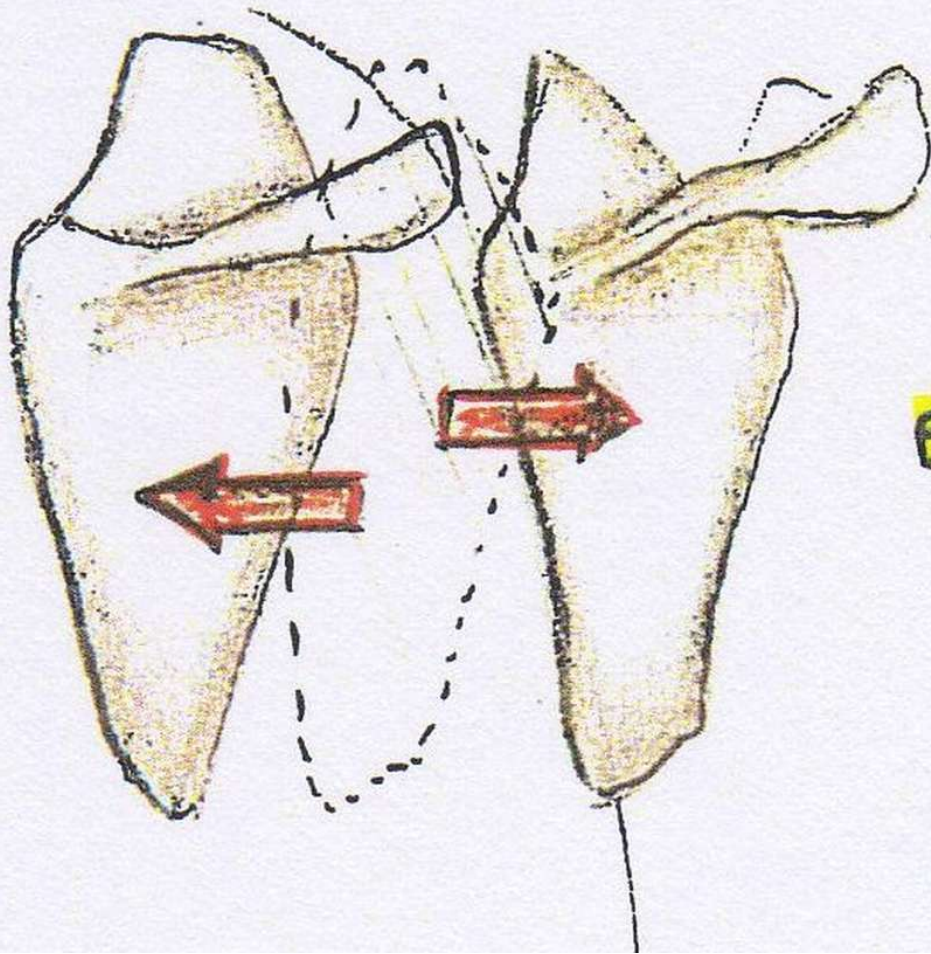

ELARTÈMENT

(abduct°)

A yellow, triangular, textured object, possibly a stylized flower or a piece of art, with a red, arrow-like shape at its base. The object has a long, thin, curved appendage extending from the top left. The background is white.

[illegible]



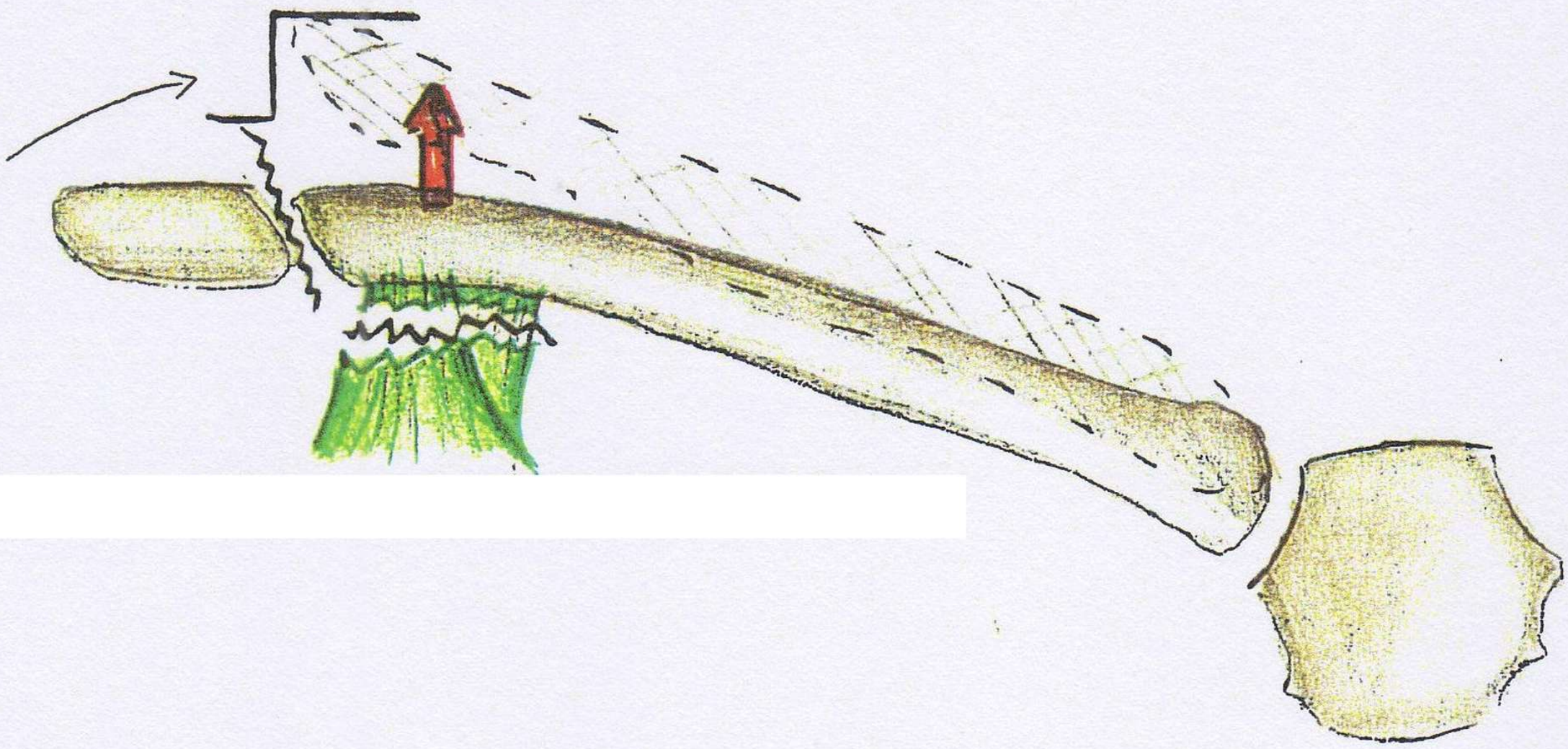

L'ARTICULATION SCAPULO - HUMERALE



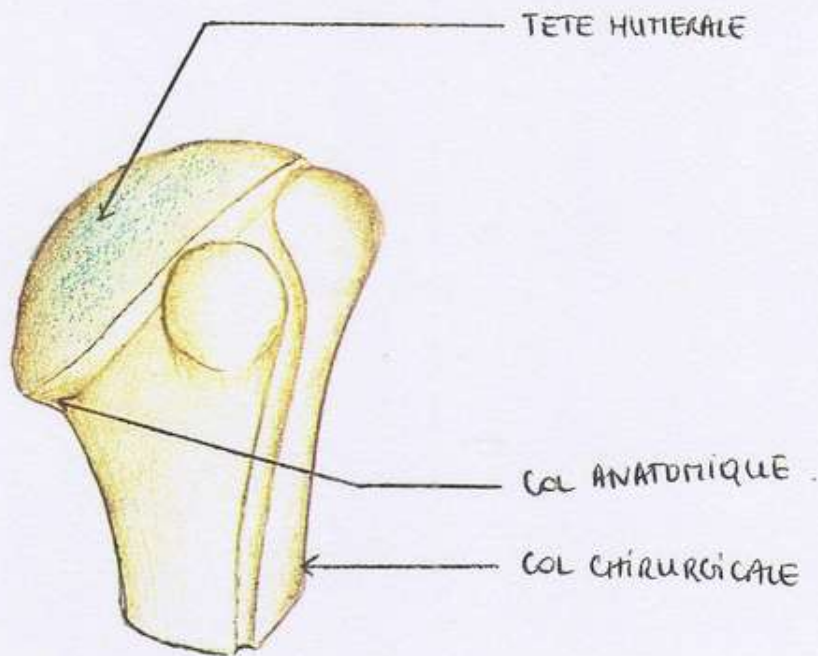

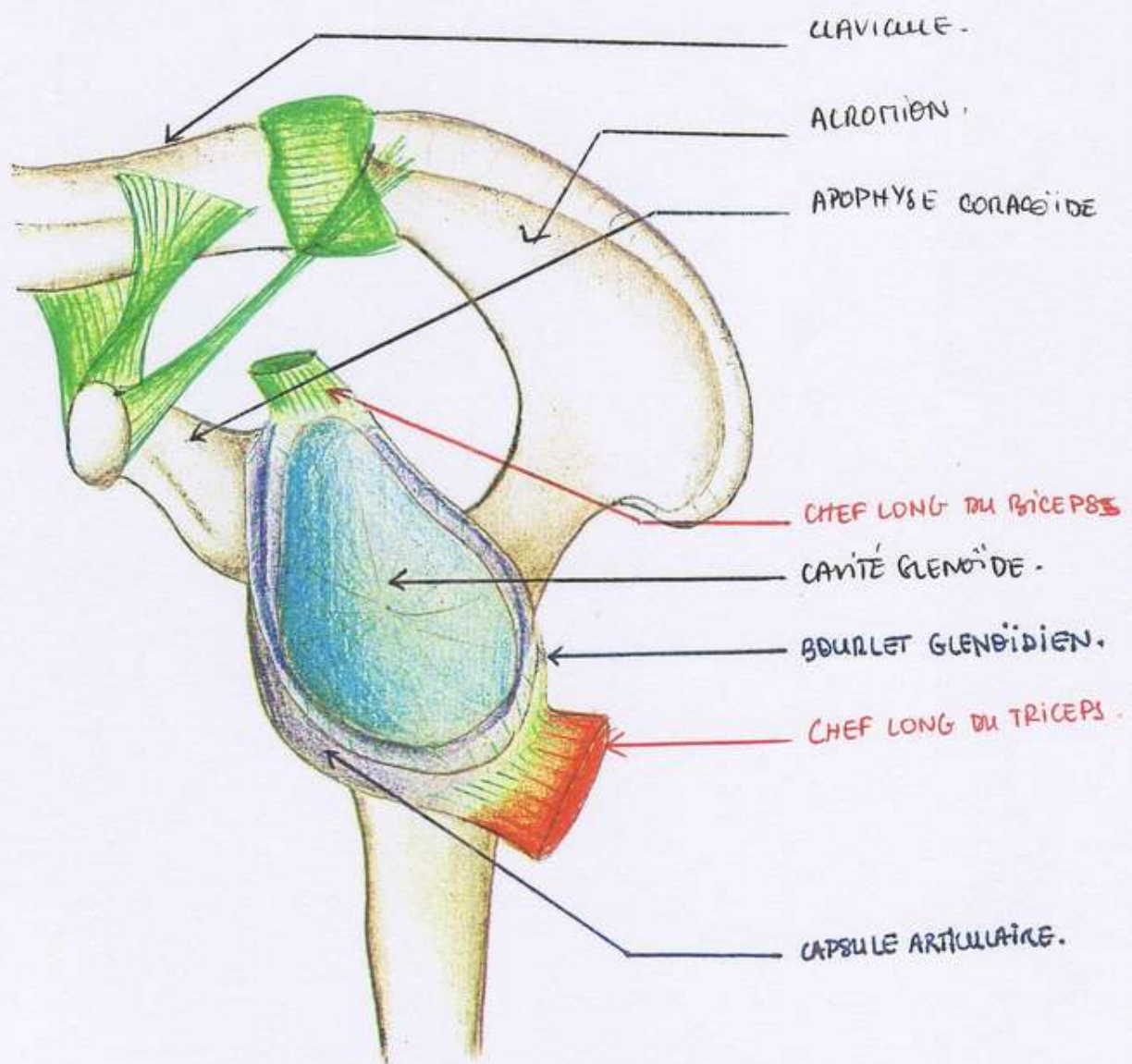

MUSCLE SUS-EPINEUX

GROSSE TUBEROSITÉ
(trochite).

COL CHIRURGICAL

MUSCLE GRAND PECTORAL

GOUTIERE INTER-
TUBEROSITAIRE
(goutière bicipitale)

MUSCLE DELTOÏDE

FOSSETTE RADIAL.

EPICONDYL LATERAL

CAPITULUM

COL ANATOMIQUE

SURFACE ARTICULAIRE DE LA SCAPULO-
HUMERALE

PETITE TUBEROSITÉ (trochin)

MUSCLE SOUS SCAPULAIRE

MUSCLE GRAND ROND

MUSCLE GRAND DORSAL

BORD ANTERIEUR

FACE MEDIALE

FACE LATERALE

MUSCLE BRACHIAL ANTERIEUR.

FOSSETTE SUS-TROCHLEENNE

EPICONDYL MEDIAL

TROCHLE HUMERAL

CONDYL HUMERAL

PALETTE
HUMERAL





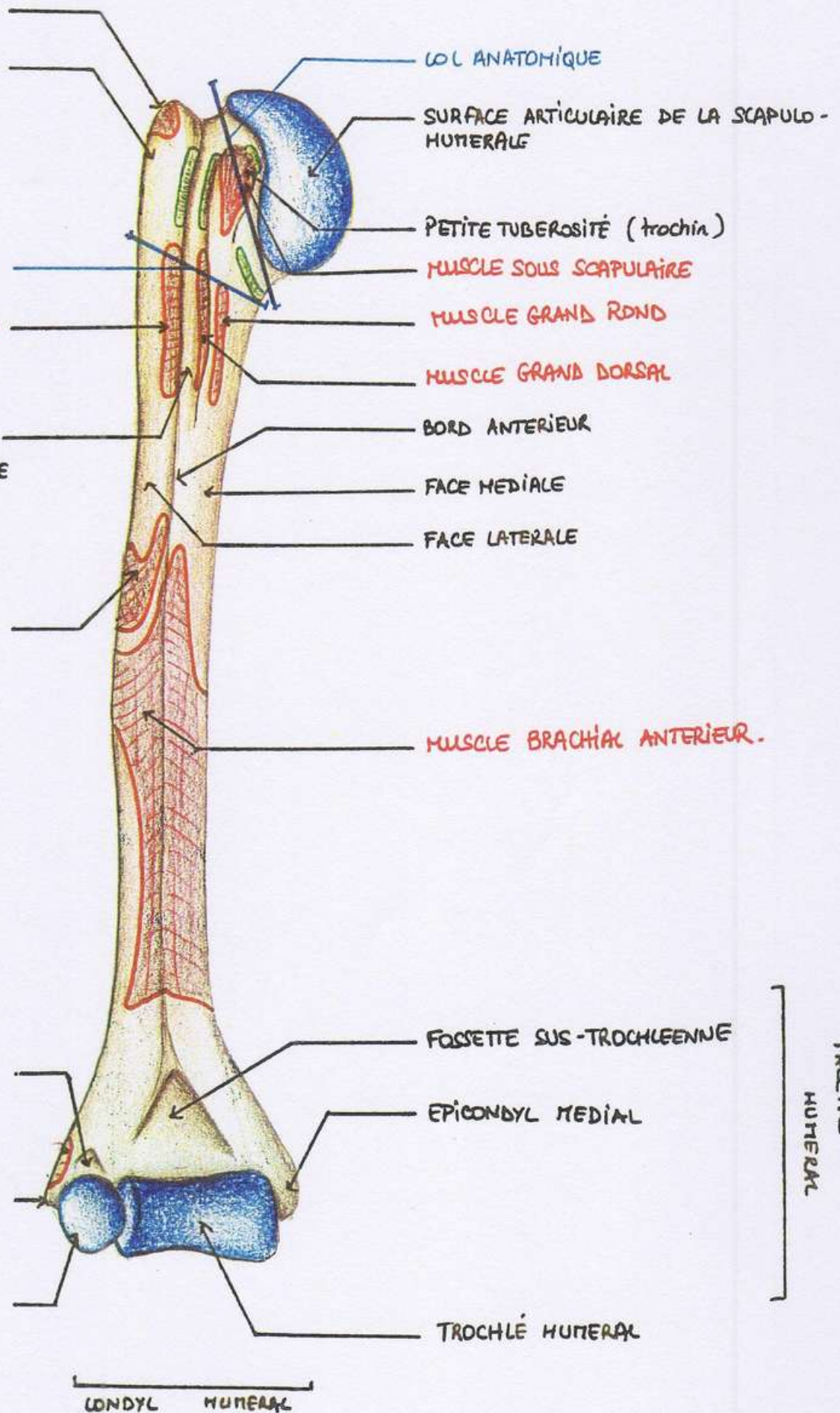

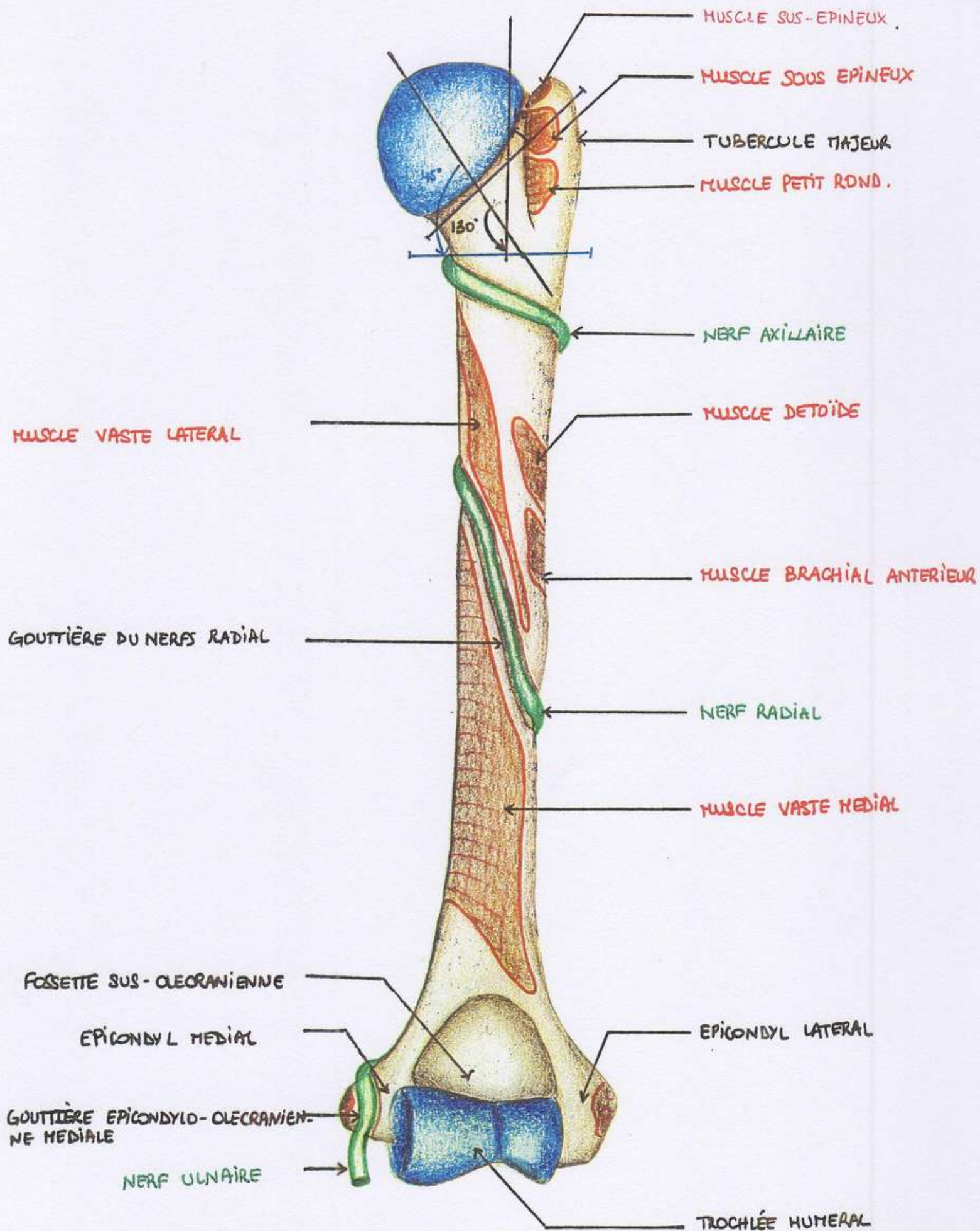

• VUE ANTERIEUR



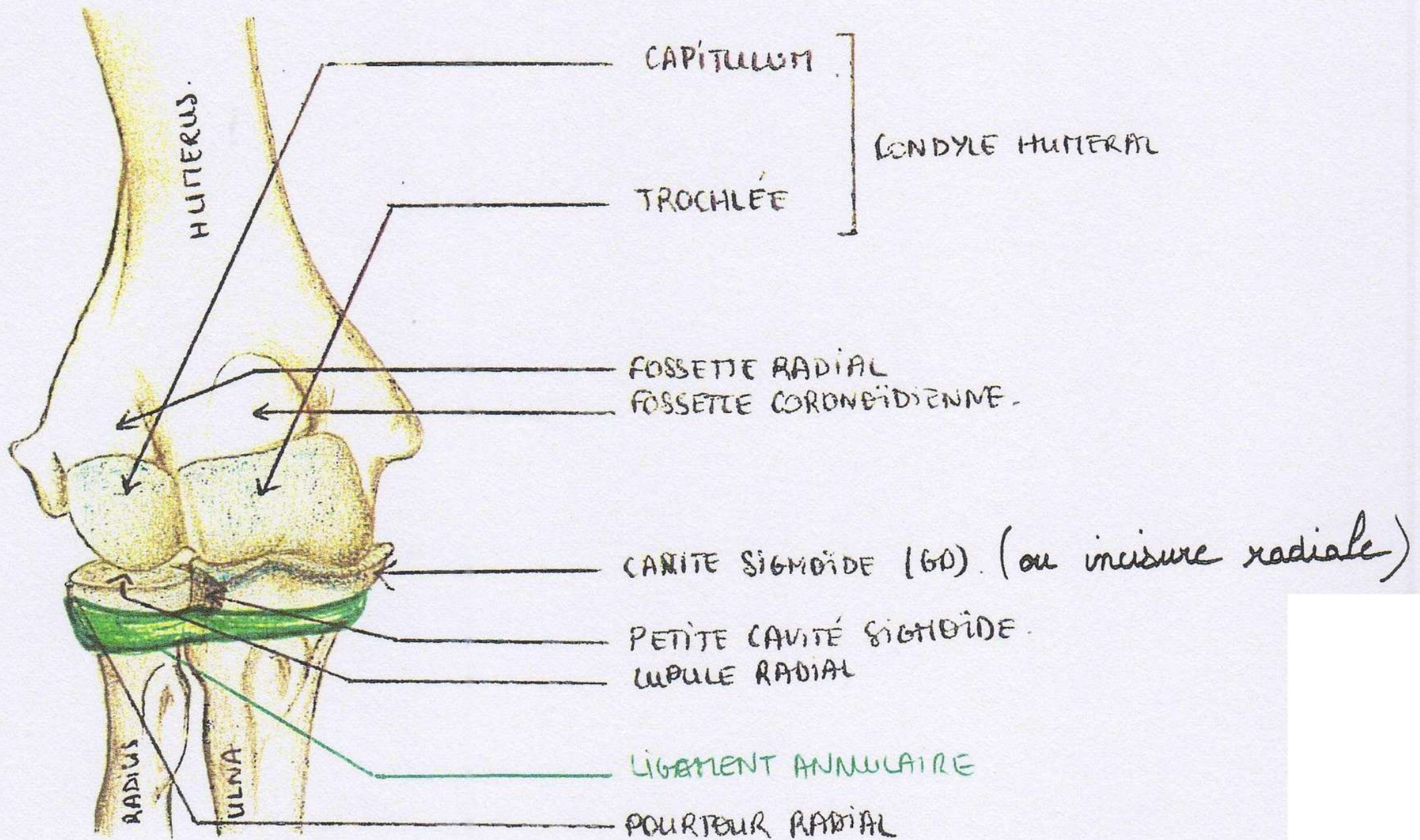

LIGAMENT ACROMIO-
CLAVICULAIRE

LIGAMENT CORACO-
ACROMIAL

LIGAMENT CORACO-
HUMERAL

LIGAMENT HUMERAL
TRANSVERSE

LIGAMENT GLENO-
HUMERAL SUPERIEUR

LIGAMENT GLENO-
HUMERAL MOYEN

LIGAMENT GLENO-
HUMERAL INFERIEUR

LONGUE PORTION DU
BICEPS BRACHIAL



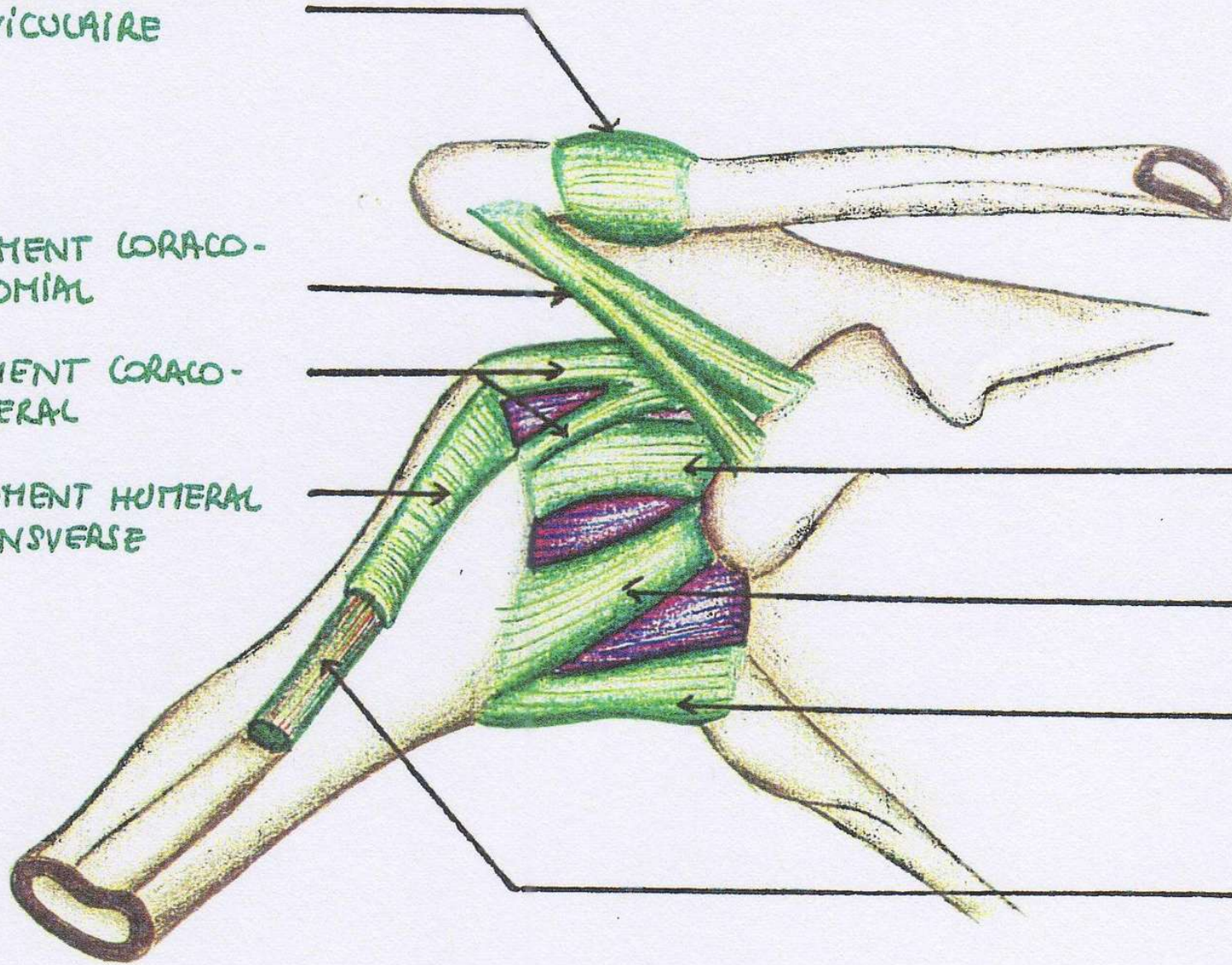

LIGAMENTS LATERAL
EXTERNE = LIGAMENTS
HUMERO-RADIAL

HUMERUS

CAPSEULE ARTICULAIRE
(capsule)

LIGAMENTS LATERAL
INTERNE = LIGAMENT
HUMERO-ULNAIRE

FEUILLET MOYEN DU
LIGAMENT LATERAL EXTERNE
FEUILLET ANTERIEUR DU
LIGAMENT LATERAL EXTERNE

FEUILLET ANTERIEUR
DU LIGAMENT LATERAL
INTERNE

FEUILLET POSTERIEUR DU
LIGAMENT LATERAL
INTERNE

LIGAMENT ANNULAIRE

TENDON DU BICEPS

RADIUS

ULNA

TUBEROSITE CORONOÏDIEEN.



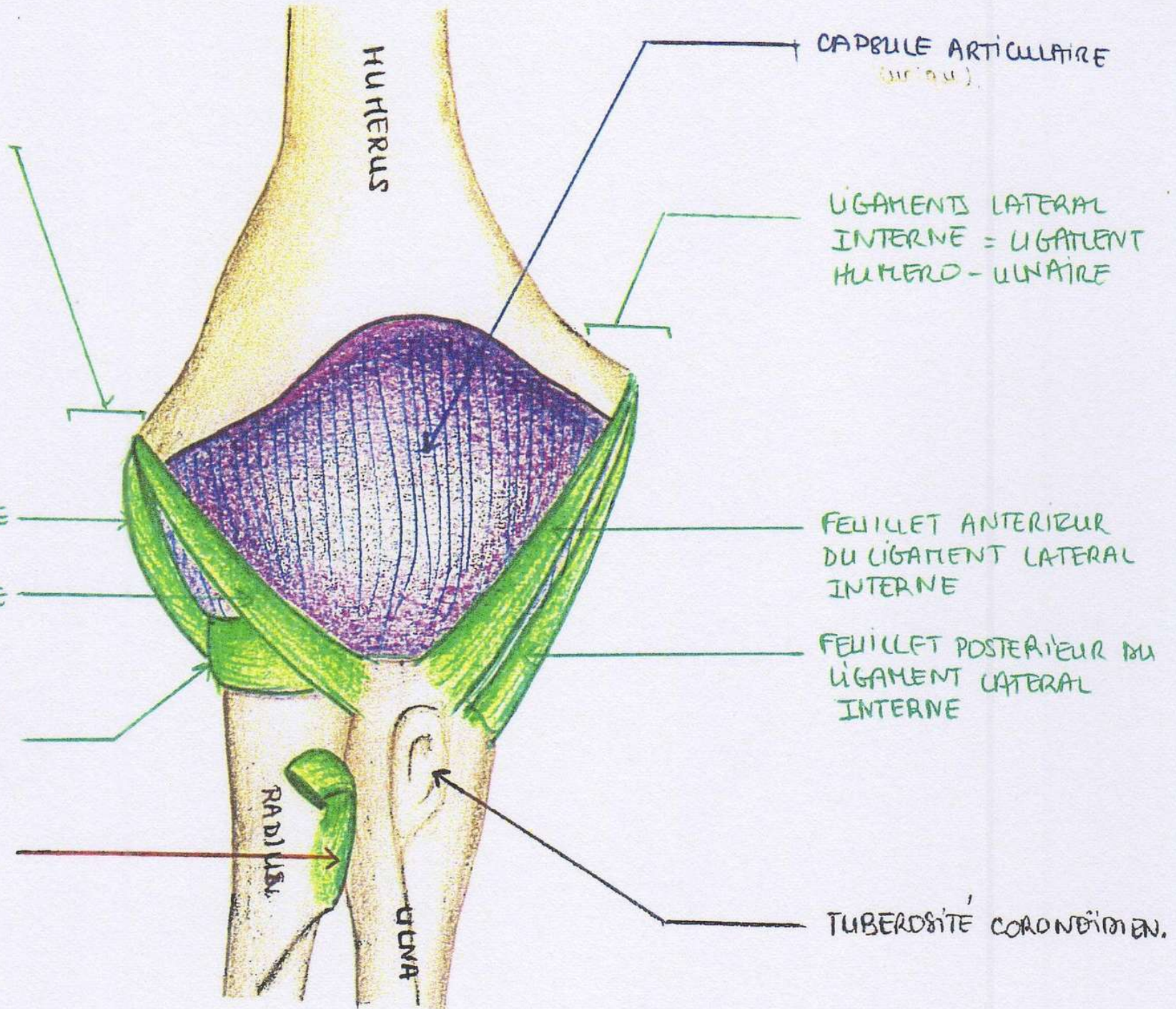

• VUE POSTERIEUR.







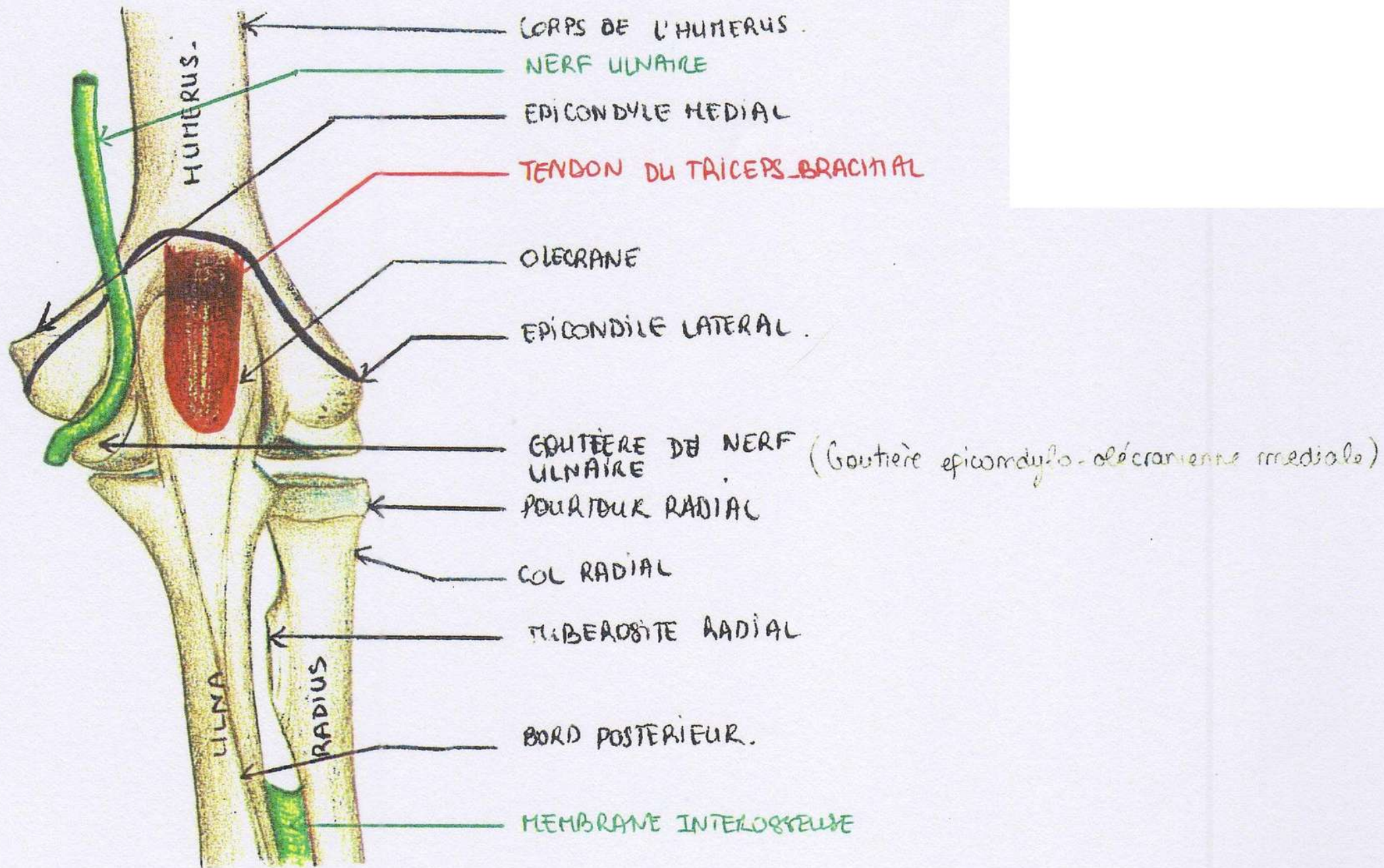

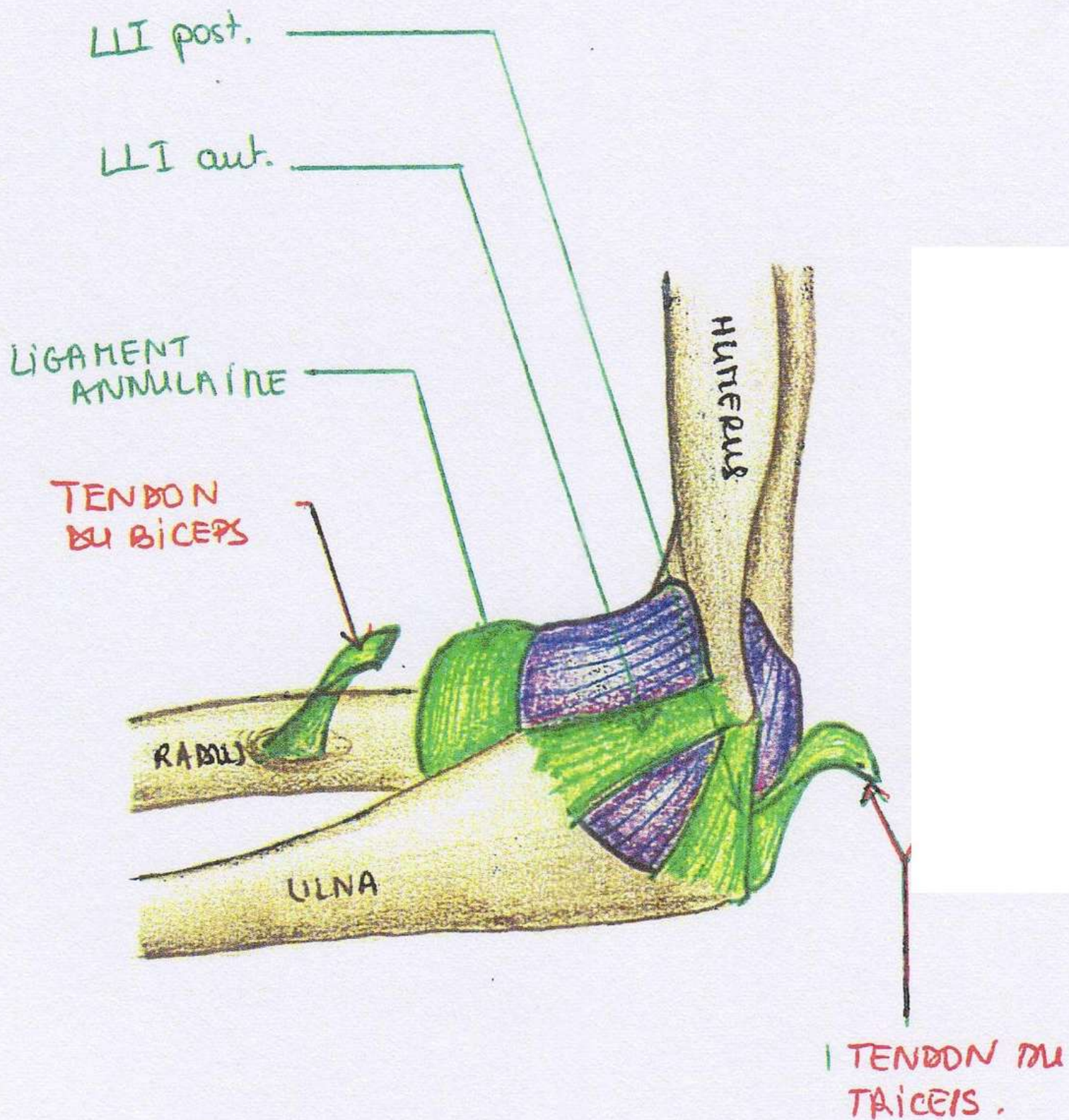

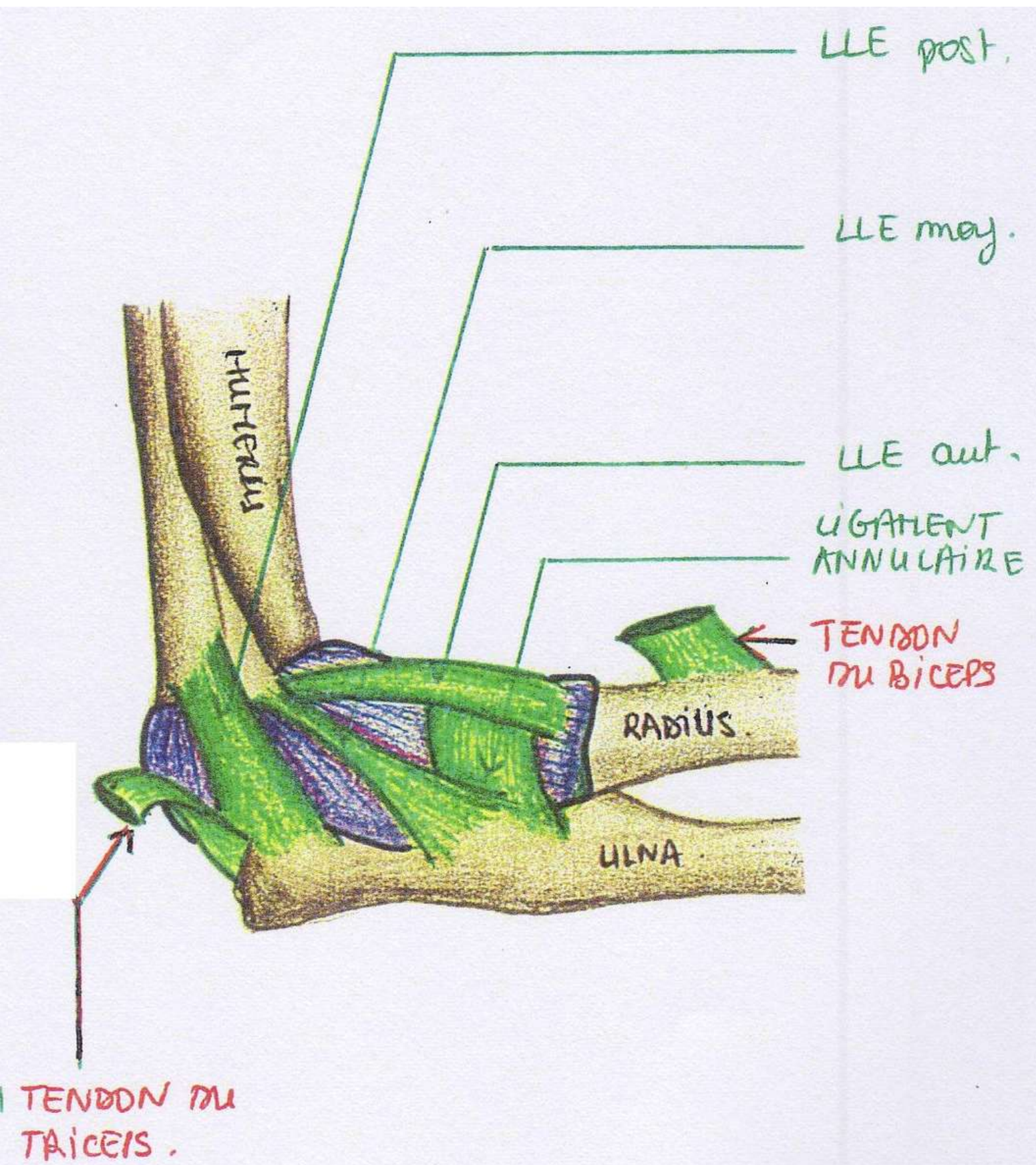

ARTICULATION SCAPULO - HU



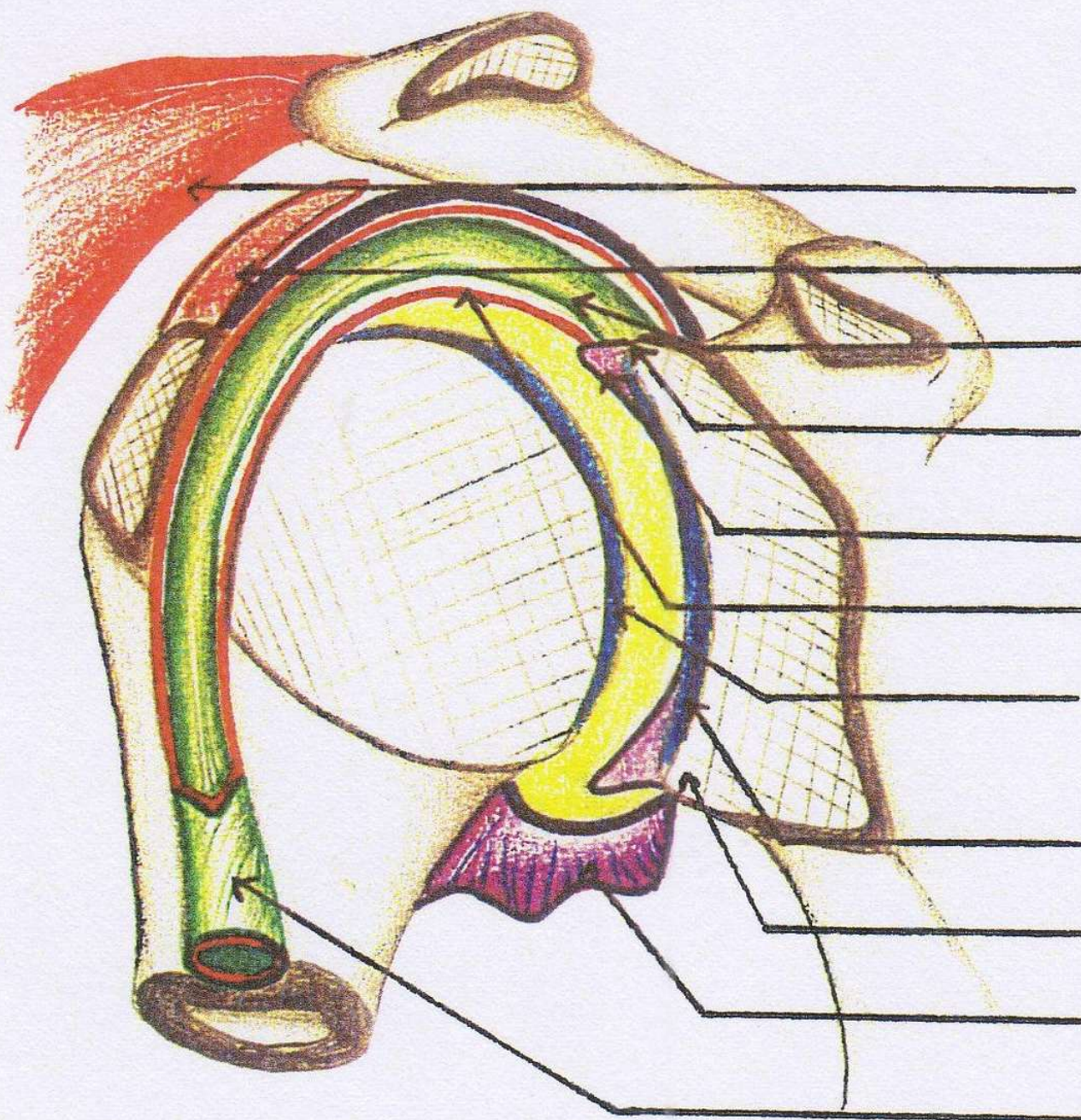

MUSCLE DELTOÏDE

MUSCLE SUS-EPINEUX

LONGUE PORTION DU BICEPS BRACHIAL

TUBERCULE SUS-GLENOÏDIEN

BOURLET GLENOÏDIEN

MEMBRANE SYNOVIALE

TÊTE ARTICULAIRE DE L'HUMÉRUS .

CAVITÉ GLENOÏDE

TUBERCULE SOUS-GLENOÏDIEN

CAPSULE ARTICULAIRE

LIGAMENT TRANSVERSE

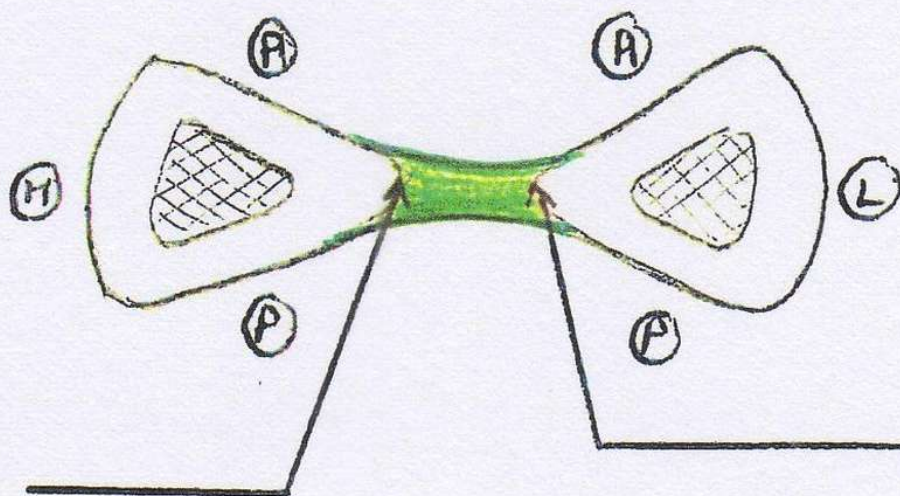

BORD
OSSEUX DE
L'ULNA

BORDS OSSEUX DU RADIUS

L'AVANT-BRAS.

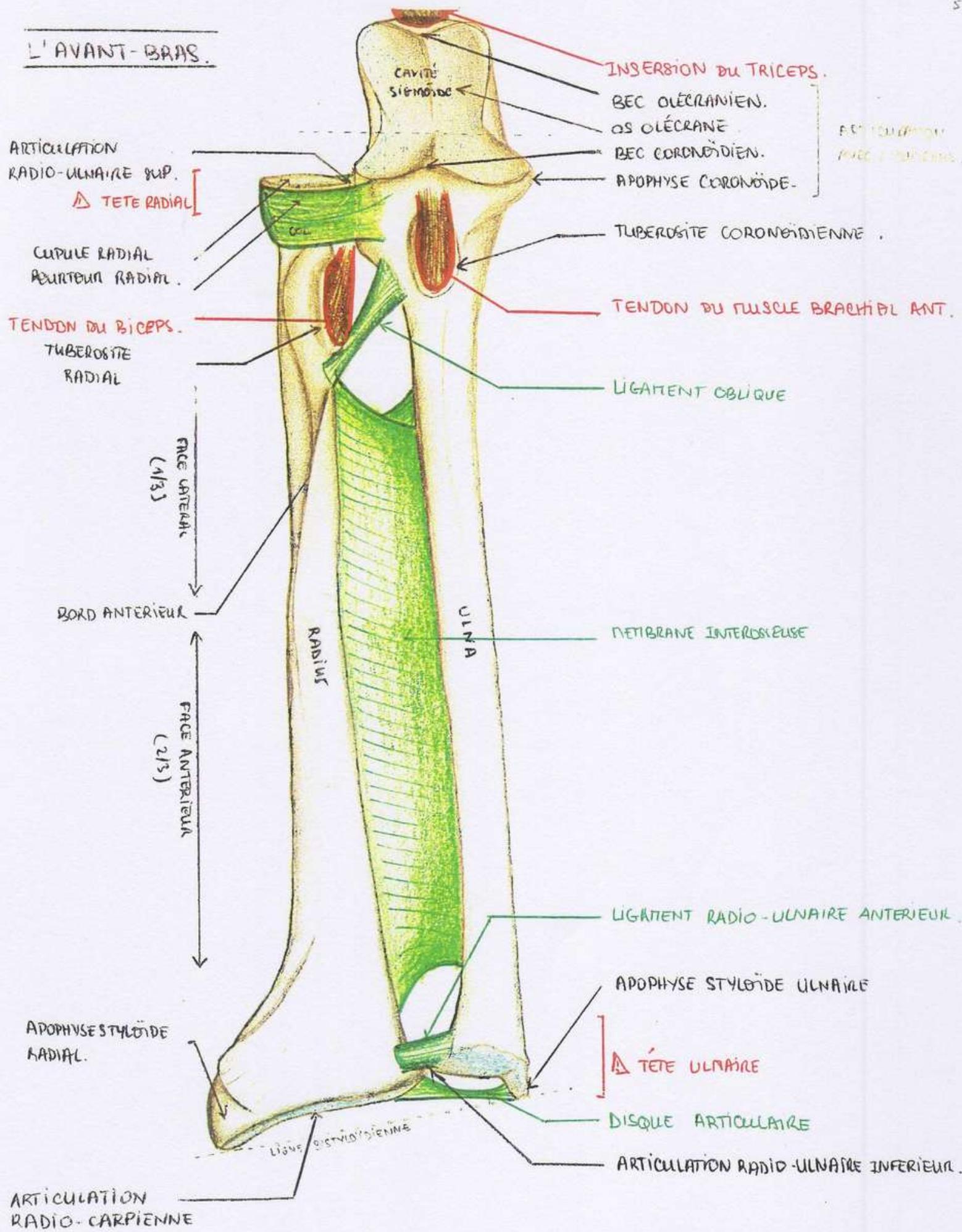

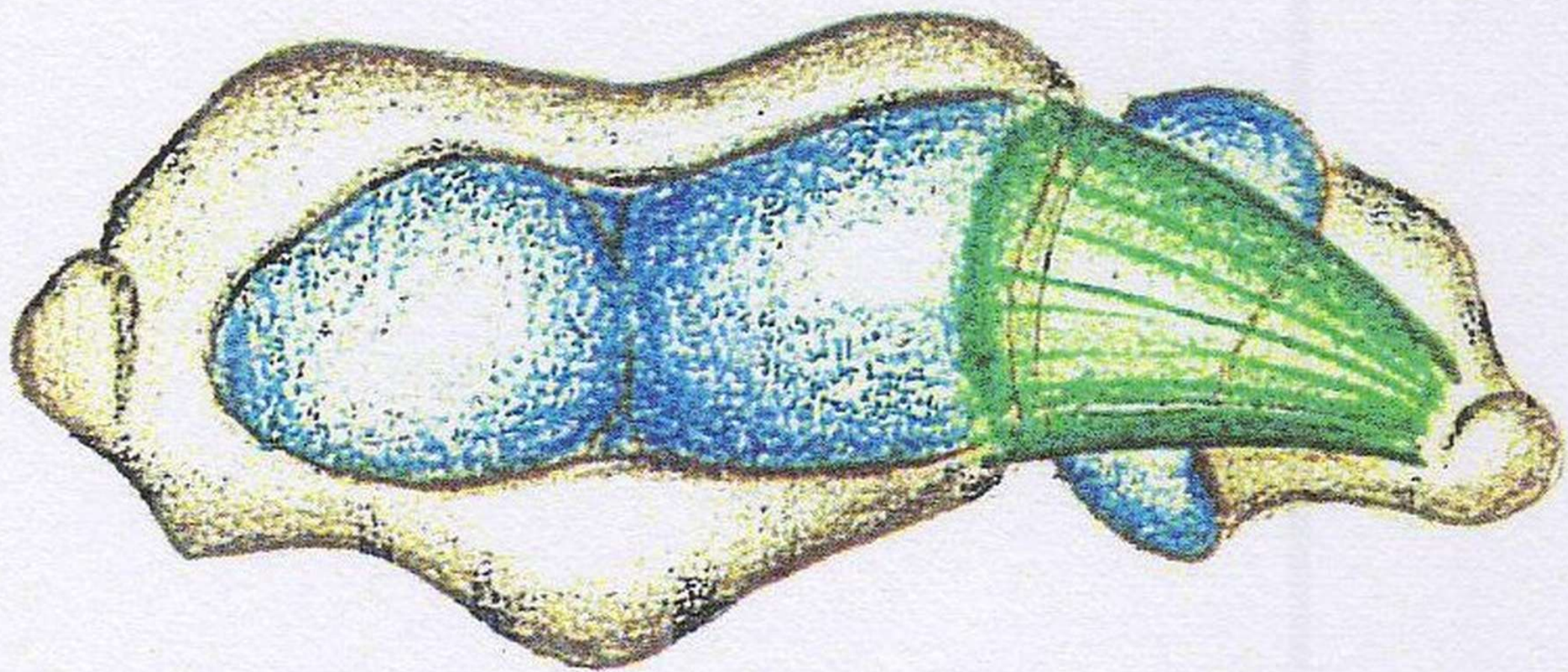

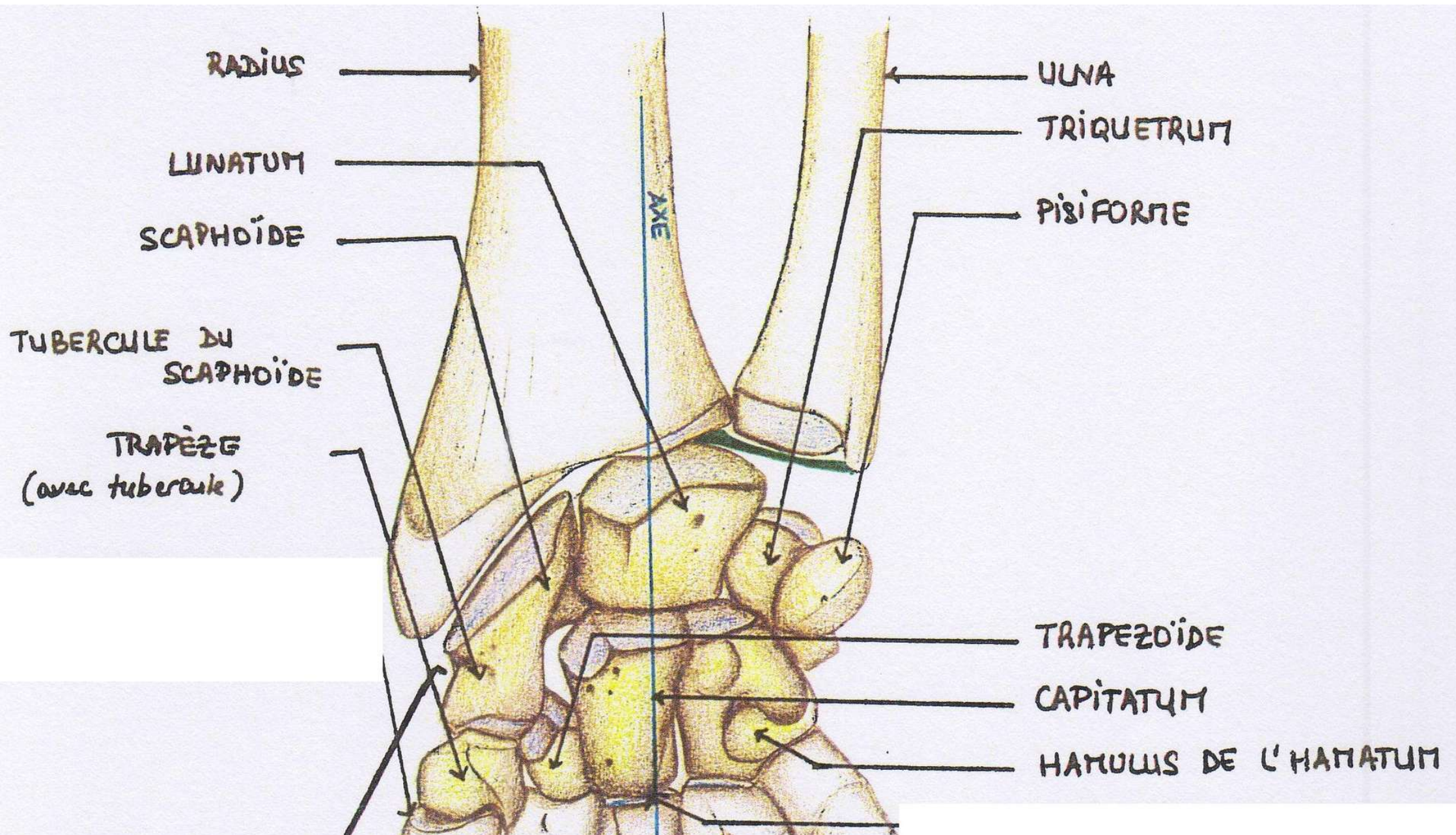

Coupe du carpe proximal.







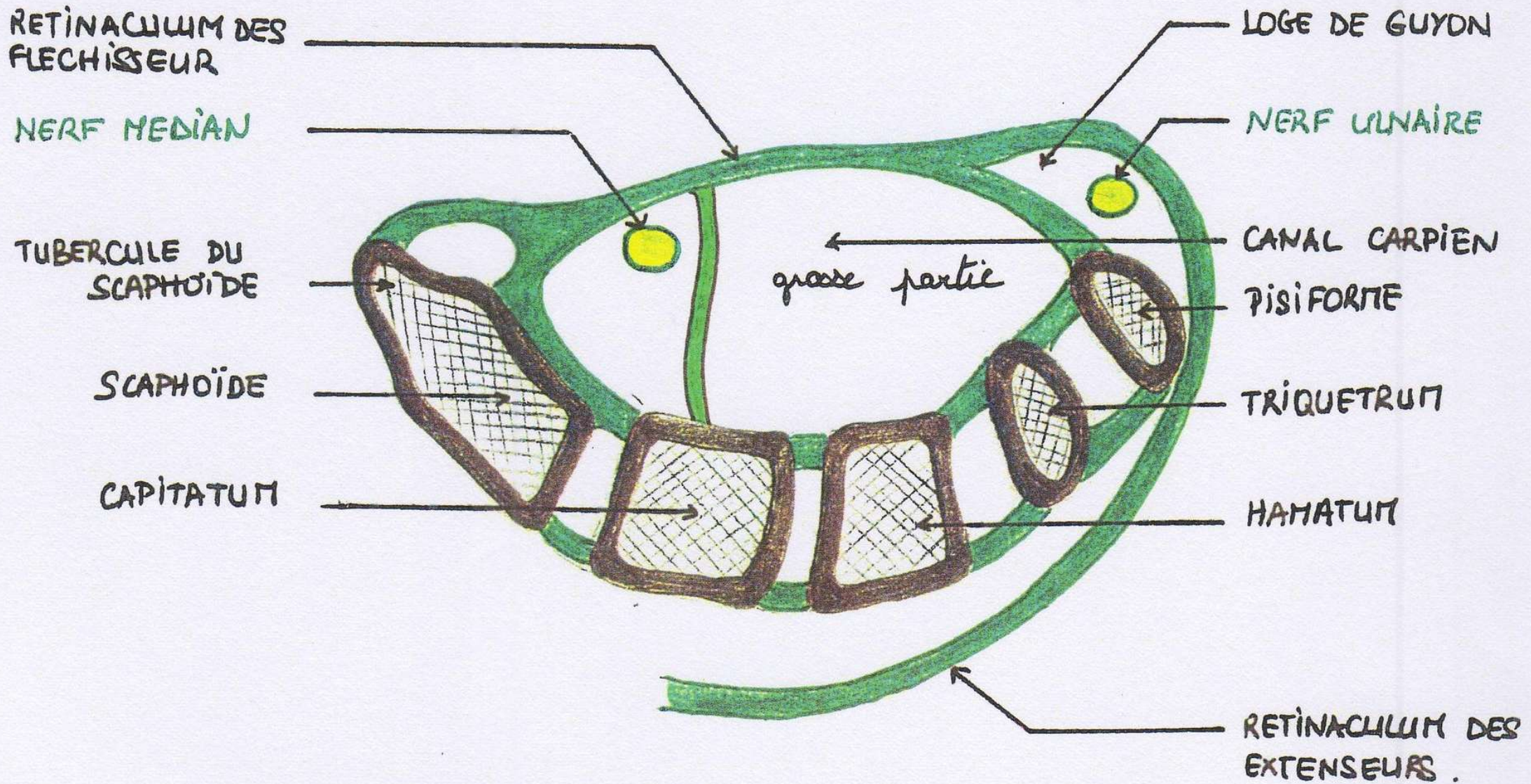

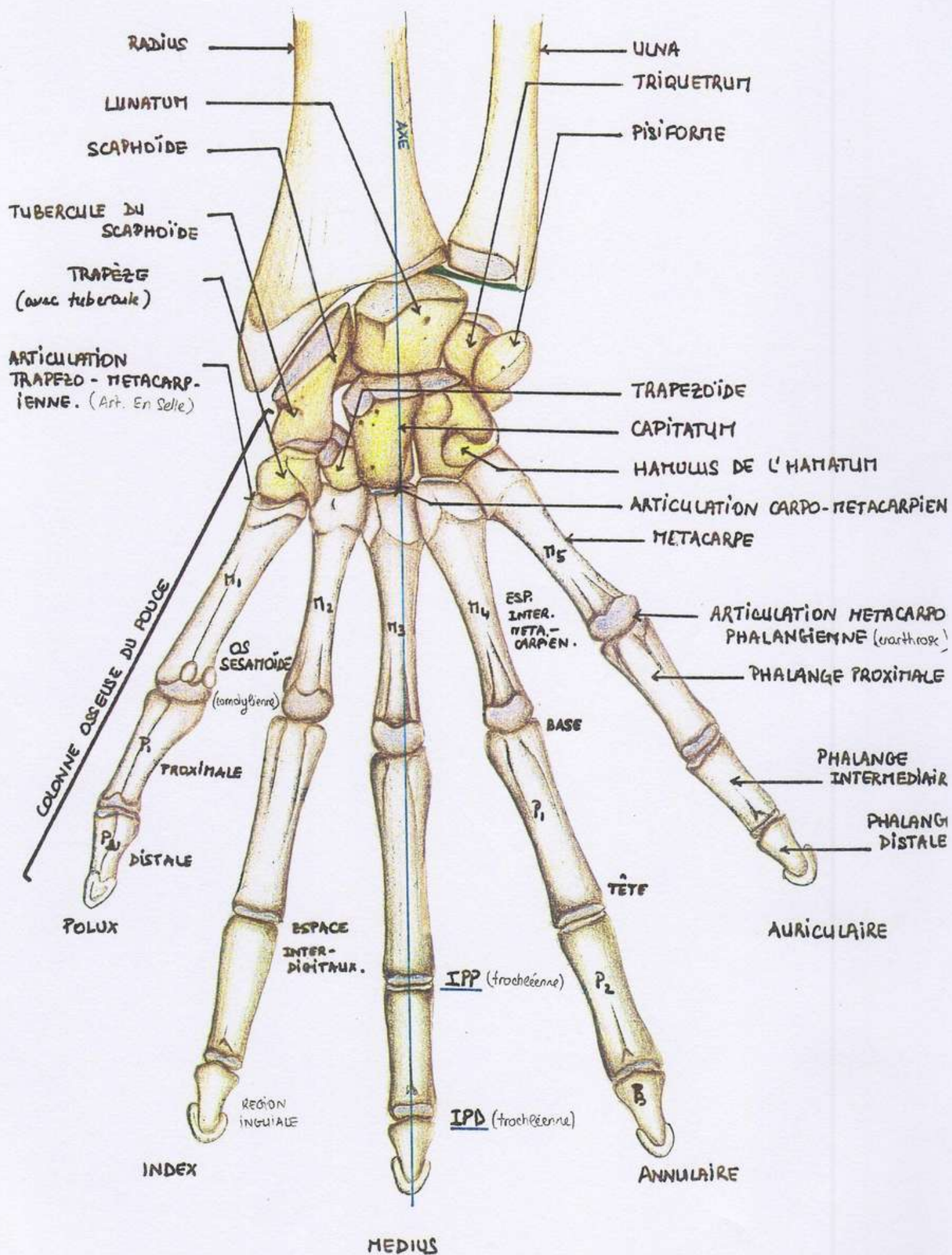

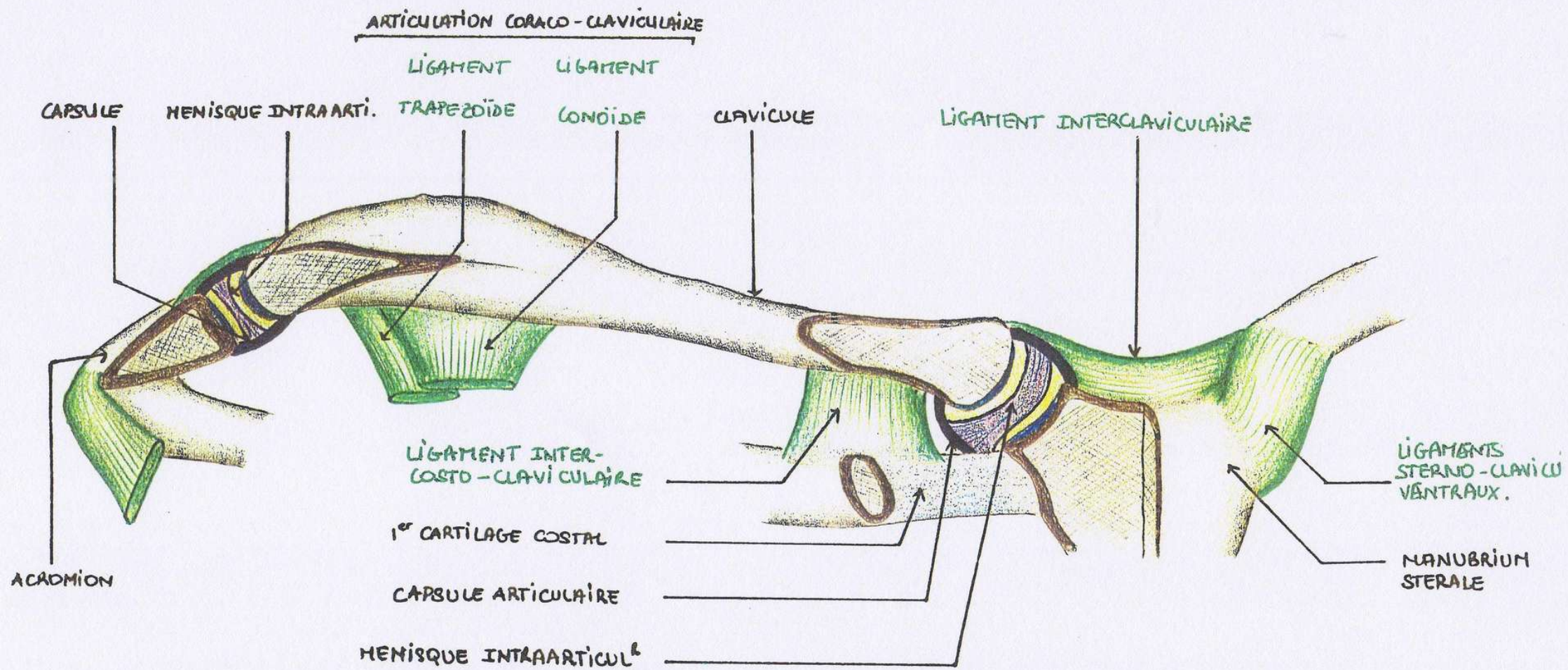

• vue antérieur

RETINACULUM DES
EXTENSEURS

RETINACULUM DES
FLECHISSEURS

TUBERCULE DU
SCAPHOÏDE

TUBERCULE DU
TRAPÈZE .

CORDE SUPERIEUR

DISQUE ARTICULAIRE

LOBE DE GUYON

PISTIFORME

HAMULUS DE L' HAMATUM .

CORDE INFERIEUR .





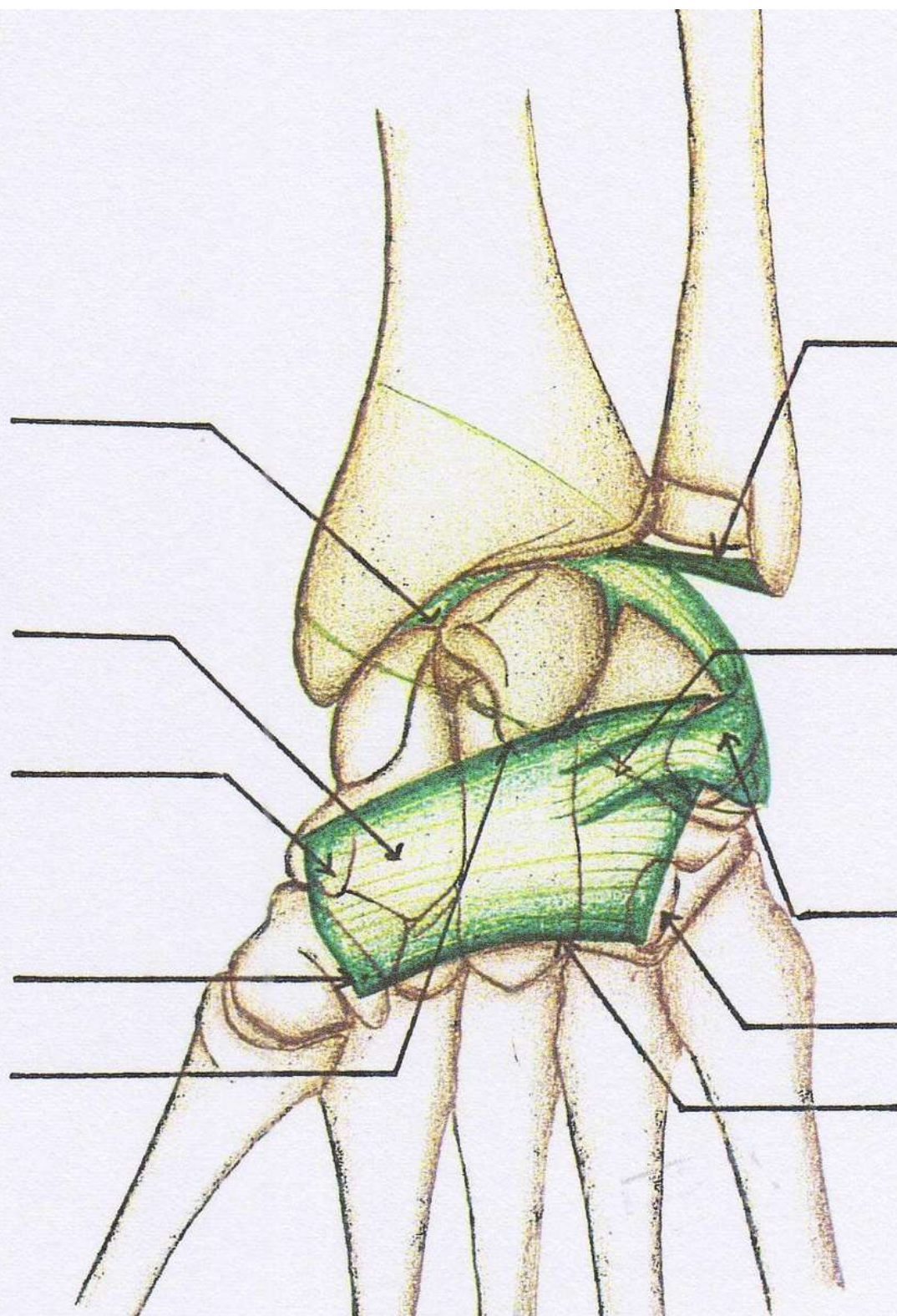

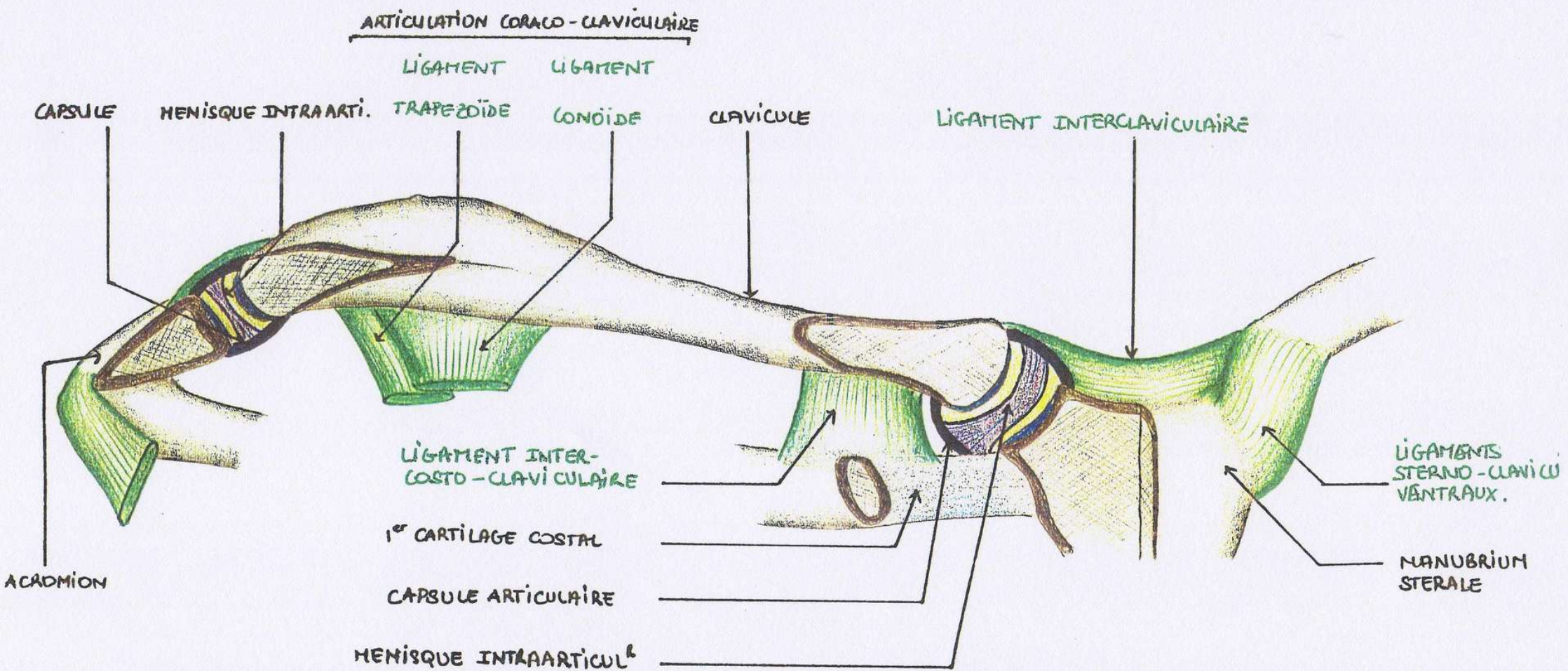

angle supérieur

BORD SUPERIEUR

angle supracolaire

BORD-SPINAL

BORD AXILLAIRE

angle inférieur

EPINE
TRANSVERSAL.

APOPHYSE CORACOÏDE

FOSSE SOUS SCAPULAIRE

APOPHYSE
ACROMIAL

TUBEROSITÉ
SUS GLENÉIDIENNE

CAVITÉ
GLENÉIDE

SEURCIL
GLENÉIDE

TUBEROSITÉ
SOUS
GLENÉIDIENNE

COL

PILIER

