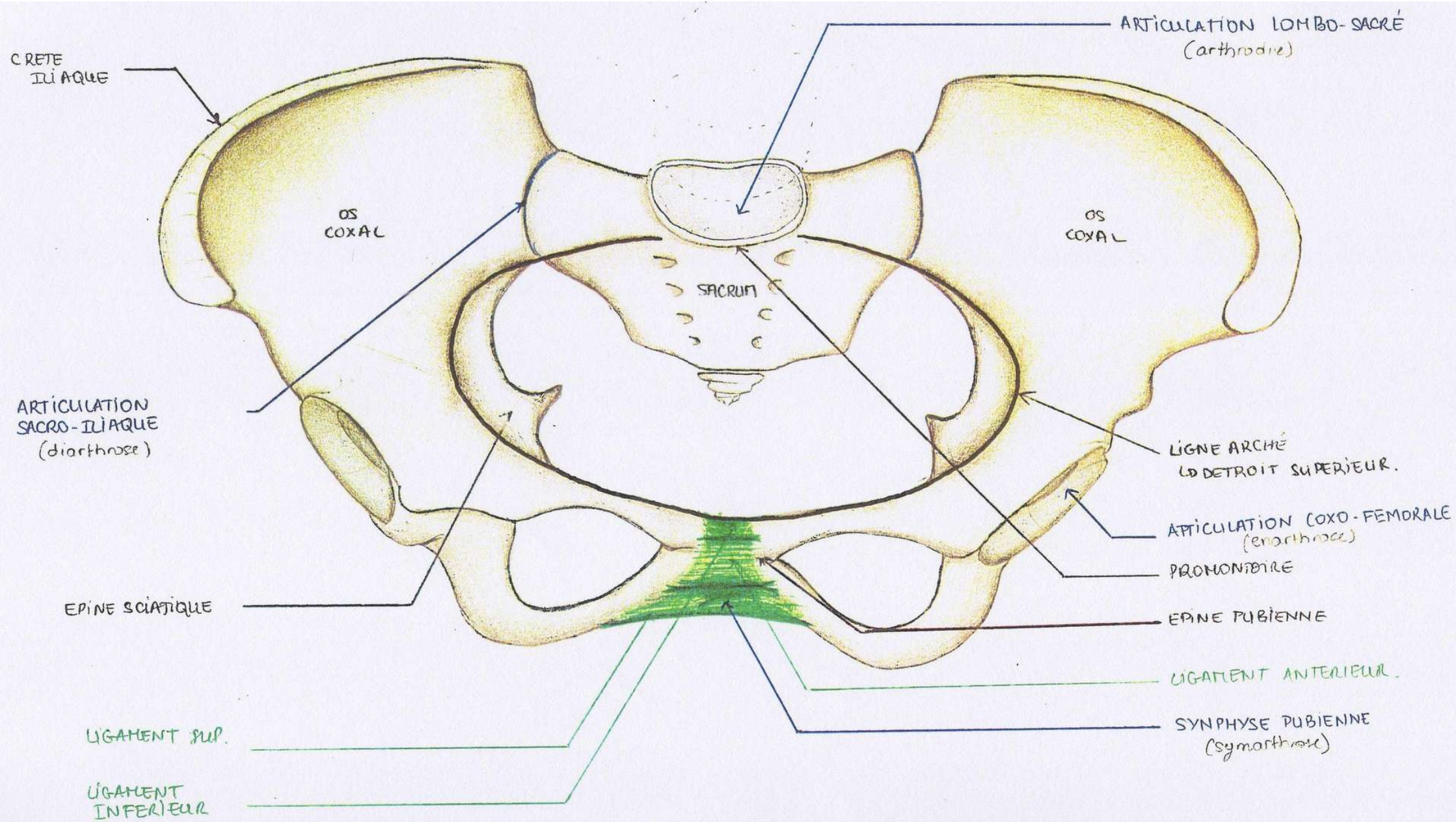
LE BASSIN : coupe scanner





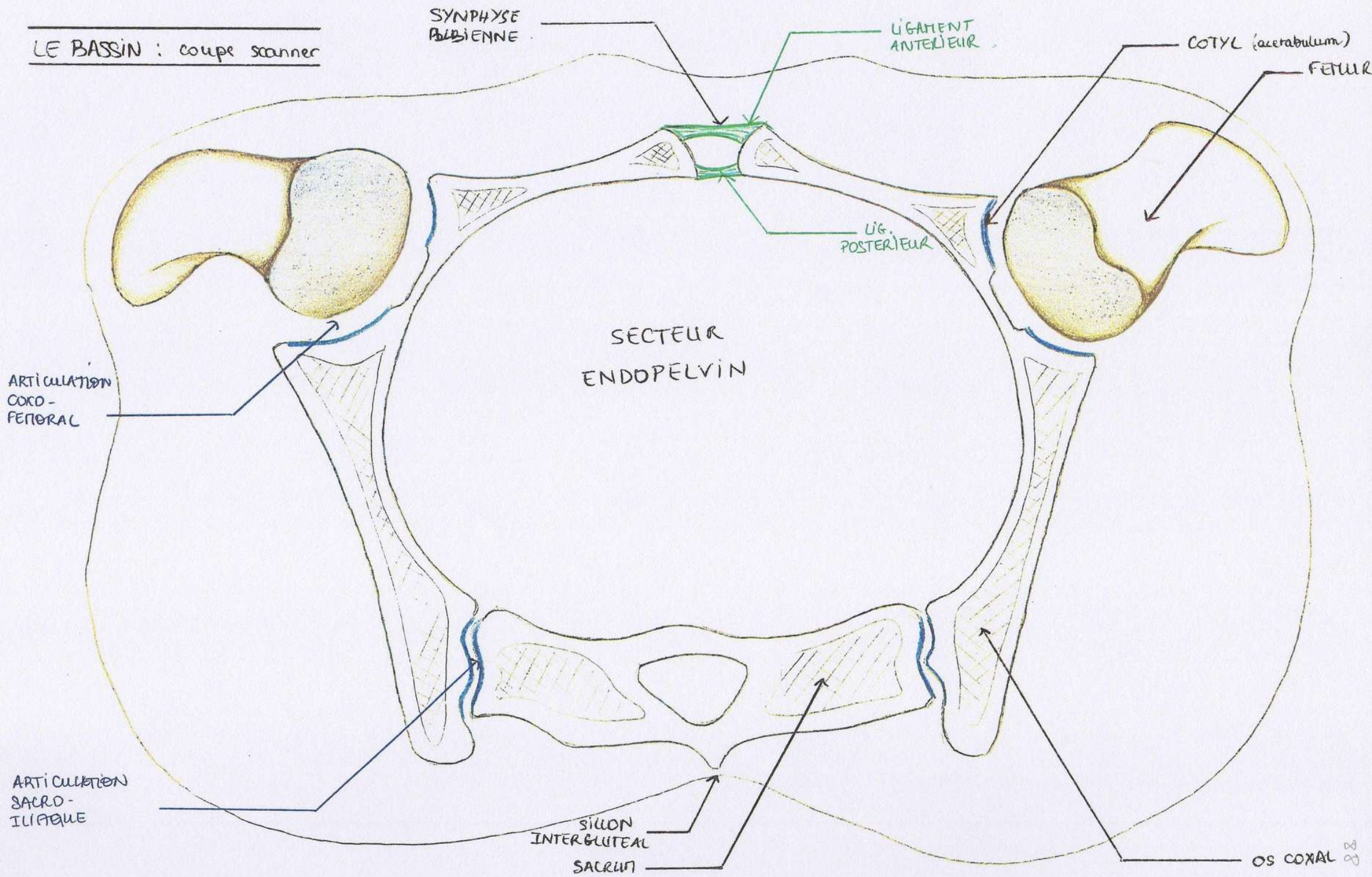

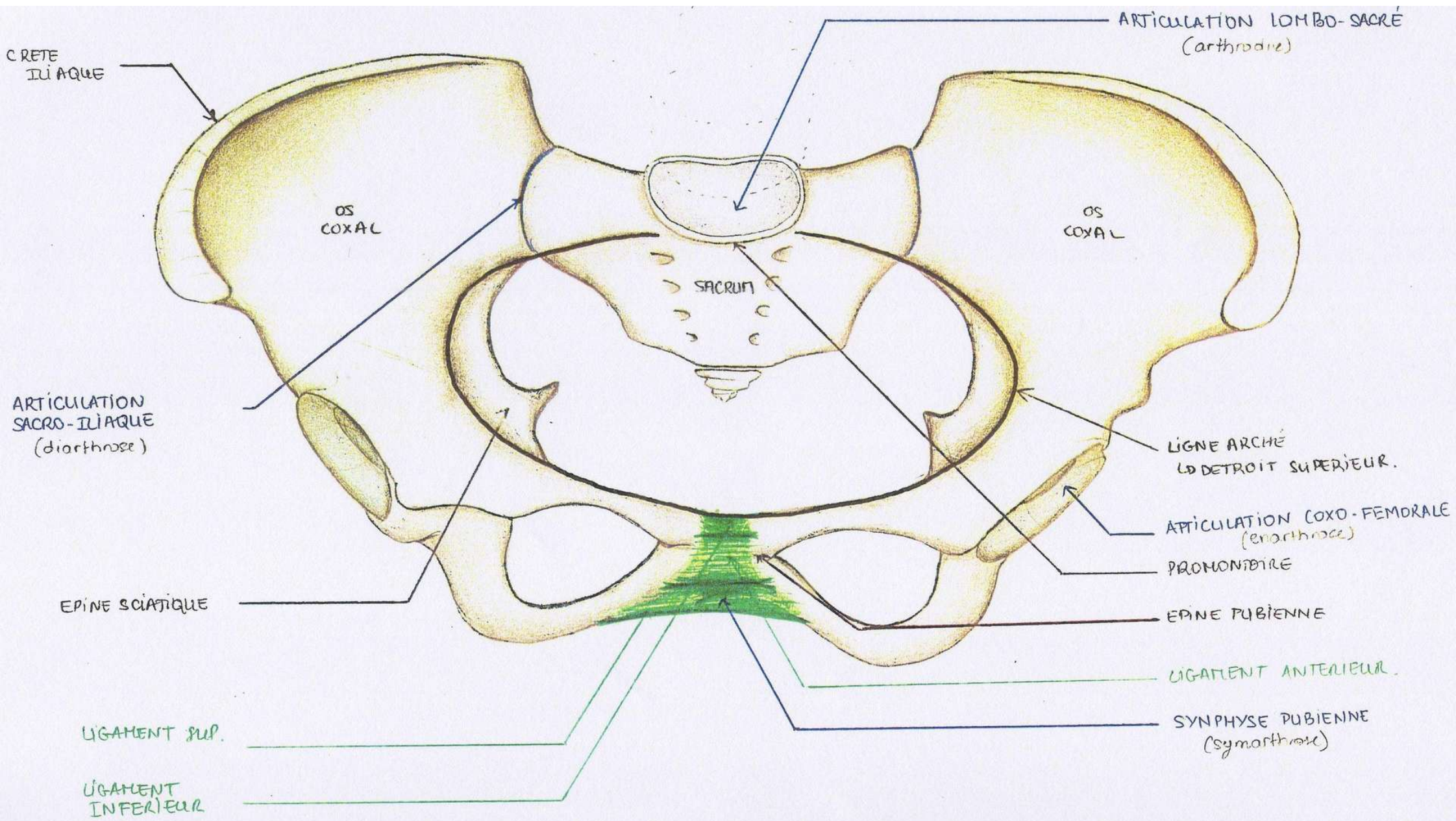

MUSCLE MOYEN FESSIER.

LIGNE GLUTEALE POSTERIEUR
Courbe

EPINE ILIAQUE POSTERO-
SUPERIEUR
(palpable)

MUSCLE GRAND FESSIER.

EPINE ILIAQUE POSTERO-
INFERIEUR

LOTYLE COXAL / acetabulum

GRANDE ECHANCRURE SCIATIQUE

EPINE SCIATIQUE

BRANCHE OSSEUSE ILIO-
ISCHIATIQUE

MUSCLES ISCHIO-JAMBIERS

PETITE ECHANCRURE SCIATIQUE

TUBEROSITE ISCHIATIQUE

BRANCHE OSSEUSE ISCHIO-
PUBIENNE



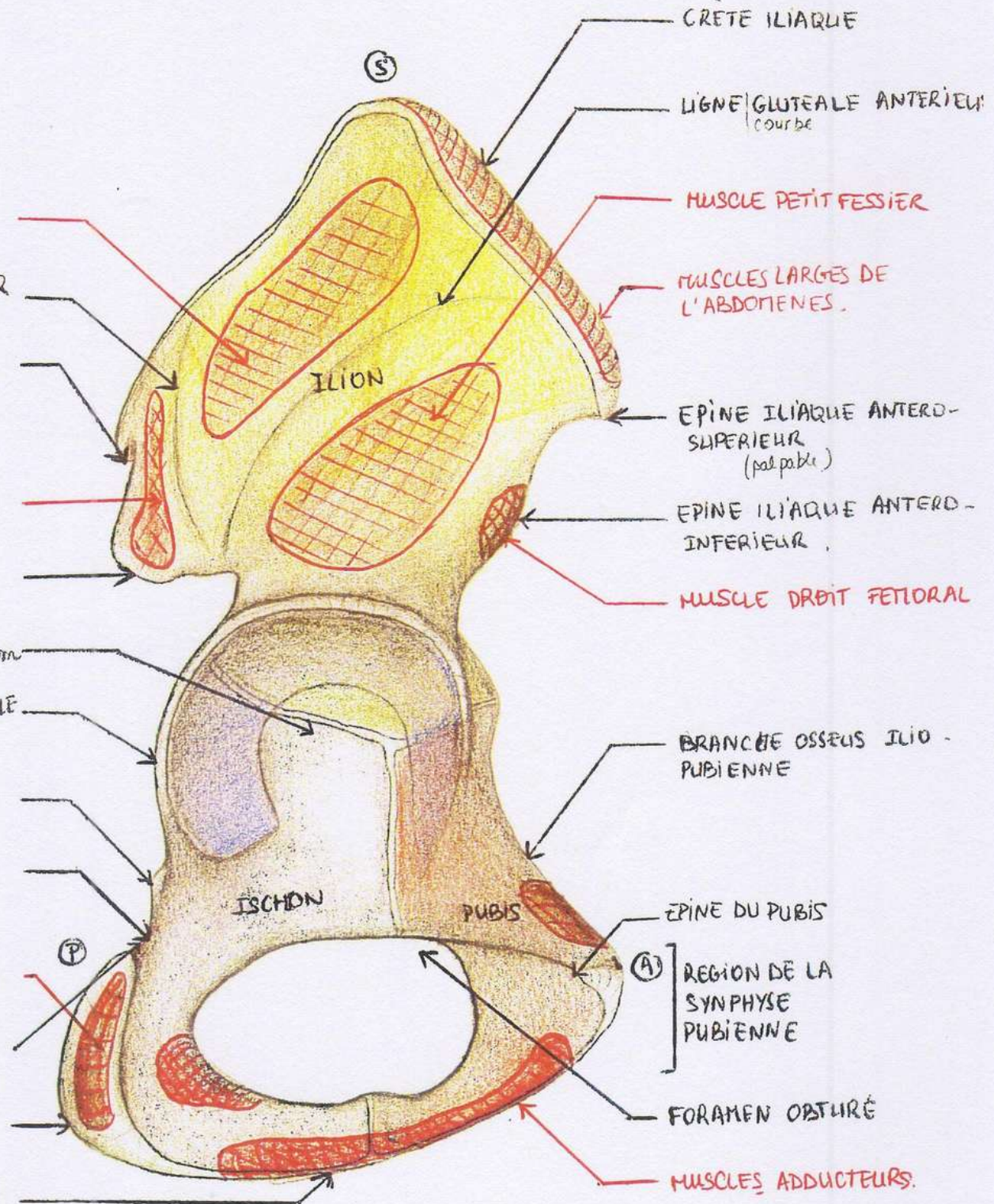

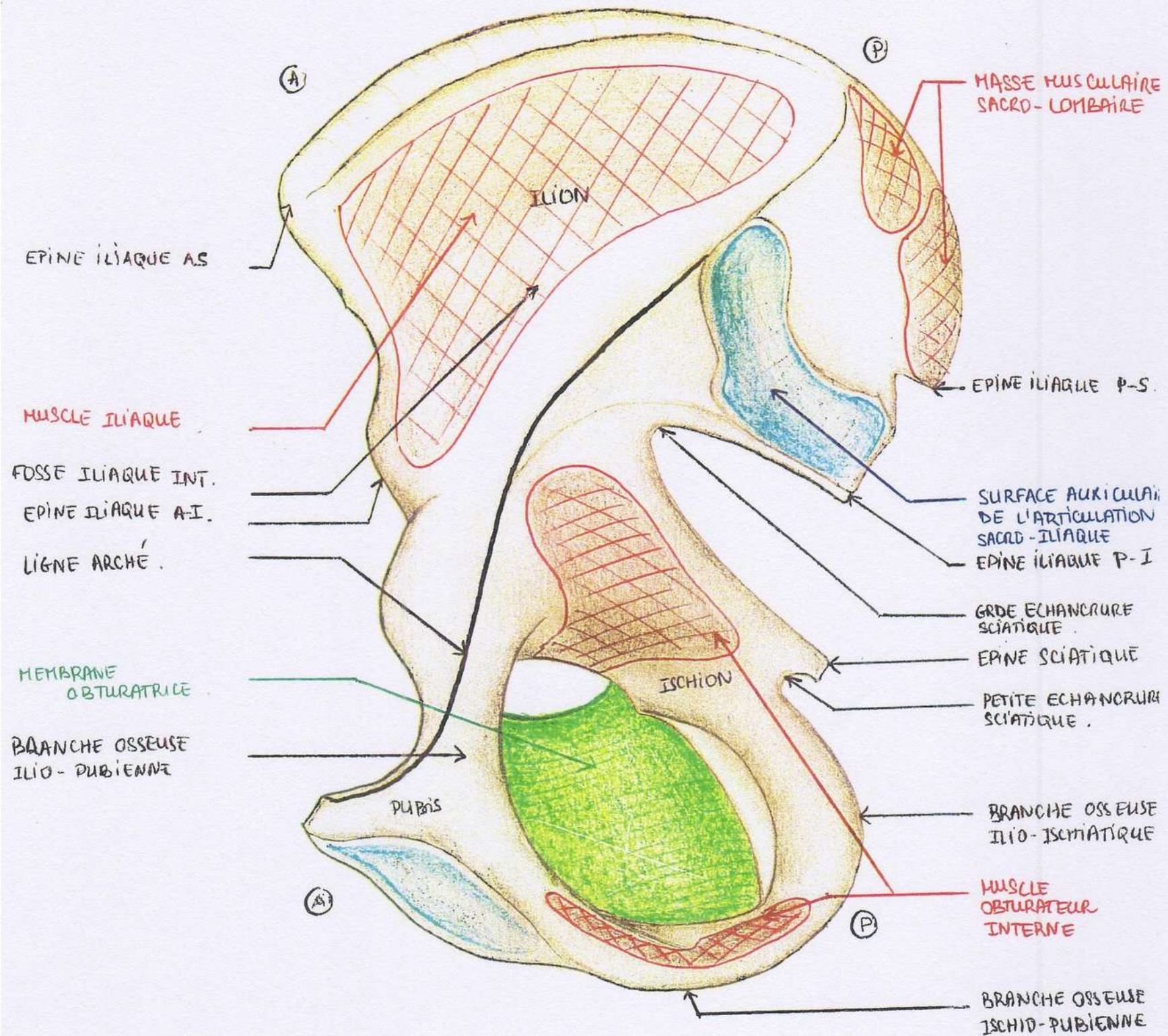

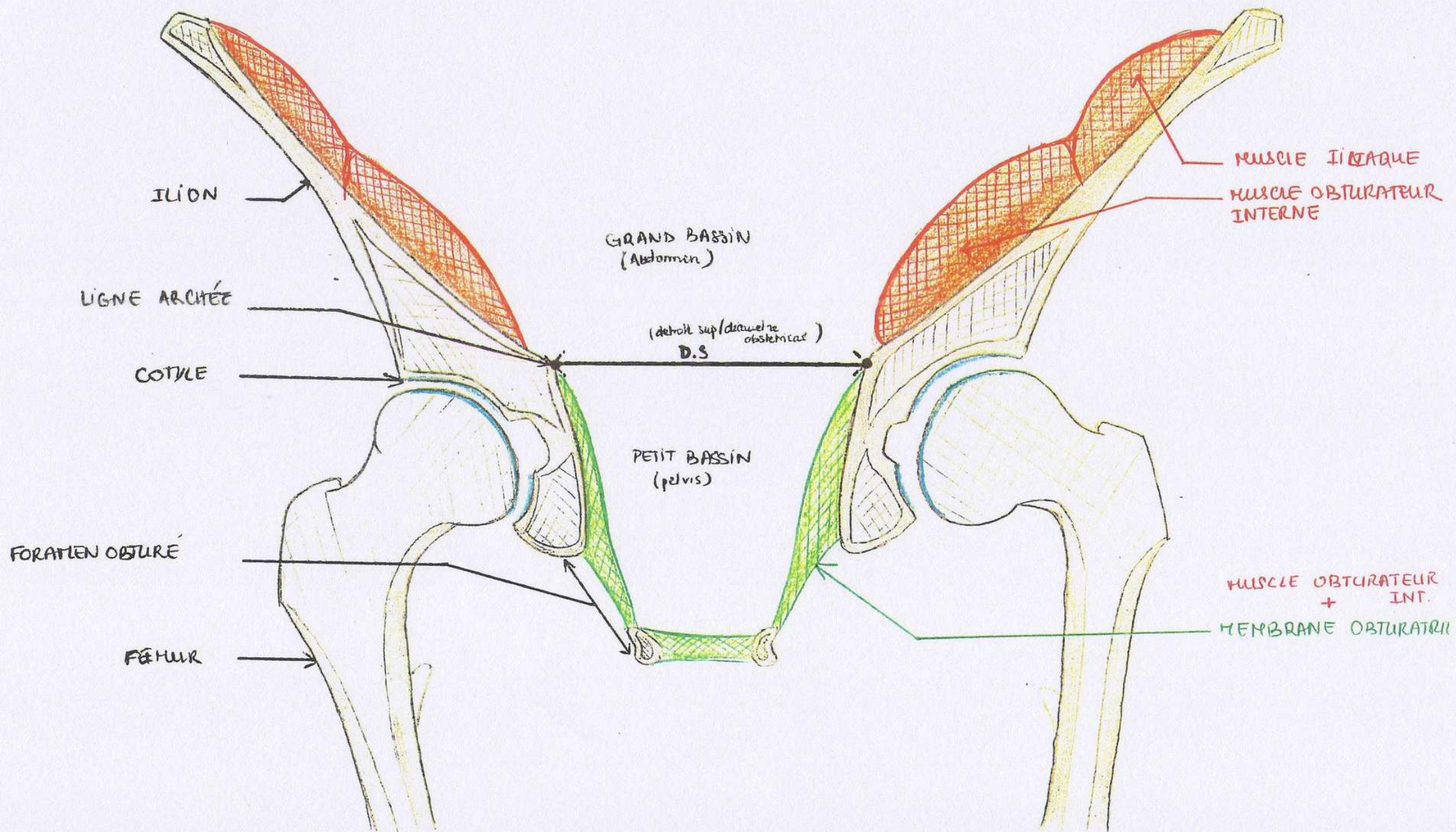

BASSIN OSSEUX. ★★★★★

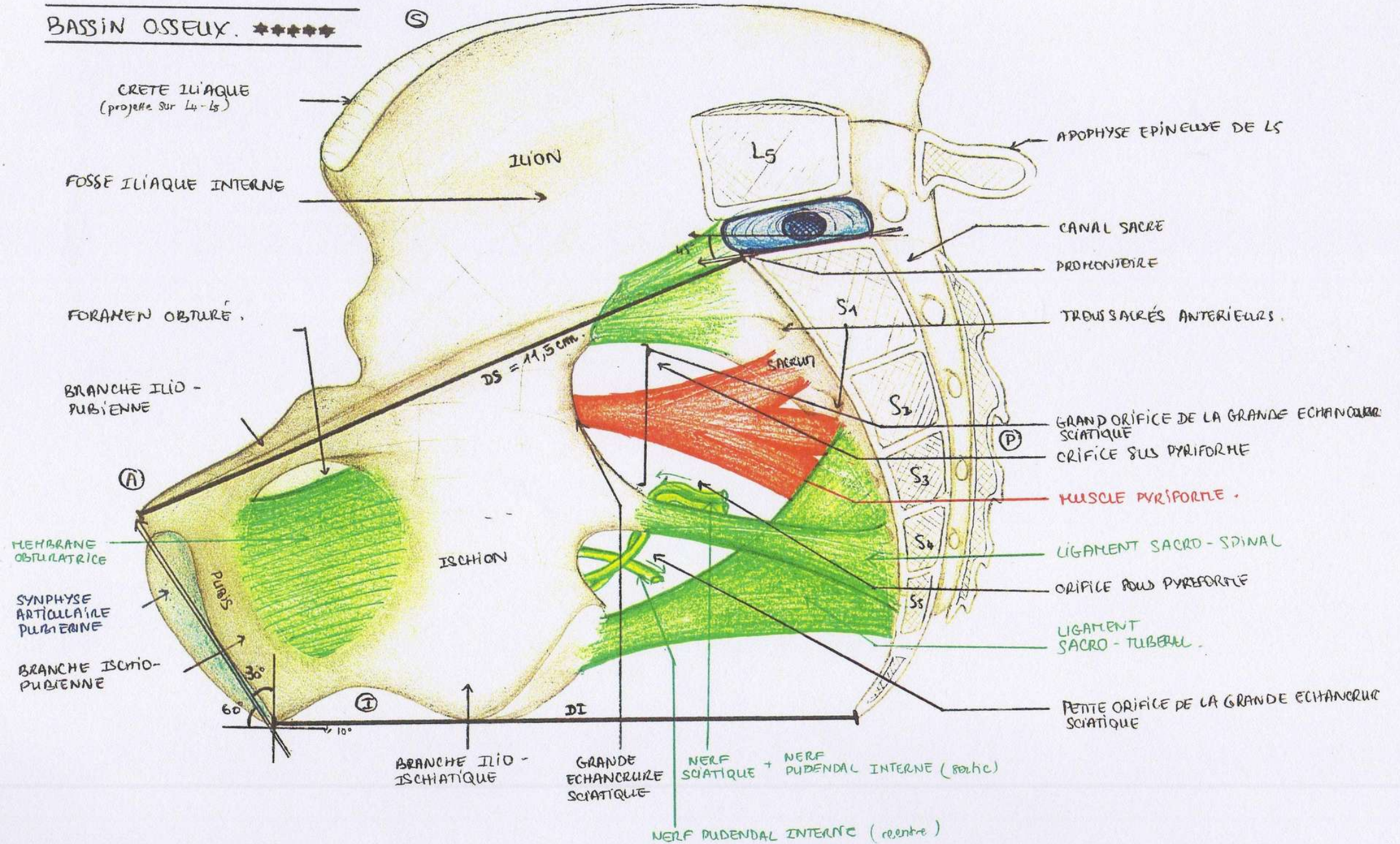

LE BASSIN : coupe scanner





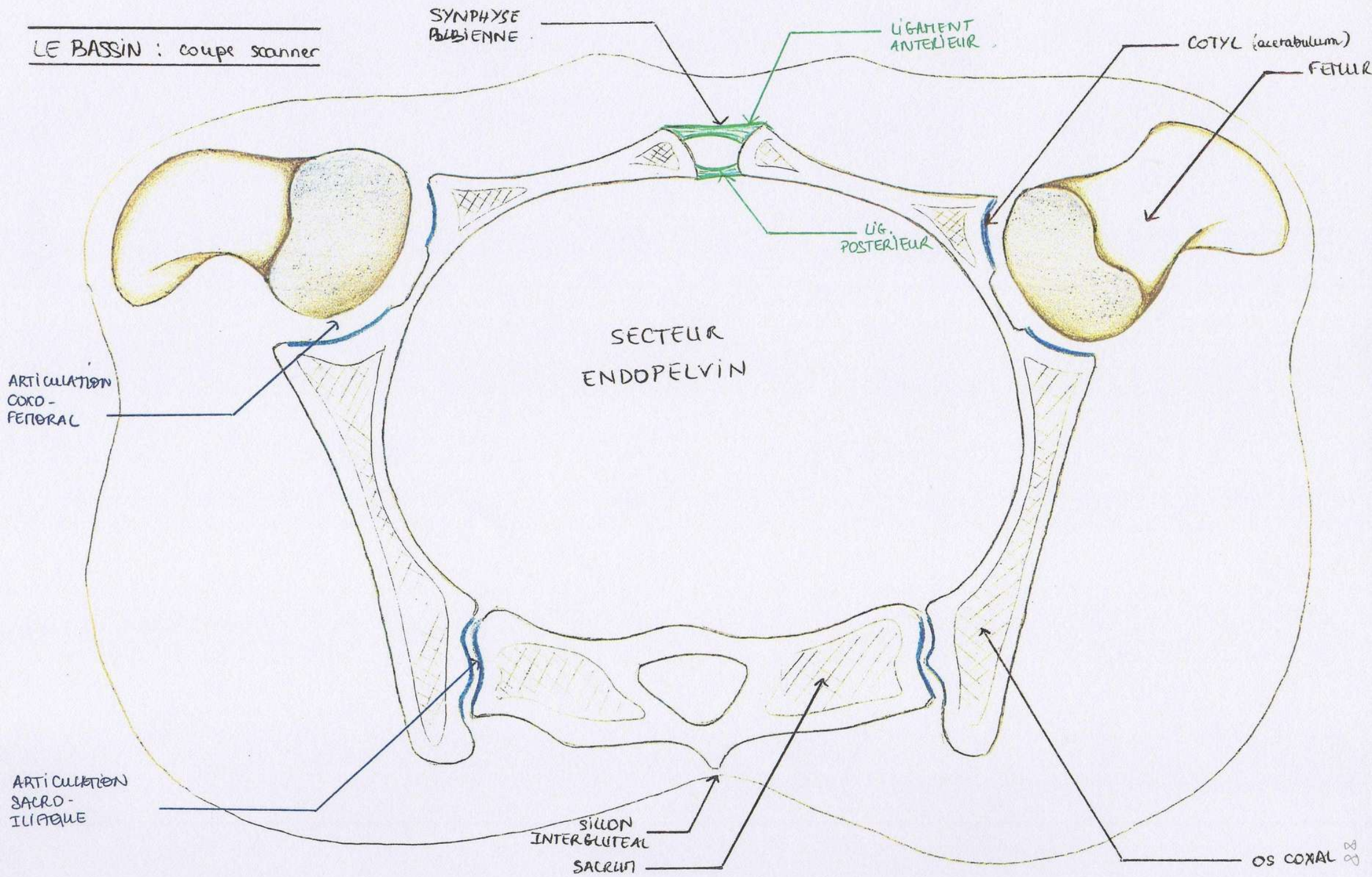

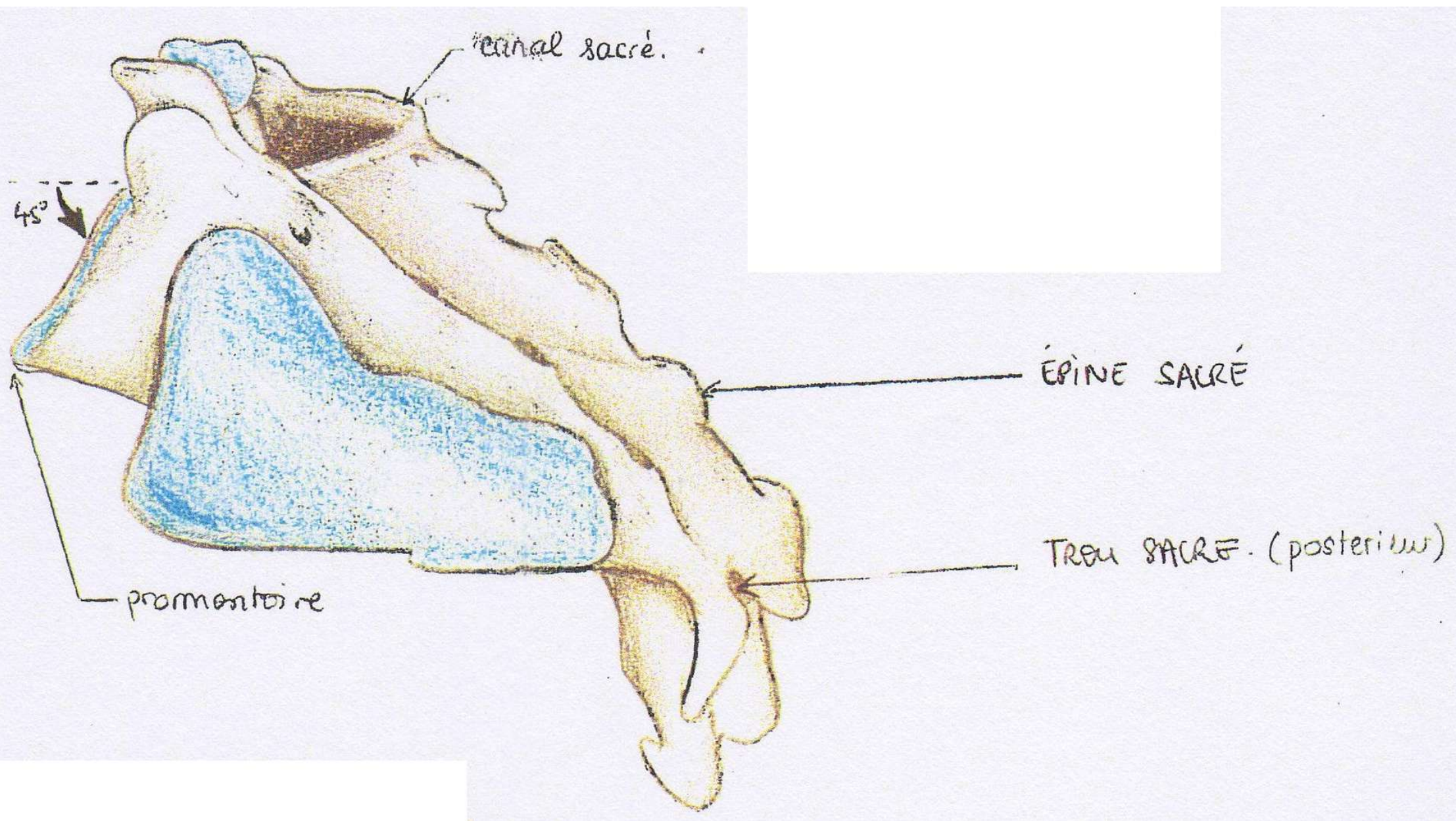

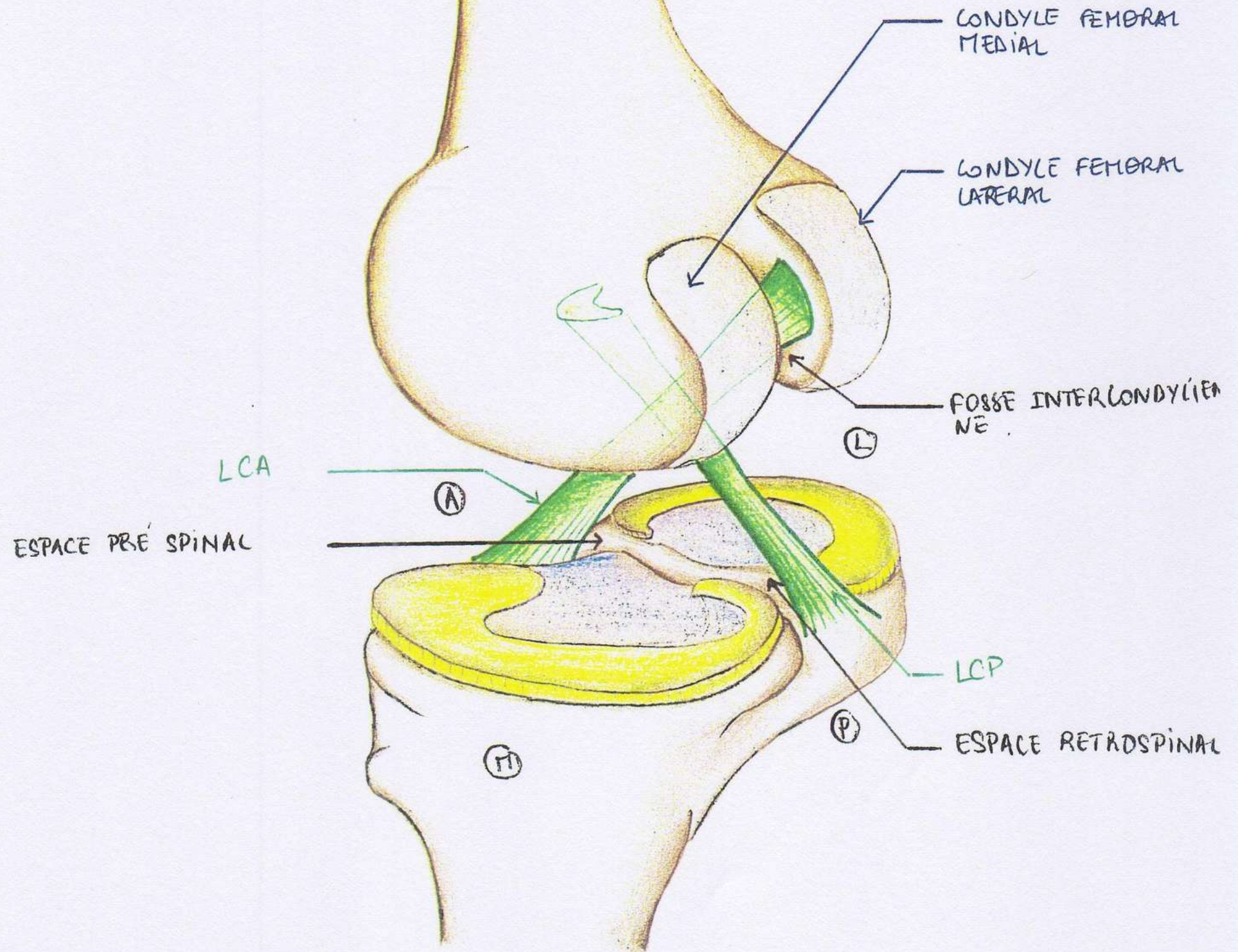

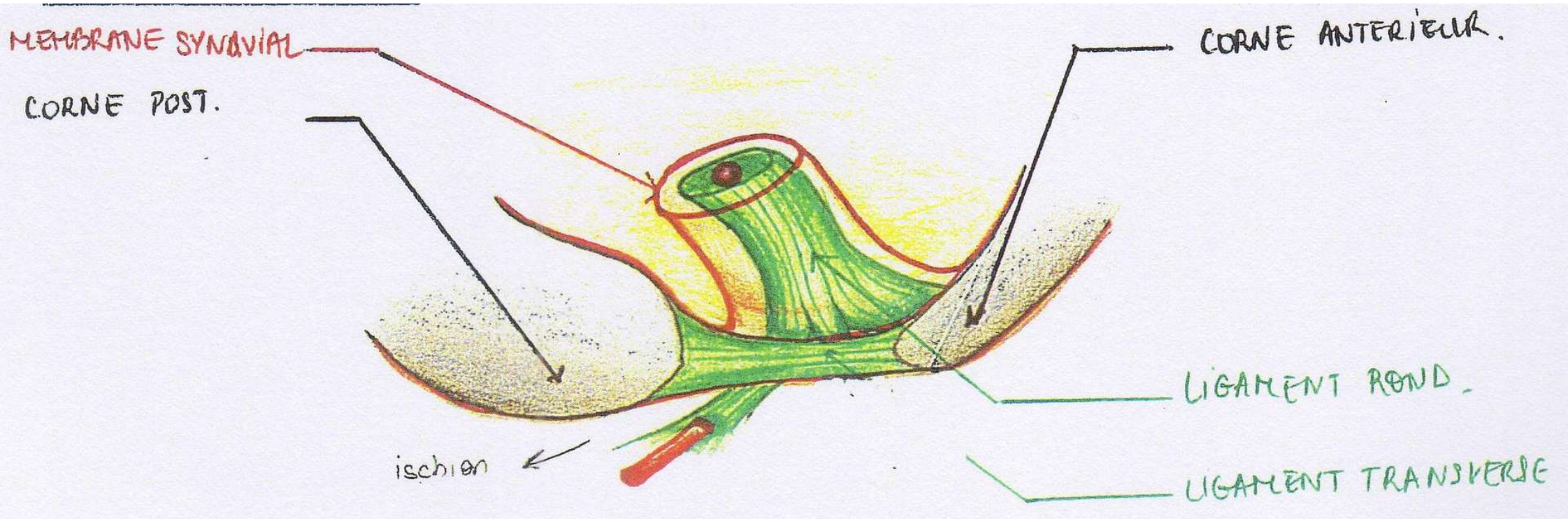

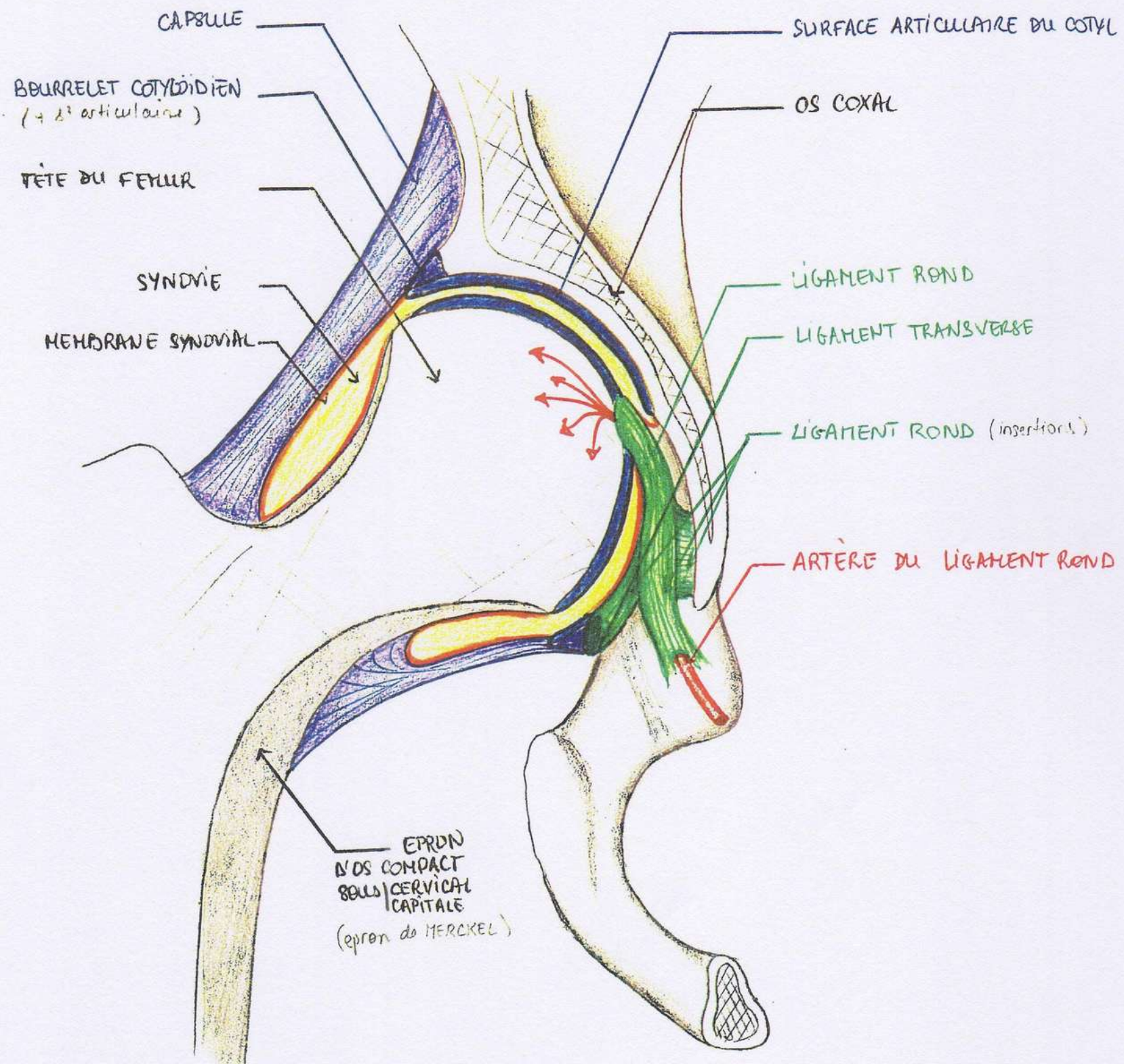

LE CALCANEUS

• vue latérale



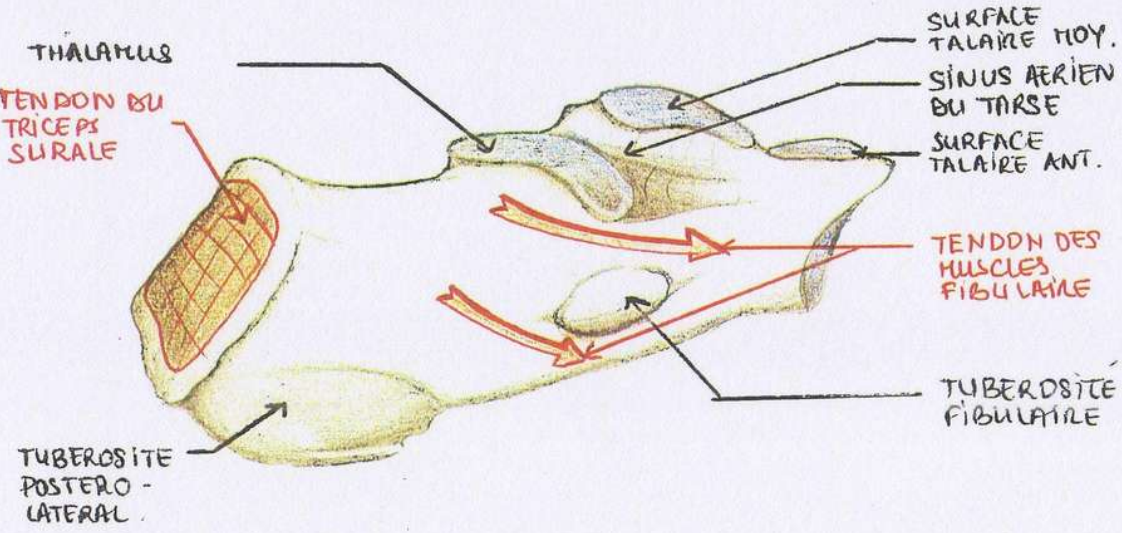

• vue médiale

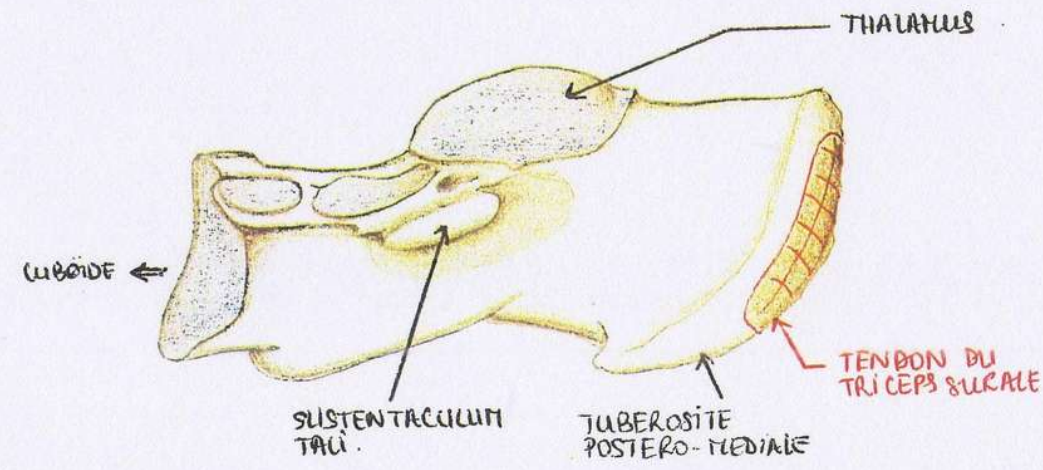

• vue supérieur

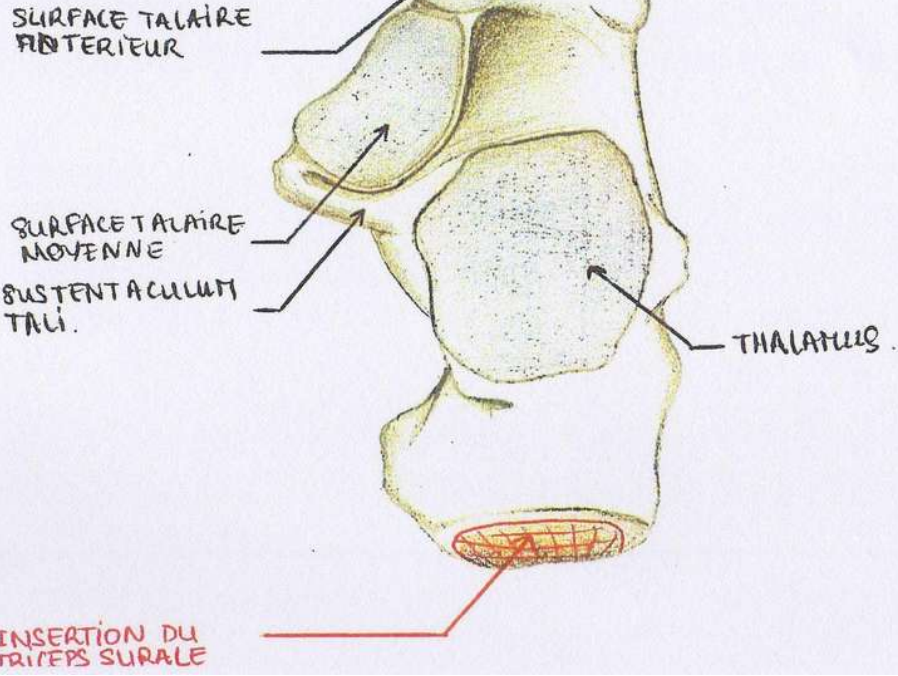

• vue postérieur









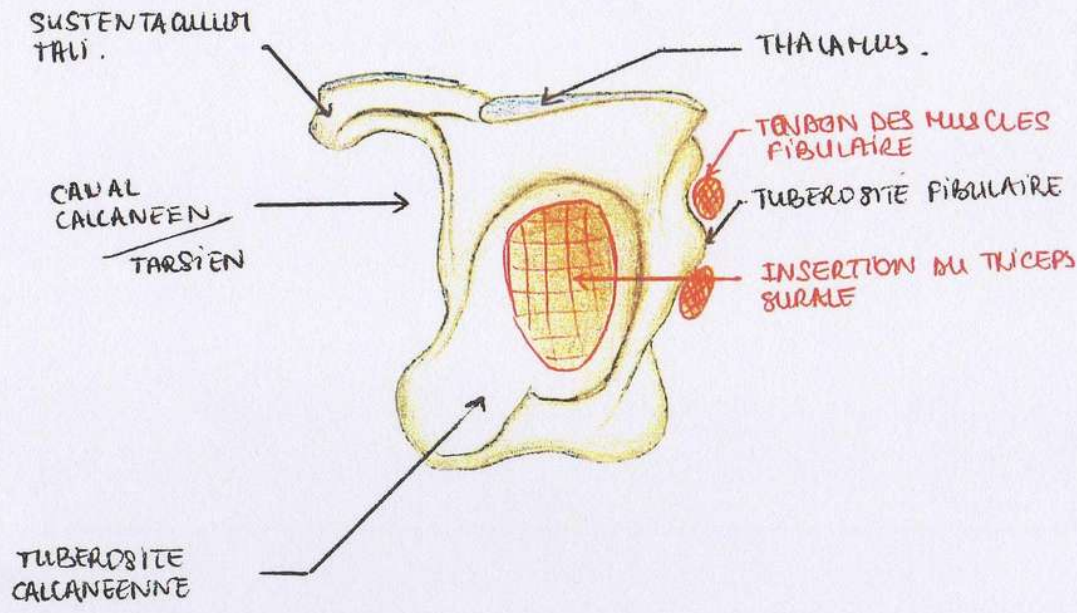

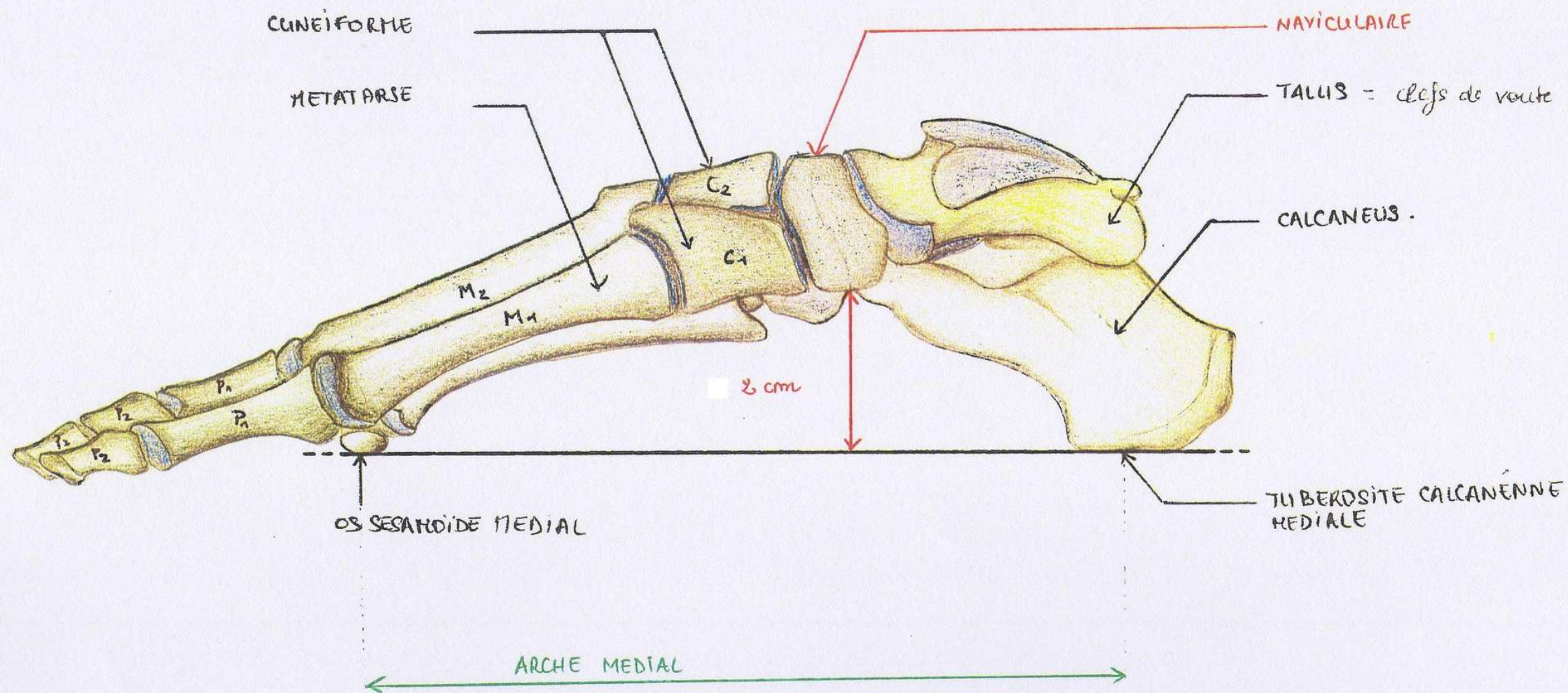

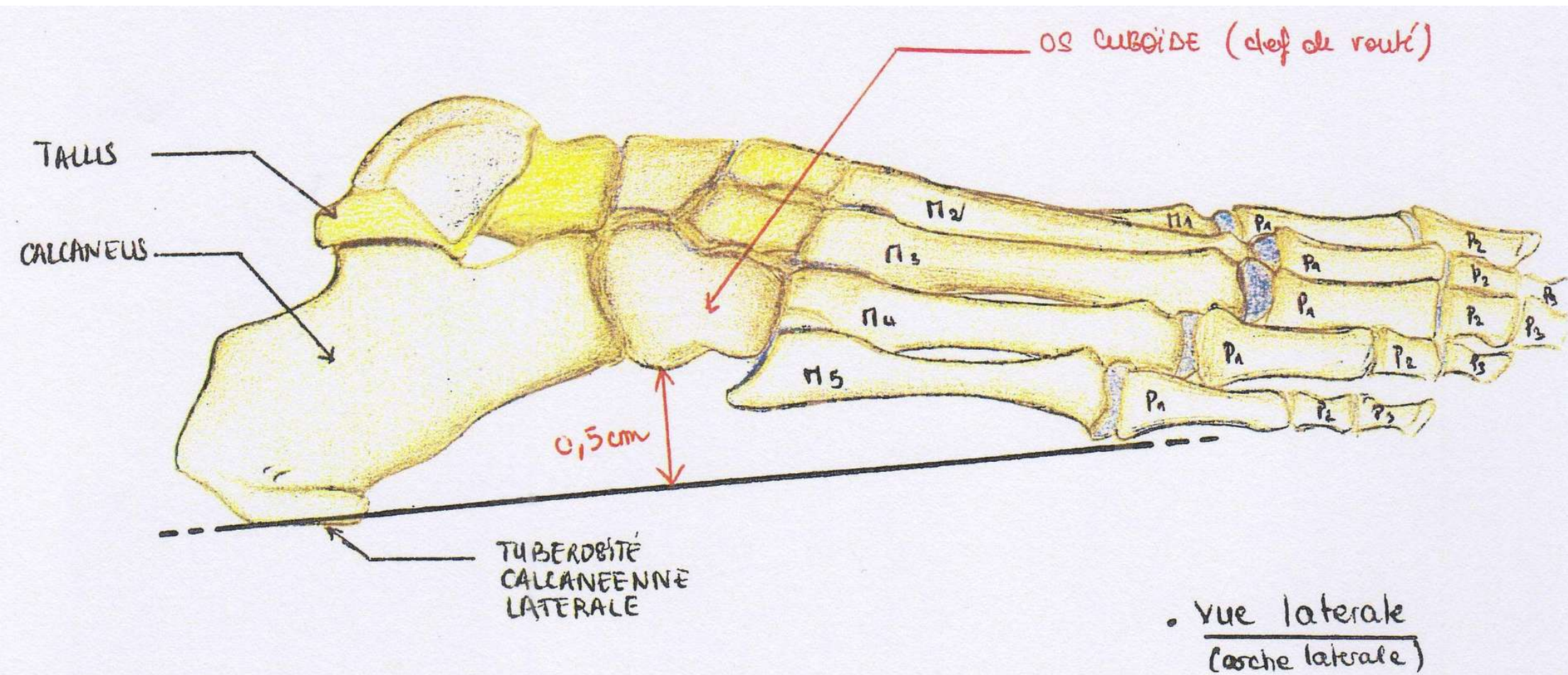

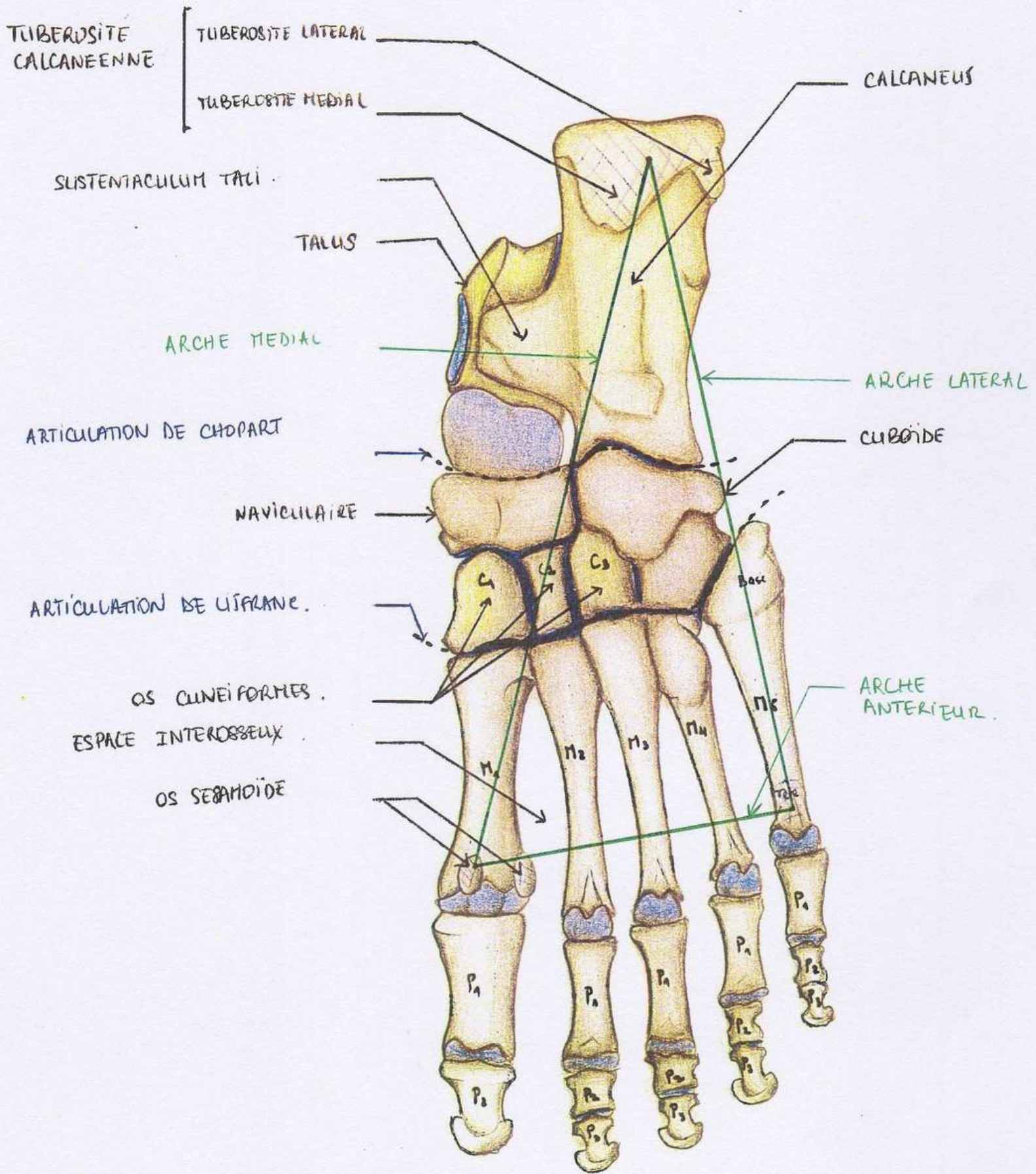

CRÉISSANT
ACETABULAIRE

BOURRELET
COTYLOÏDIEN

FOND DU
CRÉISSANT

EPINE
ISHIATIQUE

CORNE POST.
DU CRÉISSANT

SOURCIL DU
COTYL.

TOIT DU COTYL.

CORNE ANTERIEUR
DU CRÉISSANT

LIGAMENT TRANSVERSAL
DE L'ACETABULUM.
(+ bourlet + S^2 ostéal?)



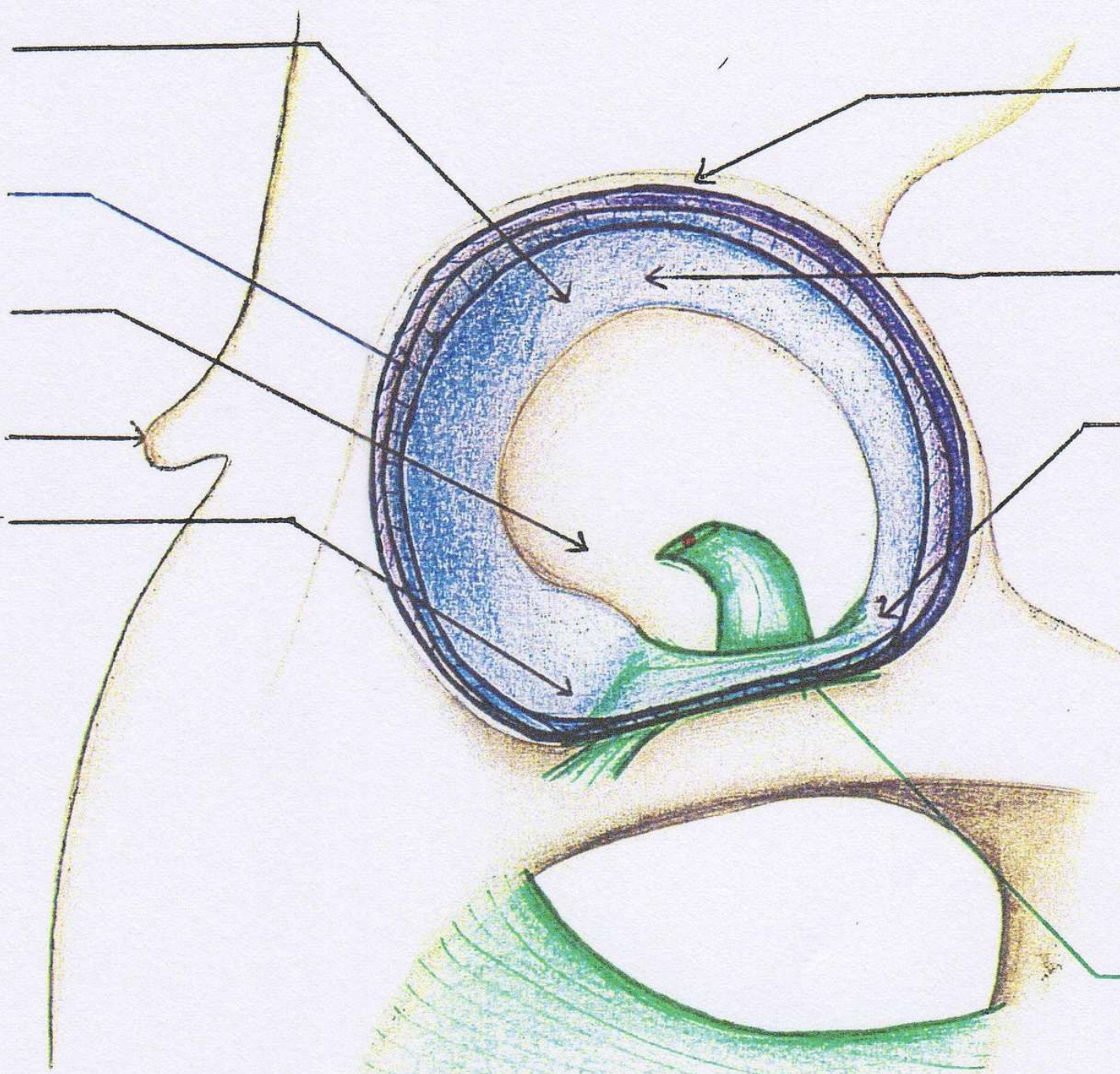

MUSCLES PELVI-
TROCHANTERIEN.

GRAND TROCHANTER

MUSCLES FESSIERS

SURFACE ARTICULAIRE (tête)

COL ANATOMIQUE

PETIT TROCHANTE

INSERTION DU MUSCLE PSOAS-ILIAQUE

LIGNE INTERTROCHANTERIENNE ANTERIEUR

MUSCLE
VASTE INTERMEDIAIRE



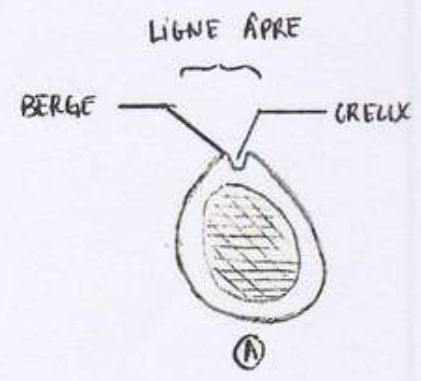

FOSSETTE | PATELLAIRE
sus-trochléenne

APOPHYE / TUBEROSITE DU GRAND ADDUCTEUR.

EPICONDYLE MEDIAL

JOUE MEDIALE

JOUE LATERALE

TROCHLEE FEMORALE

EPICONDYLE LATERAL

LA TÊTE FÉMORALE

• vue antérieure



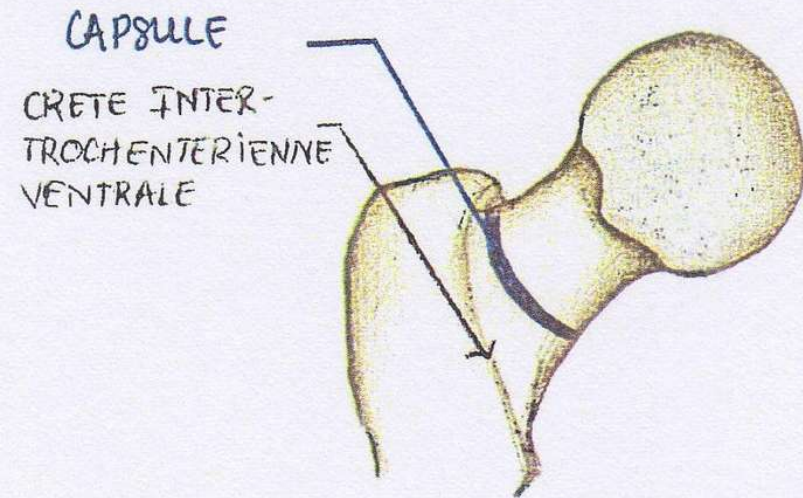

• vue postérieure



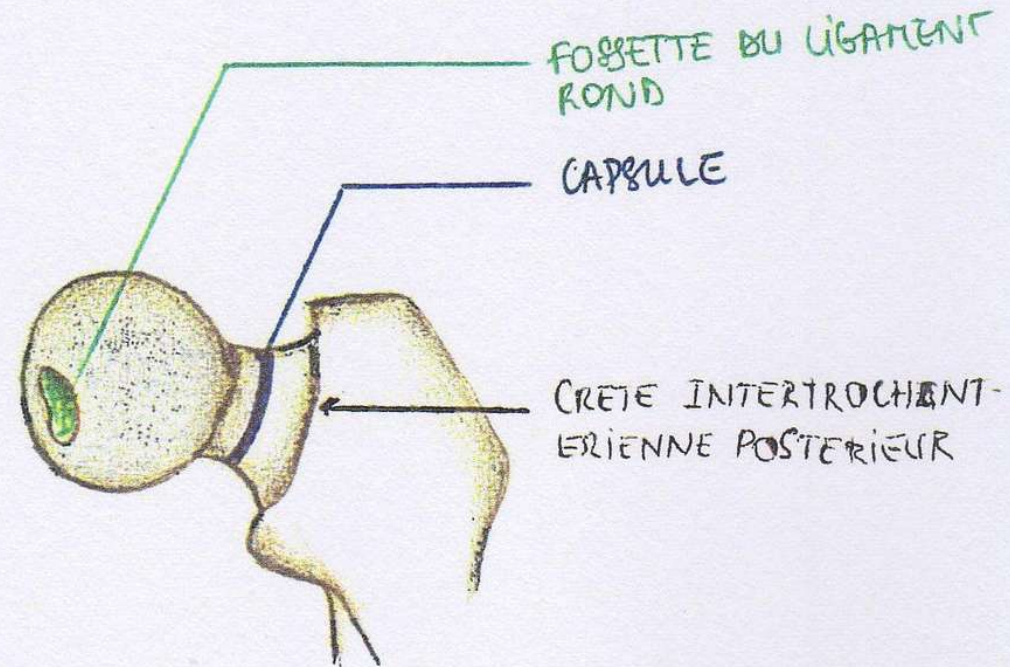

③



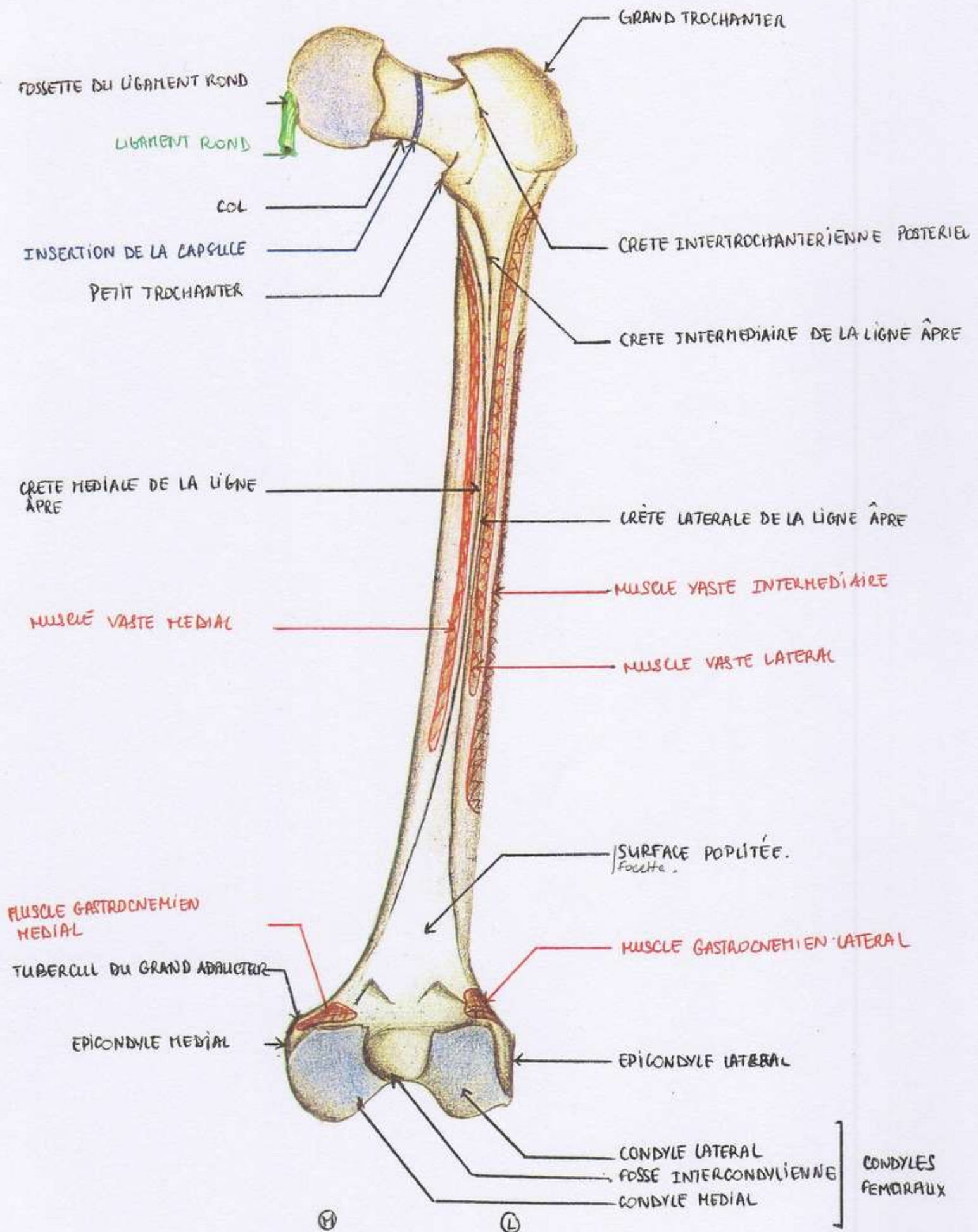

①



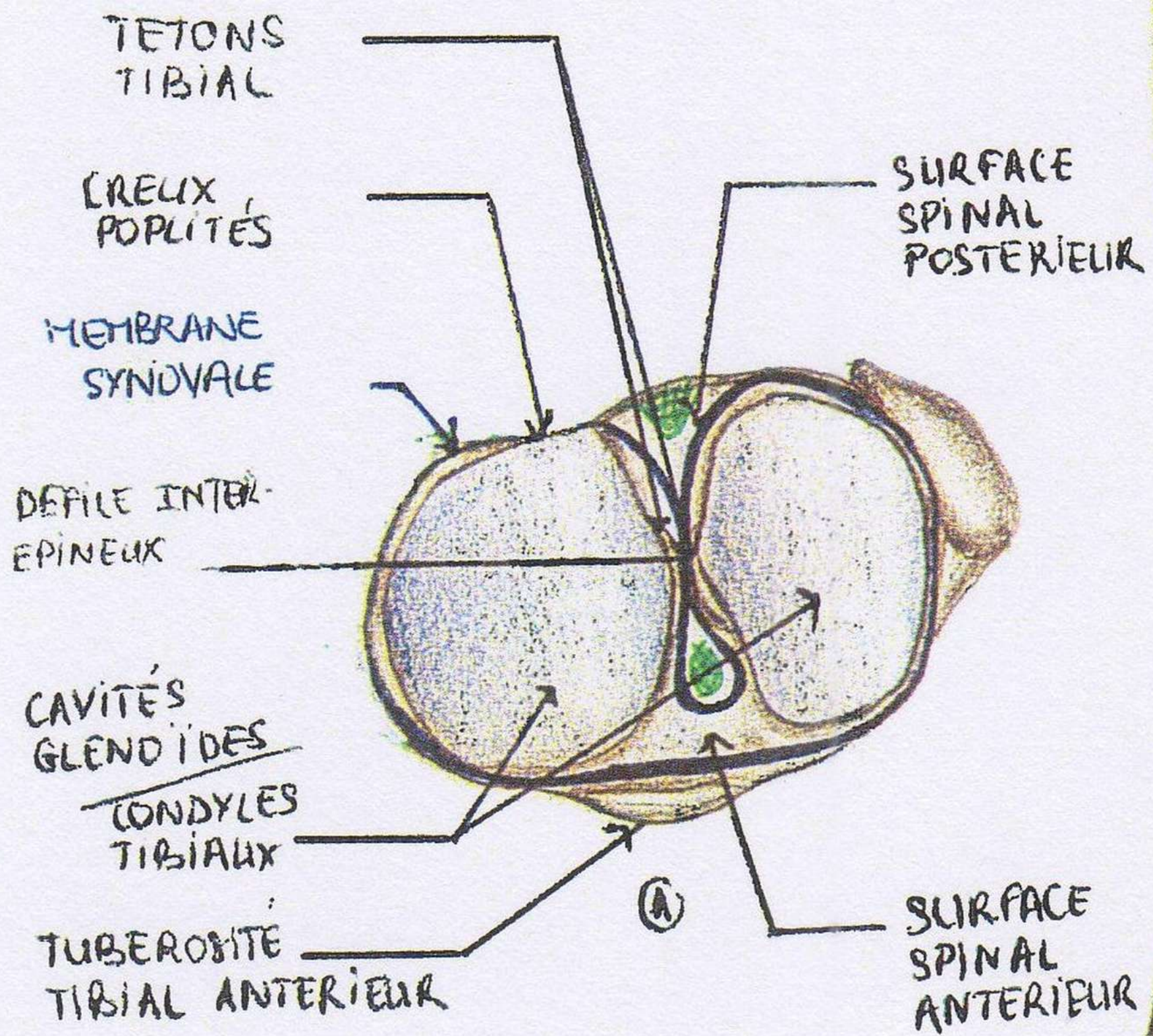

TETONS
TIBIAL

CREUX
POPLITE

MEMBRANE
SYNOVALE

DEFILE INTER-
EPINEUX

CAVITES
GLENODIDES

CONDYLES
TIBIAUX

TUBEROSITE
TIBIAL ANTERIEUR

SURFACE
SPINAL
POSTERIEUR

SURFACE
SPINAL
ANTERIEUR



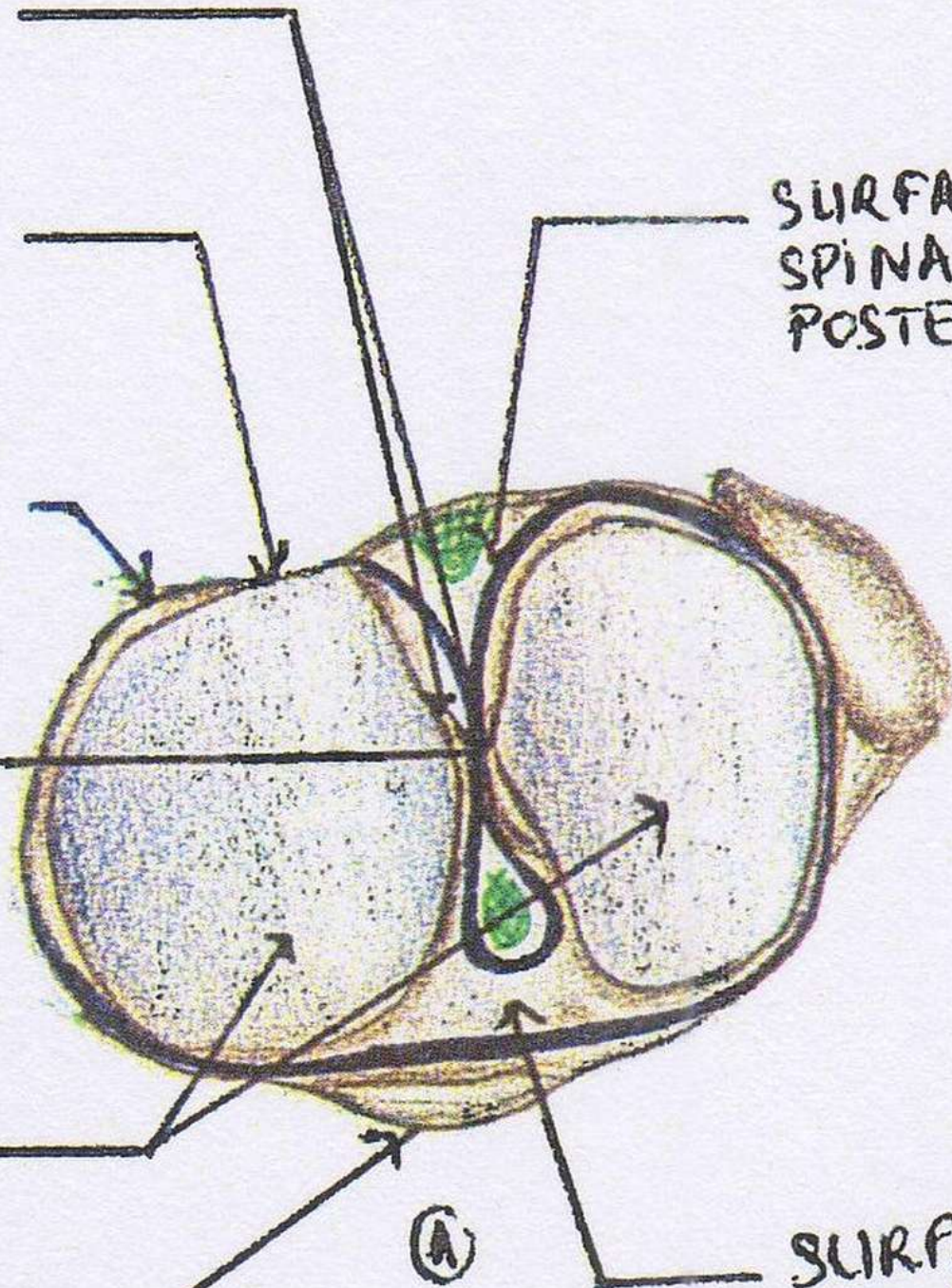

• vue antérieur (fémur)

CAPSULE



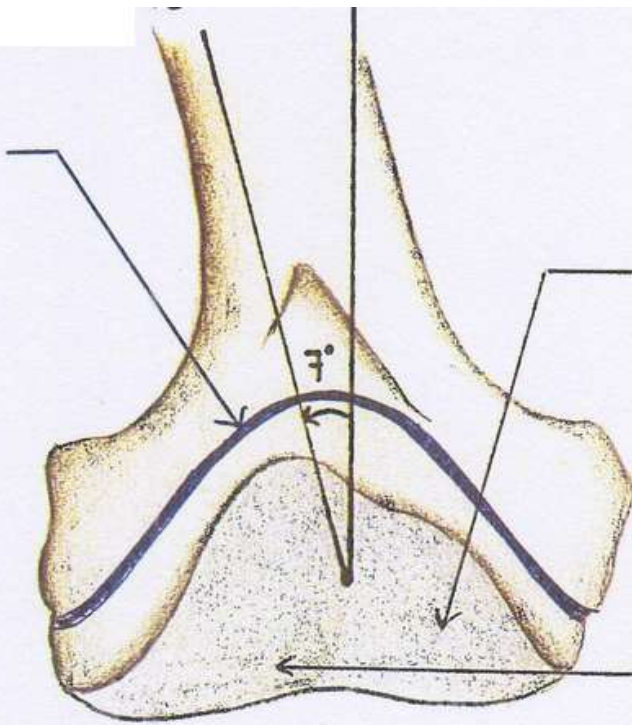

JOUE MEDIALE

TROCHLÉE
FÉMORALE
(x1)

JOUE LATÉRALE

• vue inférieure (fémur)

PATELLA

FOSSETTES
INTER-
TROCHLEO-
CONDILIENNE

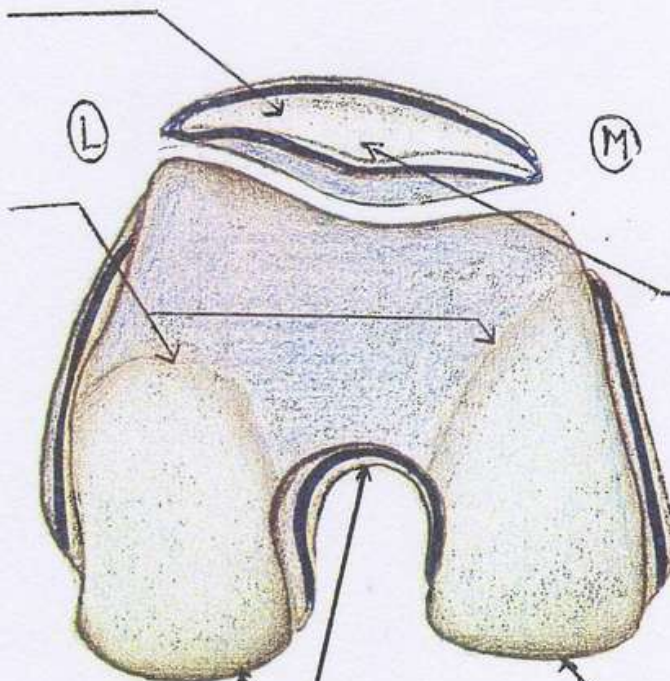

APEX (extradiculaire)

CONDYLE MEDIAL
CONDYLE LATÉRAL

CONDYLE
FÉMORAL
(x2)

FOSSE
INTERCONDYLIENNE

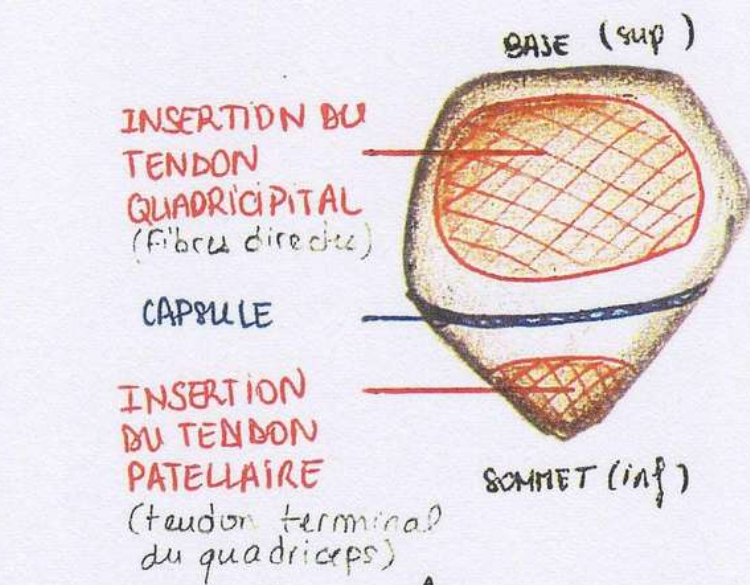

→ movt de la jambe vers la cuisse

• vue médiale / latérale



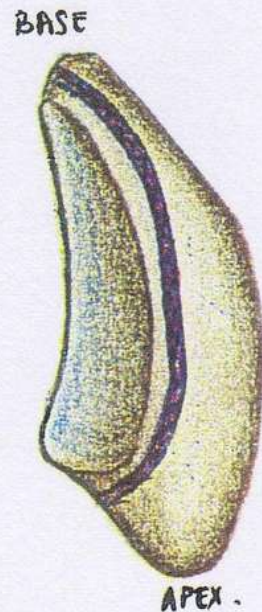

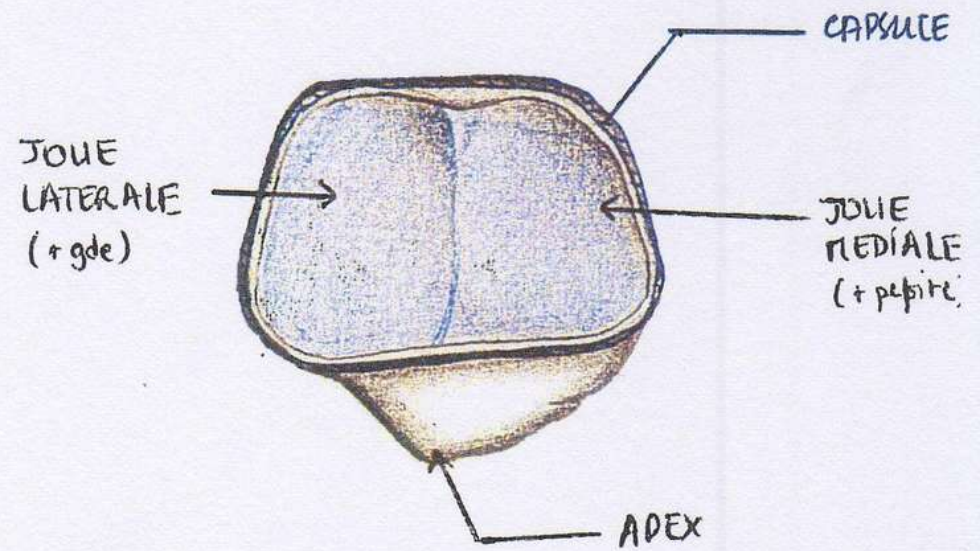

• vue supérieure

FREIN ANTERIEUR
CORNE ANTERIEUR
CONDYLE TIBIAL
MEDIAL (convexe)
CAPSULE
LIGAMENT CROISE
ANTERIEUR
MENISQUE MEDIAL
CORNE POSTERIEUR
LIGAMENT
CROISE
POSTERIEUR



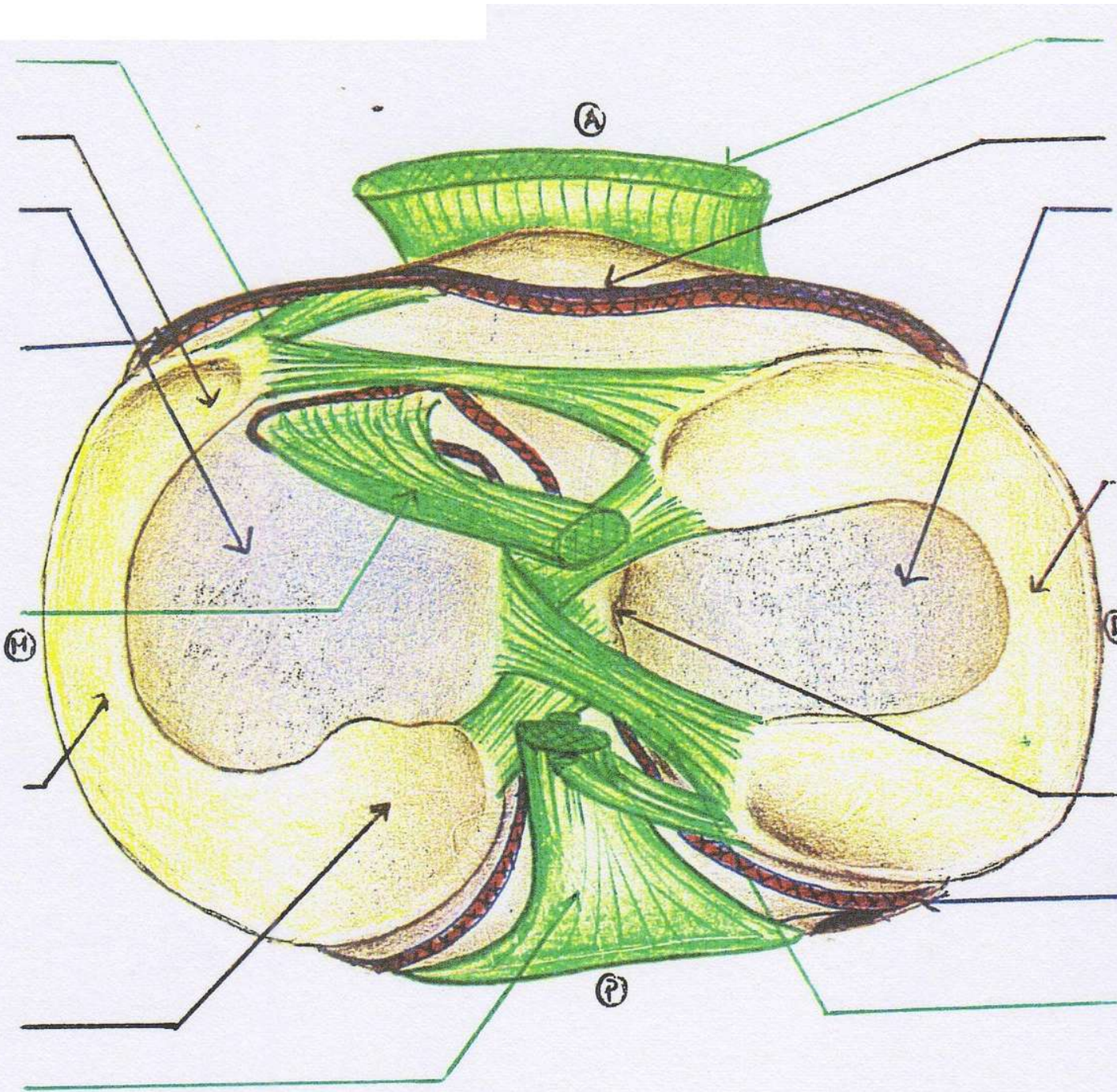

LIGAMENT
PATELLAIRE
TUBÉROSITÉ TIBIALE
ANTÉRIEURE
CONDYLE TIBIAL
LATÉRAL (concave)
MENISQUE LATÉRAL
ÉPÎNE TIBIALE
MEMBRANE SYNOVIALE
FREIN POSTÉRIEUR

ARTÈRE DU CERCLE ARTERIEL PERIARTICULAIRE DU GENOU



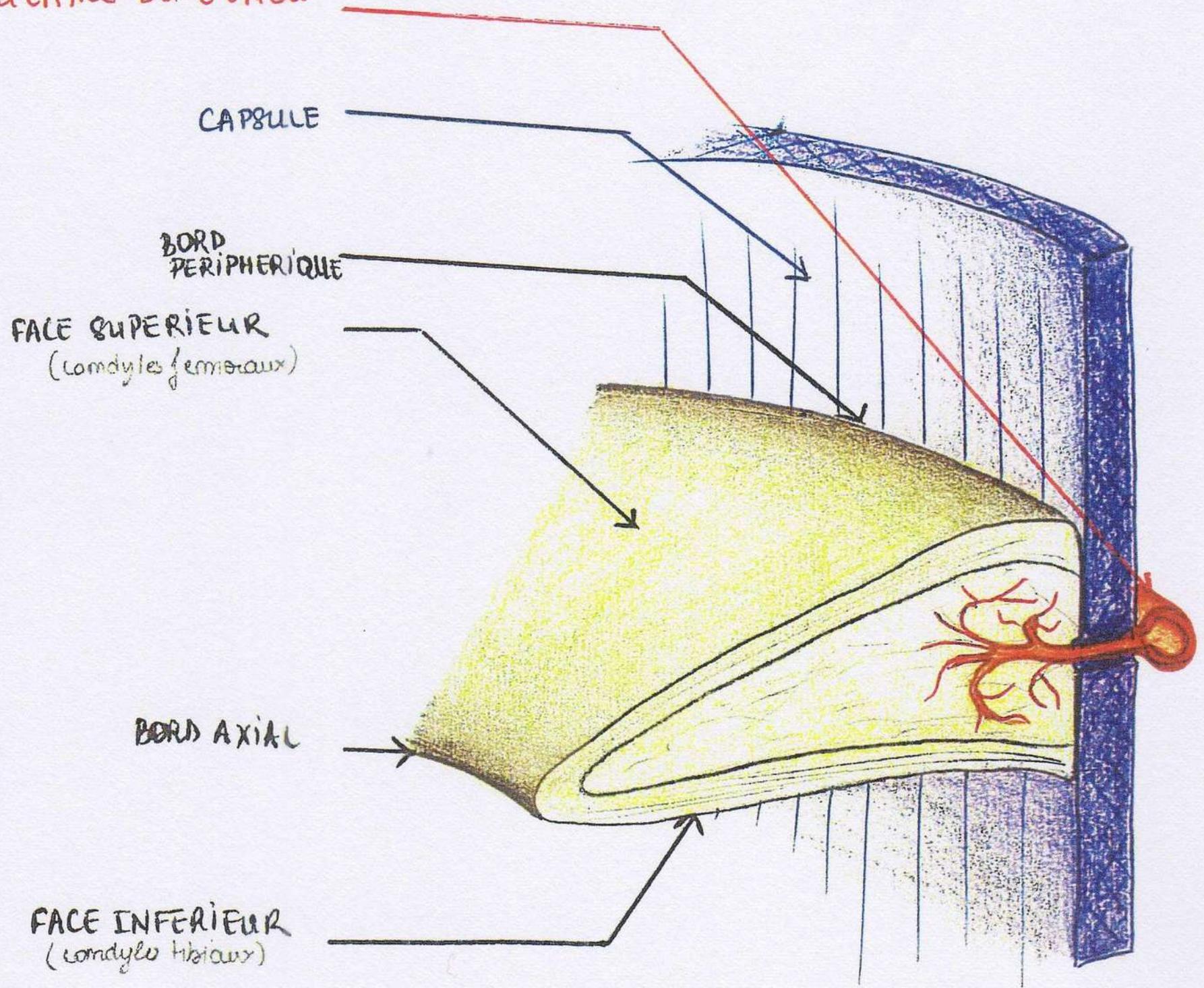

TENDON DU MUSCLE QUADRICEPS.

EXPENSION DIRECT ET CROISÉ DES VASTES

CAPSULE

LIGAMENT COLLATÉRAL TIBIAL.

LIGAMENT COLLATÉRAL FIBULAIRE

LIGAMENT ANTERIEUR DE LA TÊTE
DE LA FIBULA

MEMBRANE INTEROSSEUSE

TENDON PATELLAIRE

TUBÉROSITÉ
TIBIALE ANTERIEURE

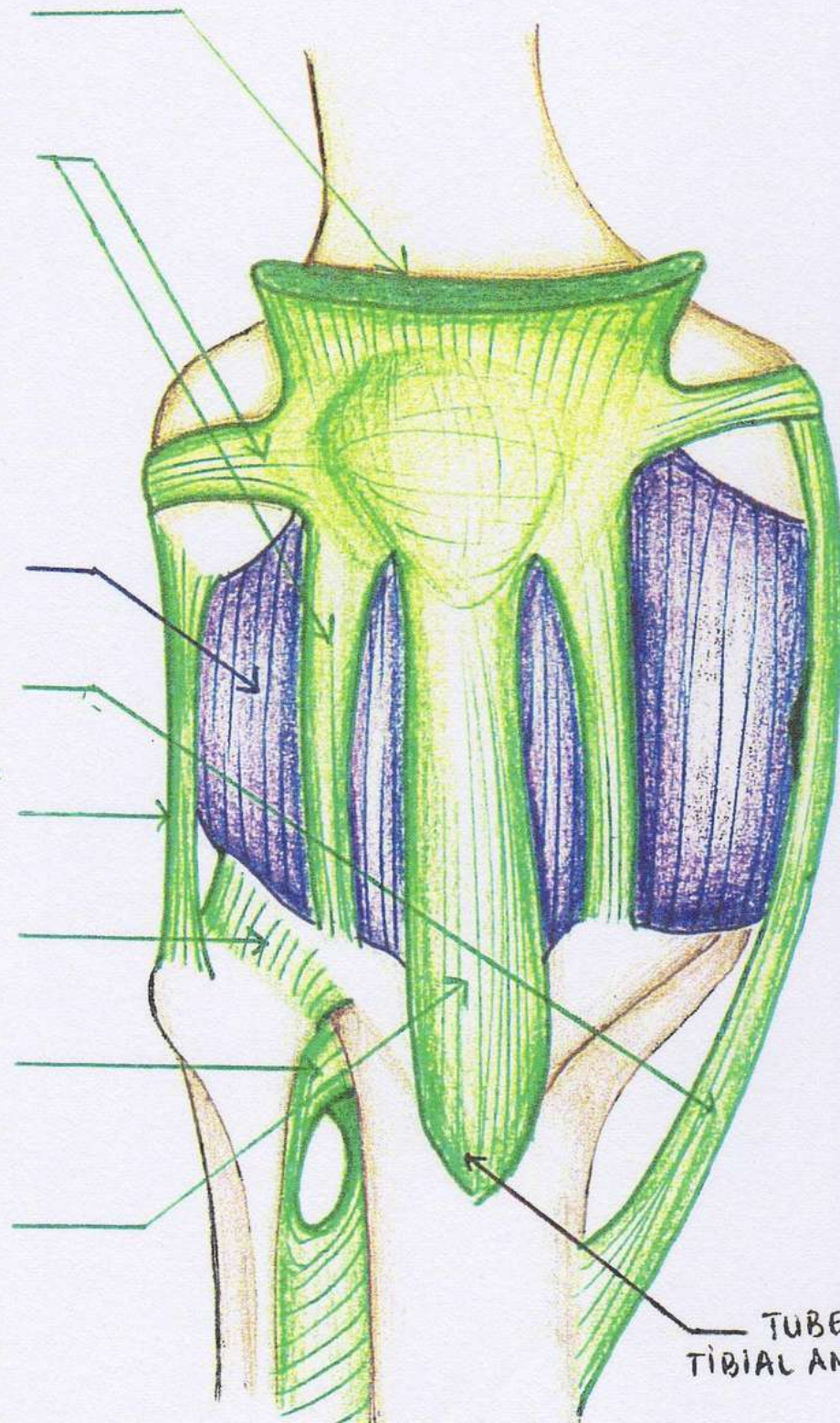

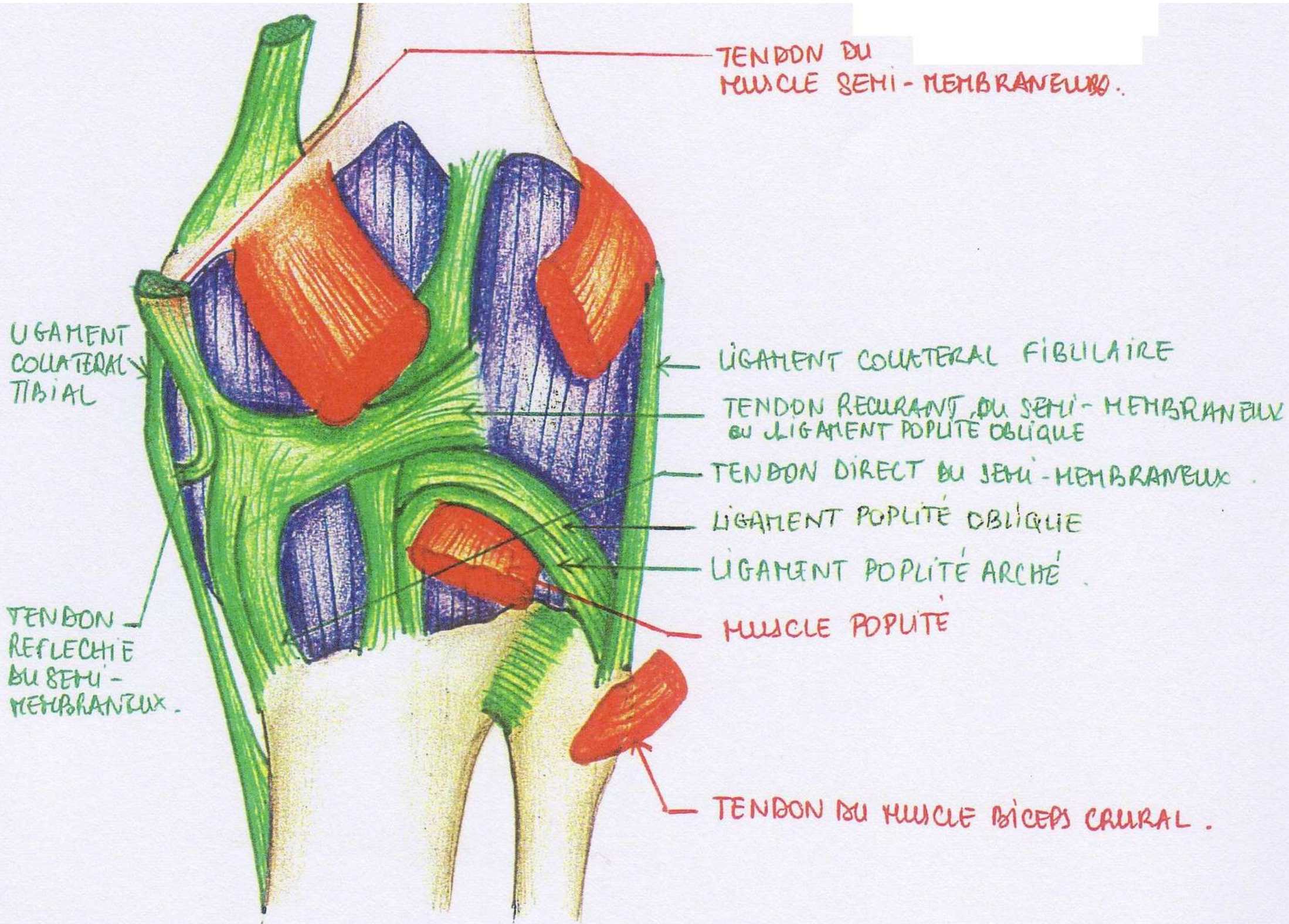

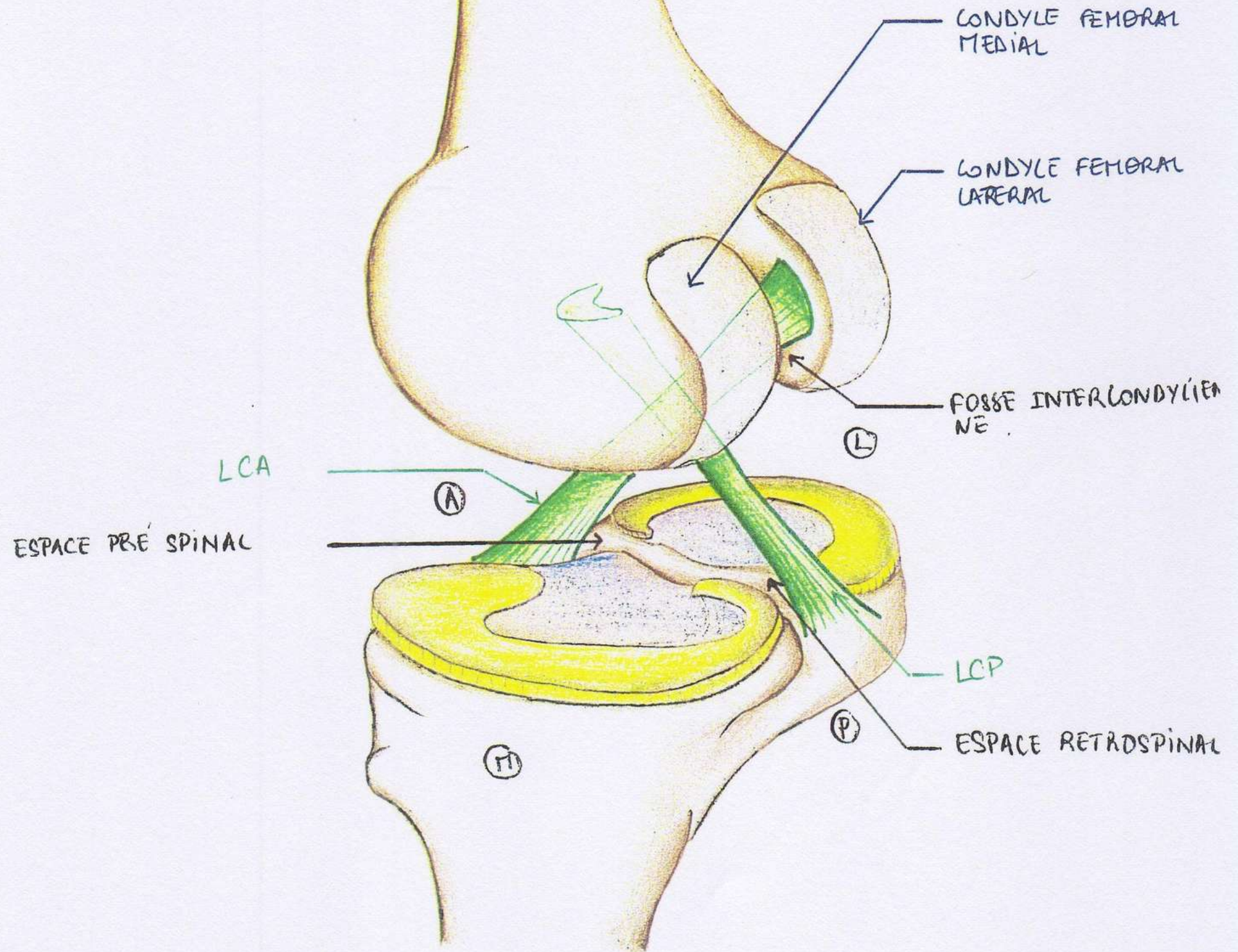

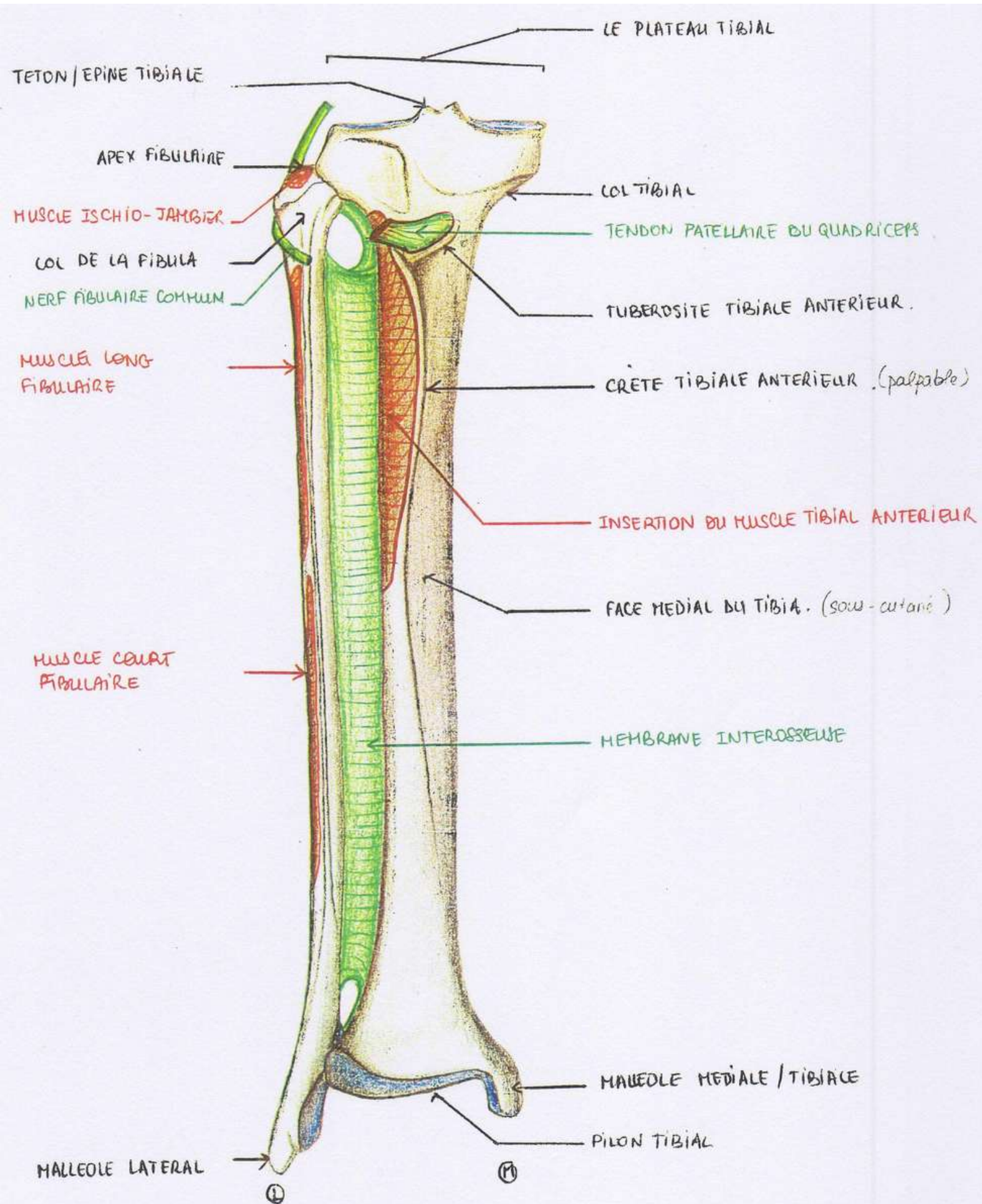

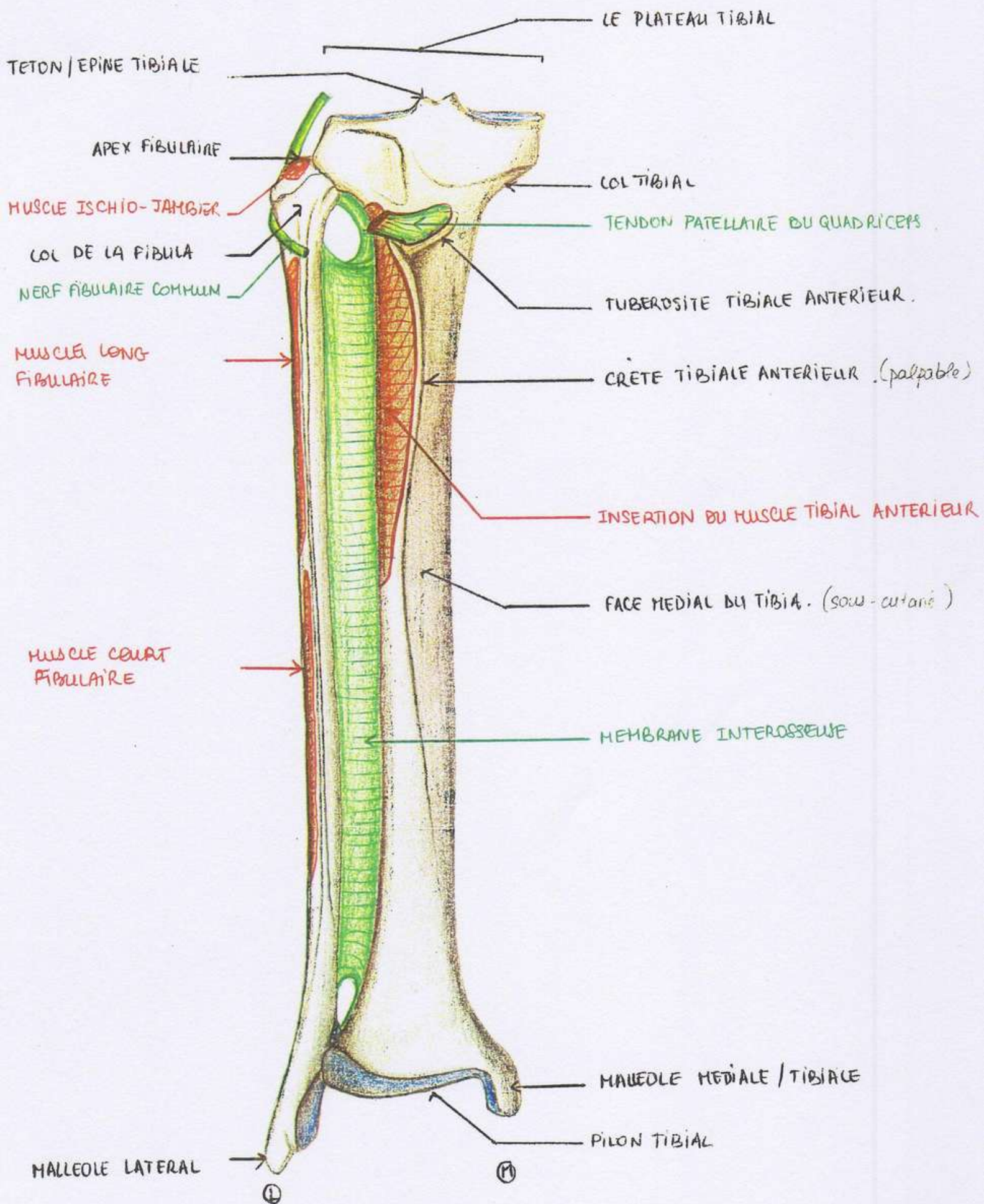

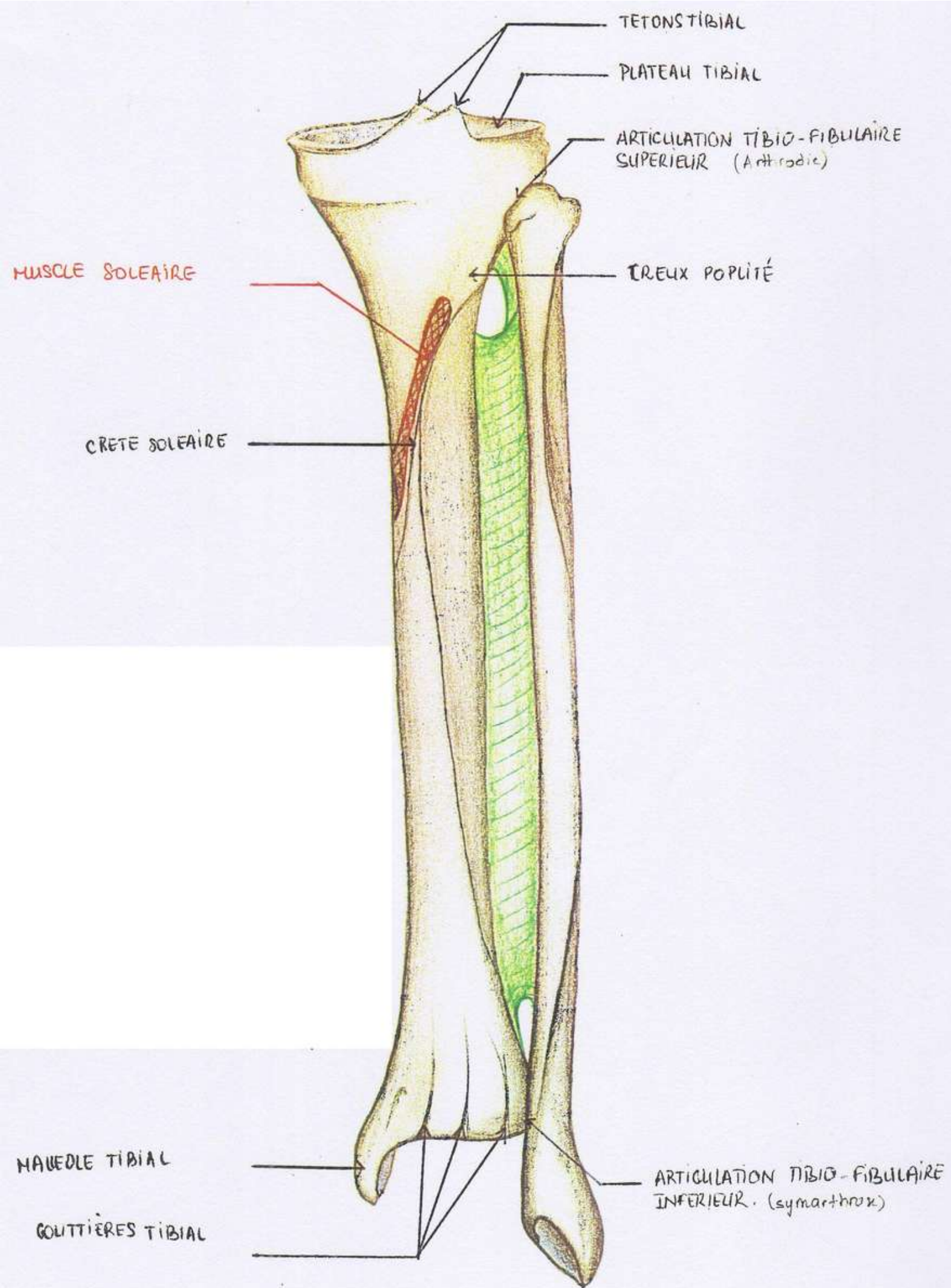

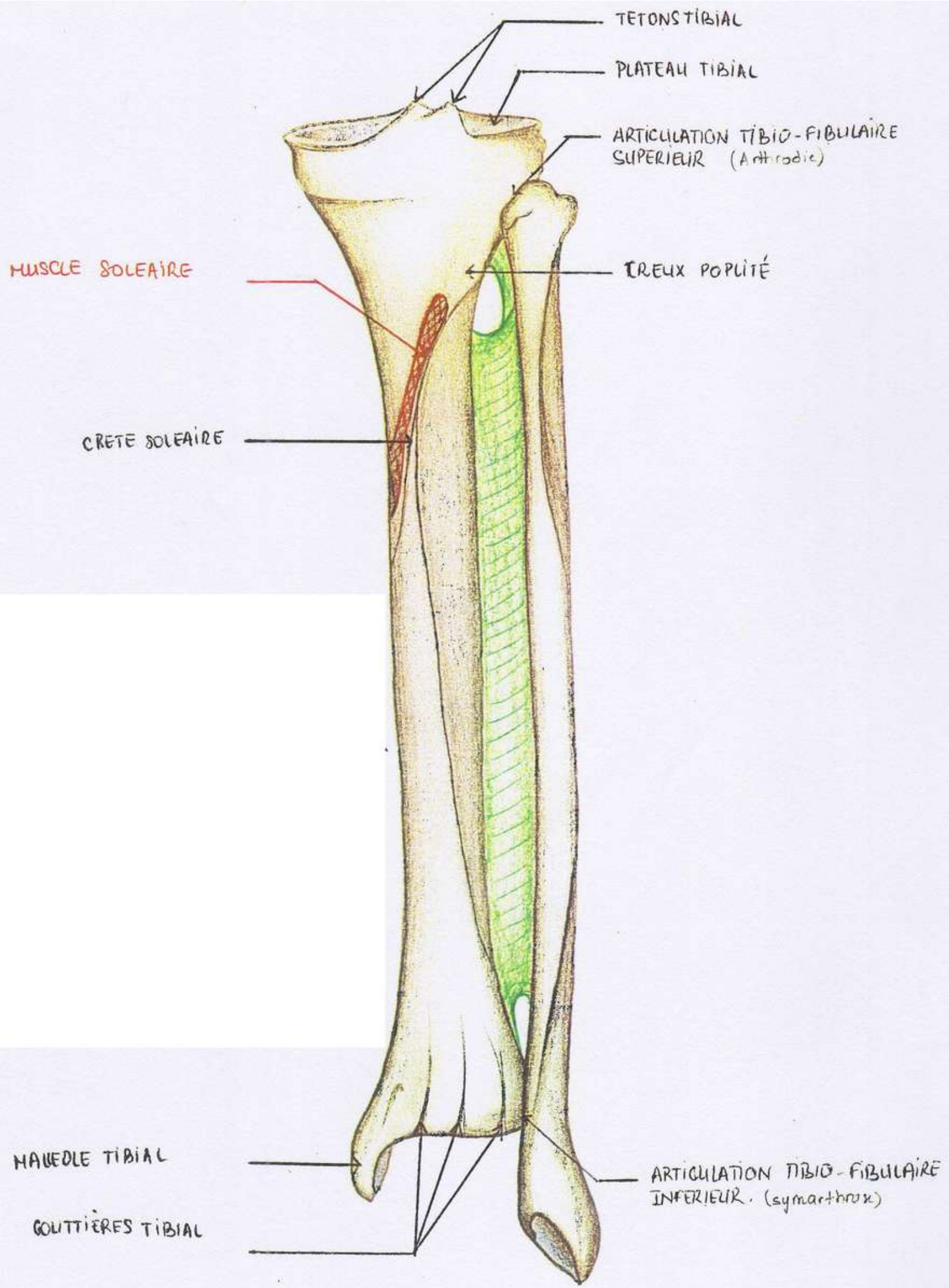

• vue supérieure

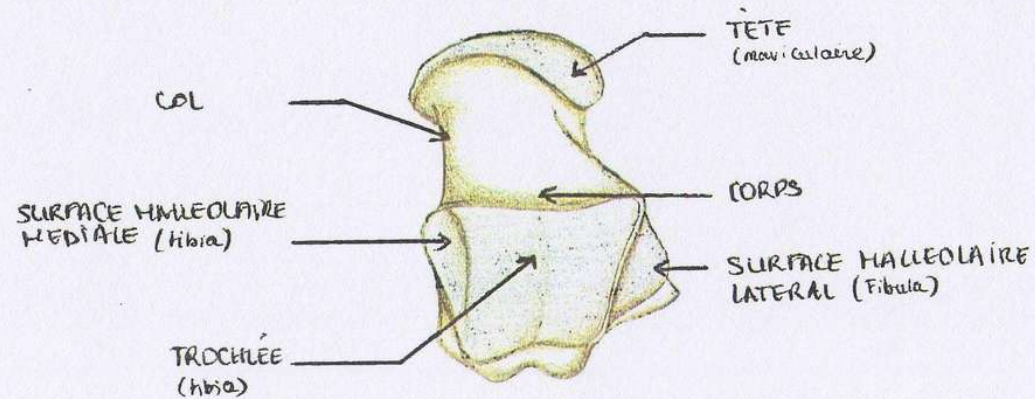

LE TALUS.

• vue inférieure



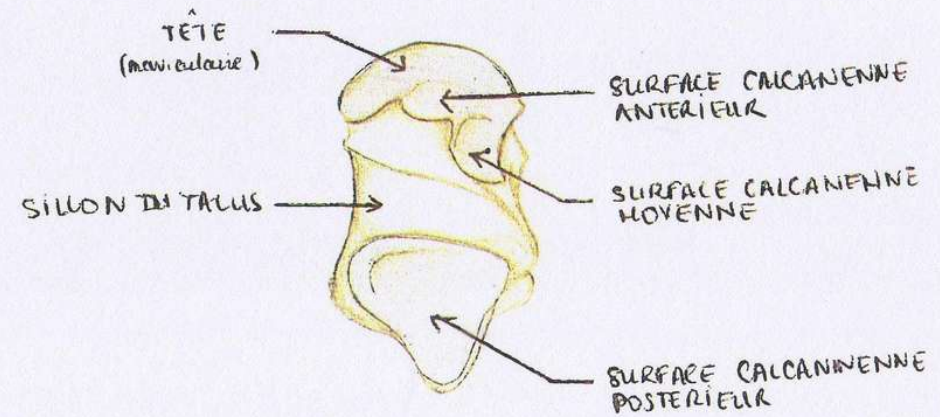

• vue médiale



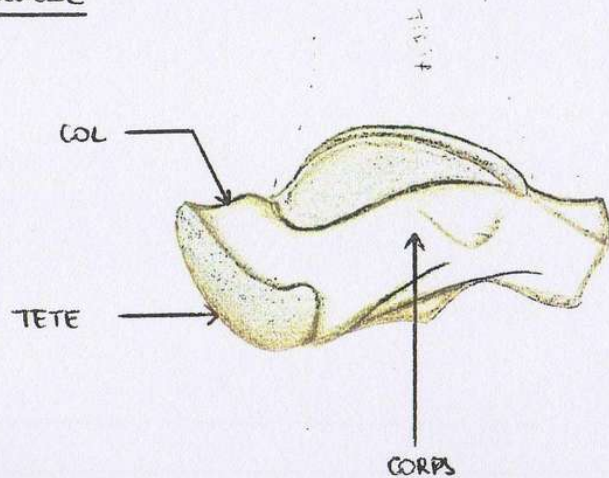

• vue latérale



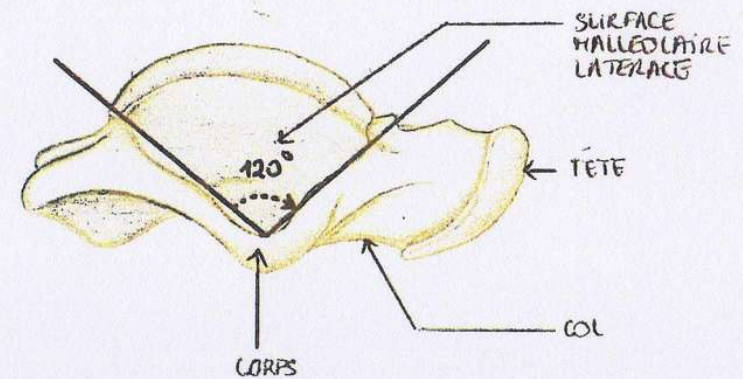

LIGAMENT TIBIO-TALIEN
ANTÉRIEUR

LIGAMENT TIBIO-TALIEN
POSTÉRIEUR

LIGAMENT DELTOÏDIEN
(mavo-gleno-talien)

LIGAMENT
GLENÔIDIEN

CAPSULE



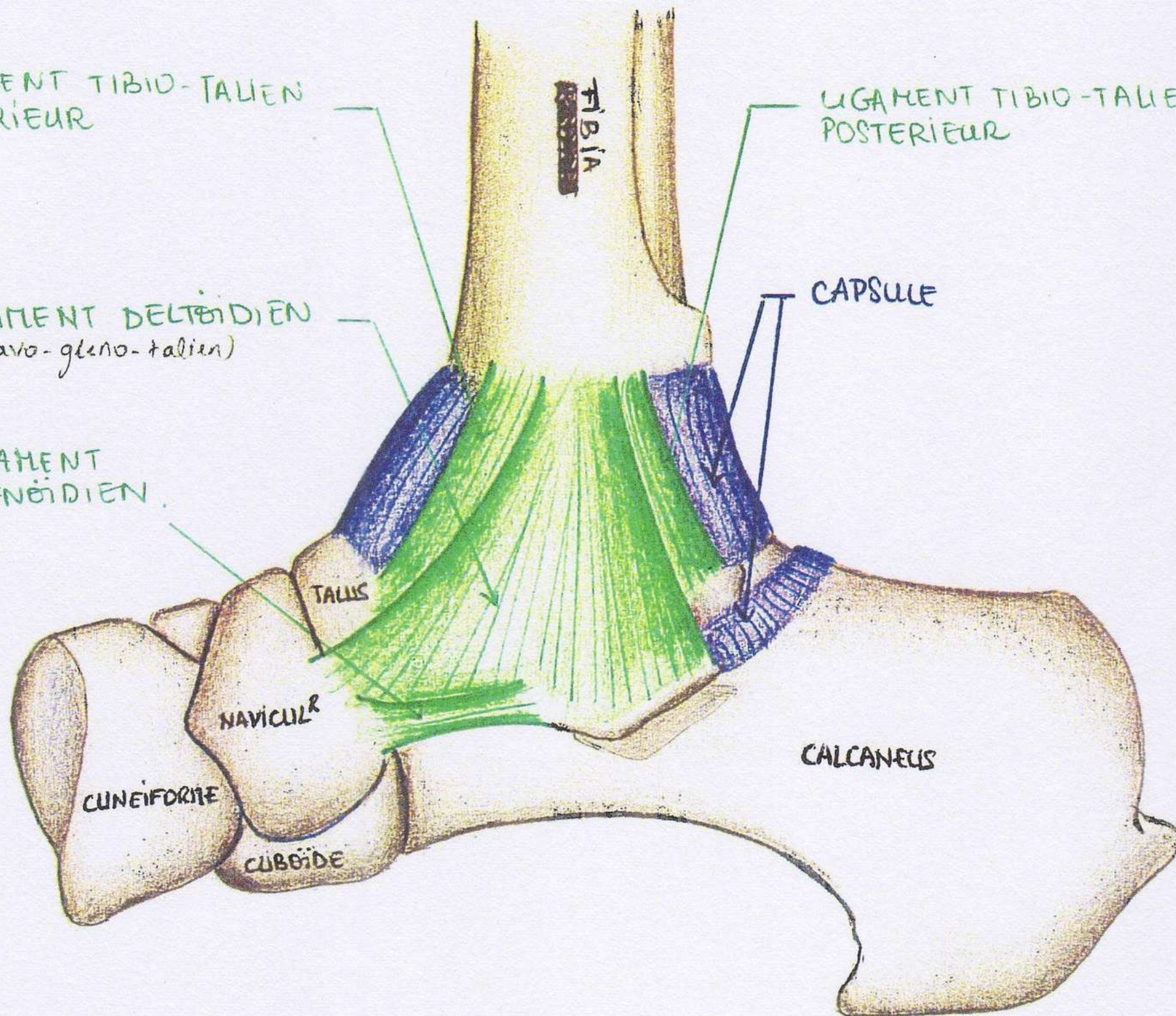

TALUS

NAVICULR

CUNEIFORME

CUBOÏDE

CALCANEUS

• vue antérieur

LIGAMENT ILIO-FEMORAL
(DE BERCEAU)

MUSCLE PETIT FESSIER,

LIGAMENT PUBO-FEMORAL
CAPSULE

LIGNE INTERTROCHANTERIEUNE
ANTERIEUR,
MUSCLE PSOAS-ILIAQUE

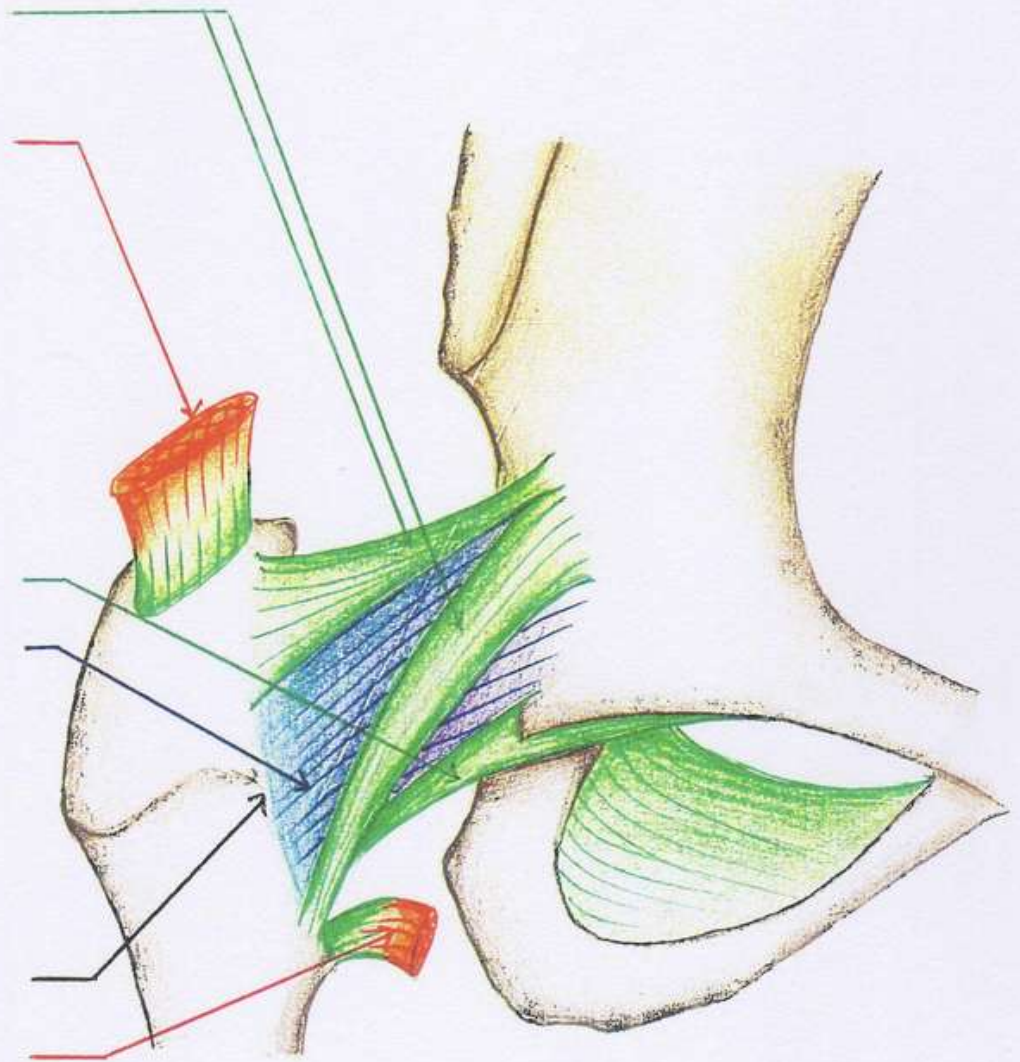

• vue postérieur

LIGAMENT ISCHIO-FEMORAL SUPERIEUR.

LIGAMENT ISCHIO-FEMORAL INTERMEDIAIRE

LIGAMENT ISCHIO-FEMORAL INFÉRIEUR.



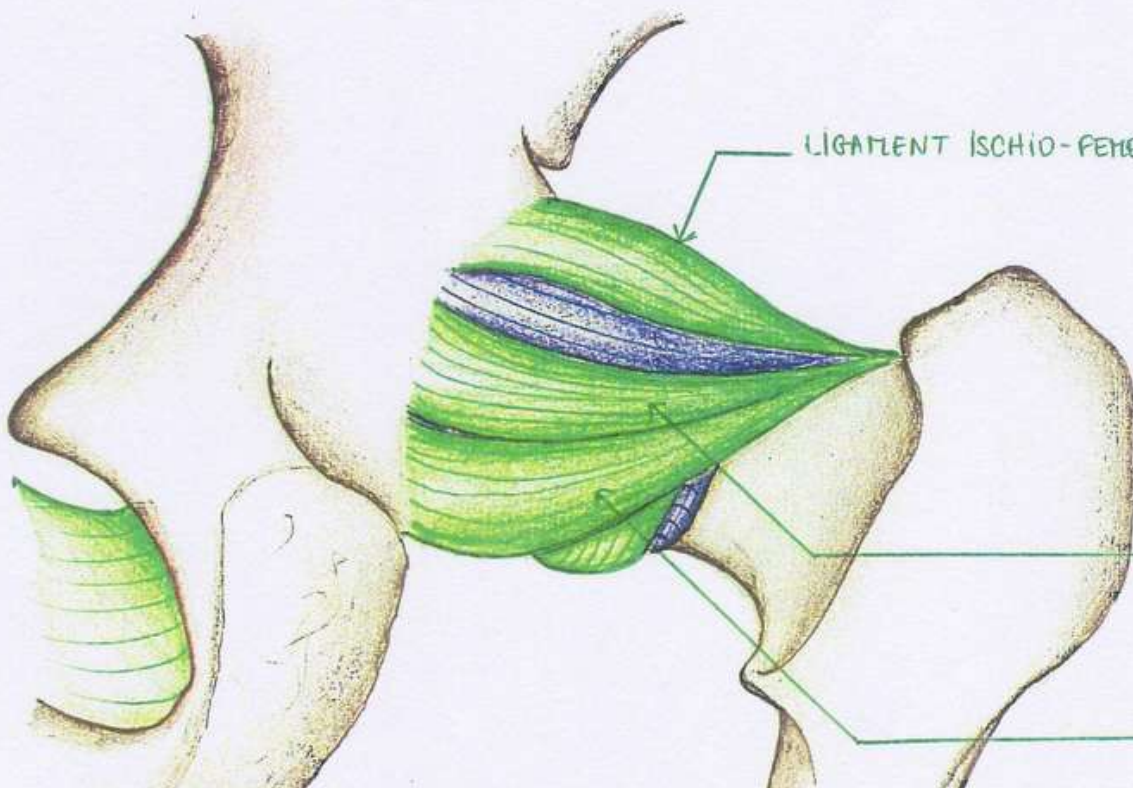

LIGAMENT TIBIO - FIBULAIRE
POSTERIEUR

LIGAMENT FIBULO - TALIEU
POSTERIEUR ,

LIGAMENT FIBULO -
CALCANEN.

LIGAMENT TIBIO - FIBULAIRE
ANTERIEUR

LIGAMENT FIBULO - TALIEU
ANTERIEUR

CAPSULE

LIGAMENT INTEROSSEUX
EN HAIE .

